

Department of Orthodontics
Mamata Dental College, Khammam

S. No	Date	Patient Name/Age	OP No	Diagnosis	Special case details	PG Name
1.	10 Jan 26	Aravind 14/M	2079548	Angle's Class I malocclusion	Advansync	Dr. Fathima
2.	23 Jan 26	Premkumar 23/M	2152557	Angle's Class I malocclusion	Self- ligation	Dr. Asfia
3.	10 Feb 26	Vishnu Priya 15/F	2160027	Angle's Class I malocclusion	Damon Self-ligation	Dr. Asfia
4.	11 Feb 26	Akshitha. J 16/F	2161409	Angle's Class II div1 malocclusion	Advansync	Dr. Asfia
5.	17 Mar 26	Rishik Teja 14/M	2172867	Angle's Class II div 1 malocclusion	Advansync	Dr. Charan
6.	02 April 26	G. Balaji 30/M	2191550	Angle's Class I malocclusion	Damon self-ligation	Dr. Geethika
7.	08 April 26	Nikhila 18/F	2177289	Angle's Class II div 1 malocclusion	Self-ligation	Dr. Asfia
8.	15 April 26	Veda Sri 14/F	2188219	Angle's Class I malocclusion	Aligners	Dr. Geethika
9.	17 April 26	Swapnika 16/F	2048336	Angle's Class I malocclusion	Disimpaction of 13	Dr. Shruthi
10.	20 April 26	Nithish 20/M	1875489	Angle's Class II div 1 malocclusion	Mini-implants for distalization	Dr. Preethi
11.	27 April 26	L. Sanjana 19/F	2193368	Angle's Class I malocclusion	Rapid maxillary expansion	Dr. Vinathi
12.	29 April 26	Likith Aditya 13/M	2105057	Angle's Class II div 1 malocclusion	Fixed Twin block	Dr. Geethika

PT NAME: ARAVIND

AGE/SEX: 14/M

OP NUMBER: 2079548

CASE SERIES: AX- 16

PRE TREATMENT INTRA ORAL PHOTOGRAPHS



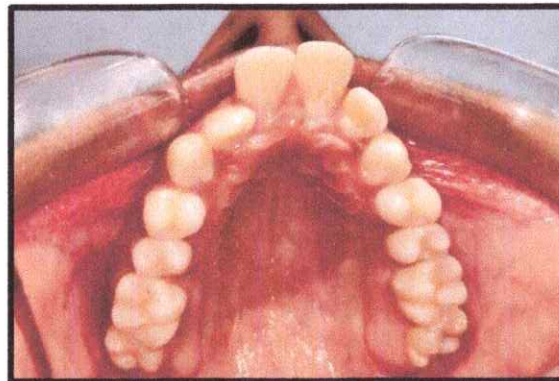

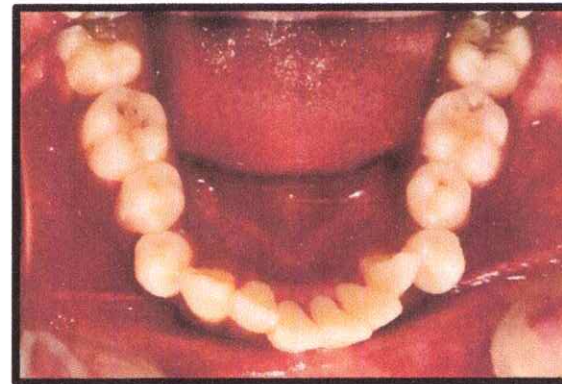

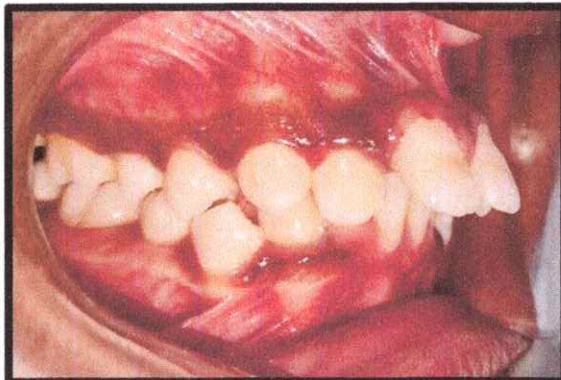

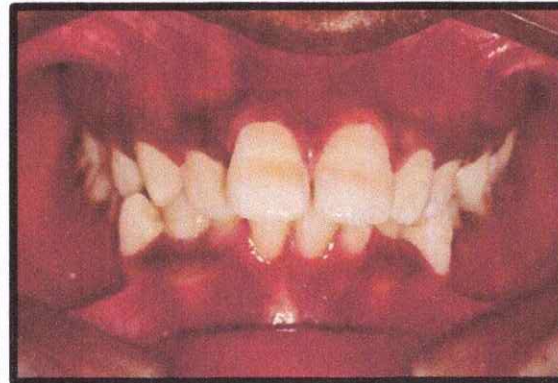

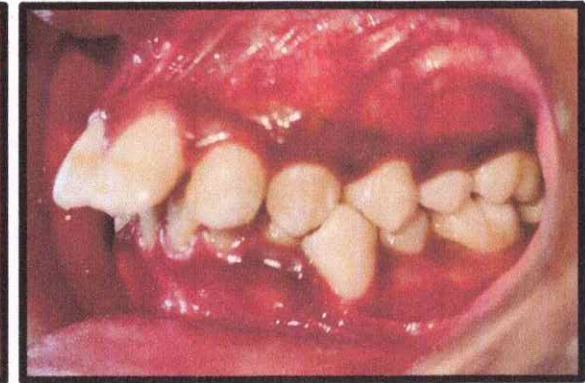

PT NAME: ARAVIND

AGE/SEX: 14/M

OP NUMBER: 2079548

CASE SERIES: AX- 16

UPPER AND LOWER 0.016x0.022 NiTi



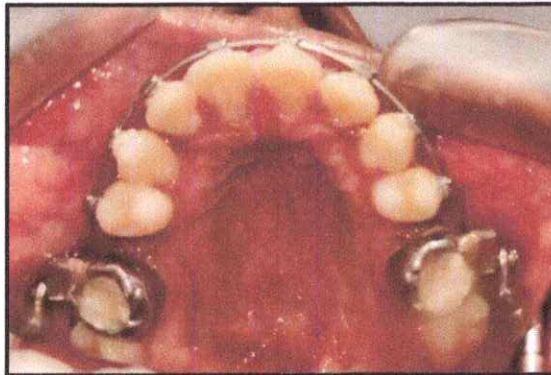

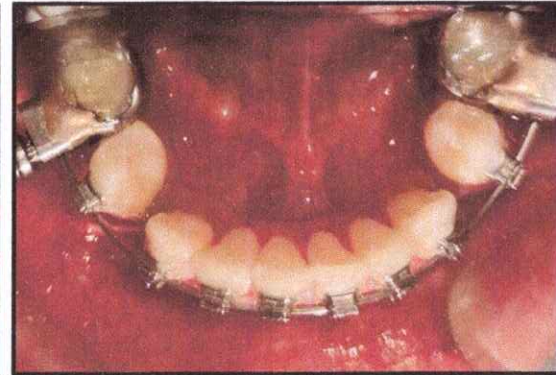

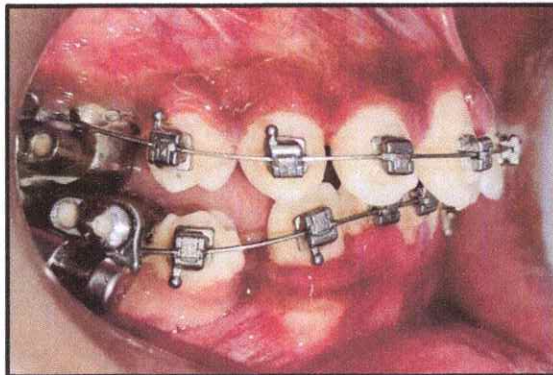

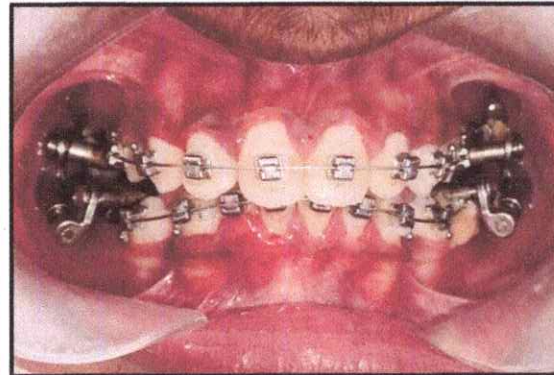

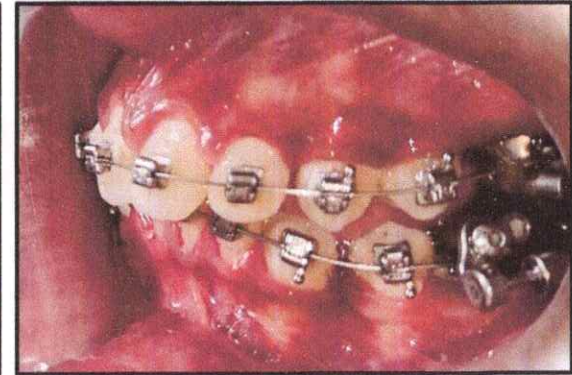

PT NAME: PREM KUMAR

AGE/SEX: 23/M

OP NUMBER: 2152357

CASE SERIES: AZ-18

PRE TREATMENT INTRAORAL PHOTOGRAPHS



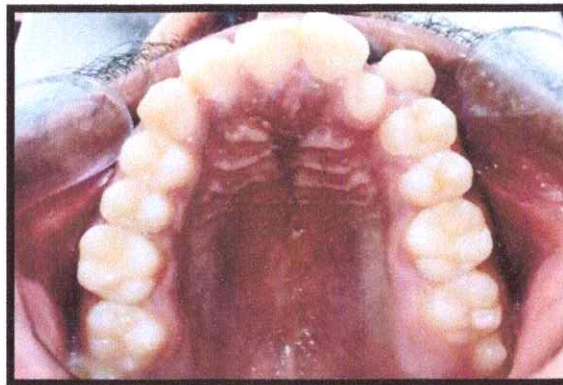

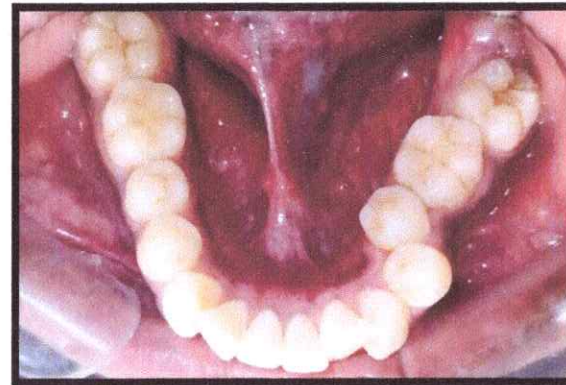

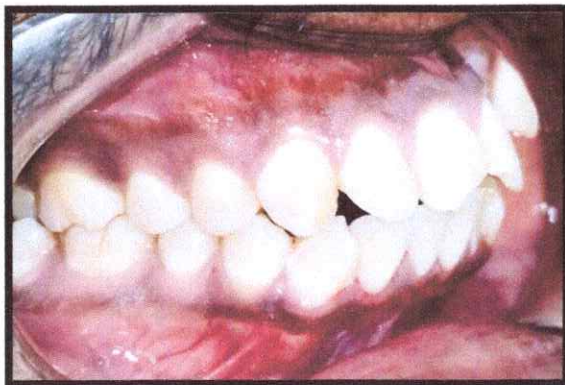

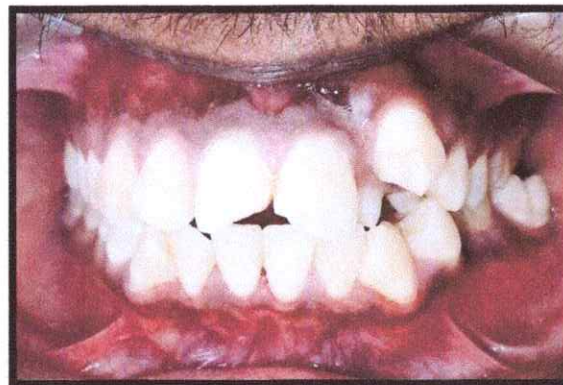

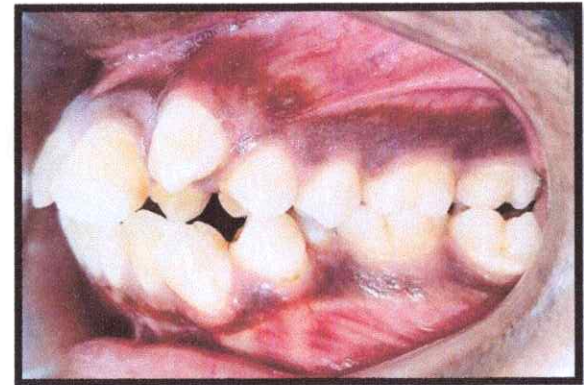

PT NAME: PREM KUMAR

AGE/SEX: 23/M

OP NUMBER: 2152357

CASE SERIES: AZ-18

BONDING WITH METAL SELF LIGATION BRACKETS



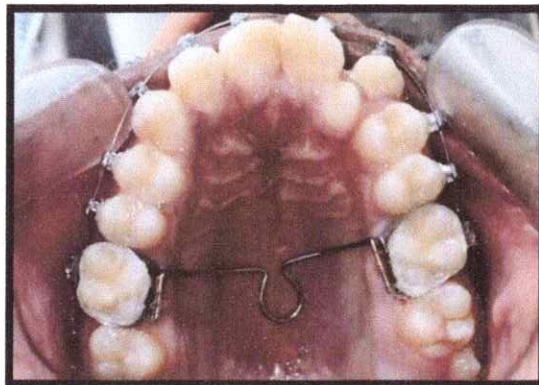

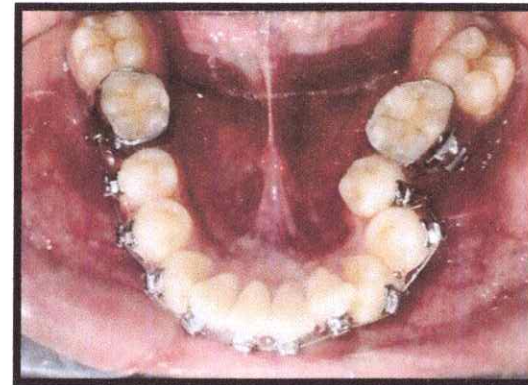

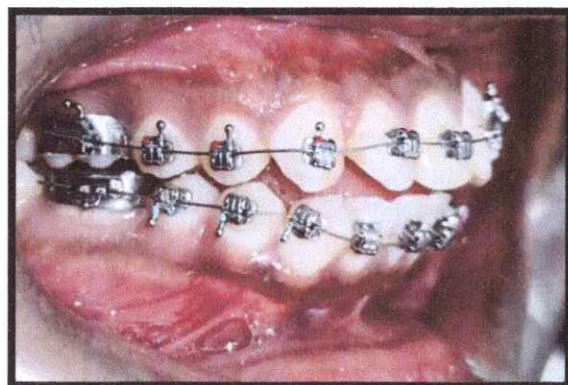

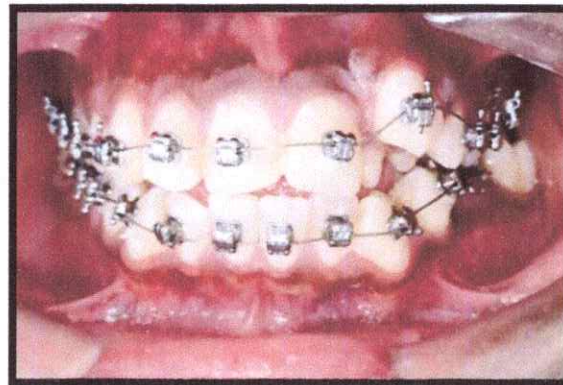

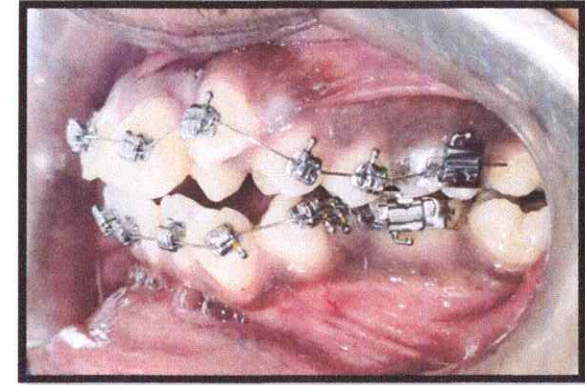

PT NAME: VISHNU PRIYA

AGE/SEX: 15/F

OP NUMBER: 2160027

CASE SERIES: AZ-17

PRE TREATMENT INTRA ORAL PHOTOGRAPHS



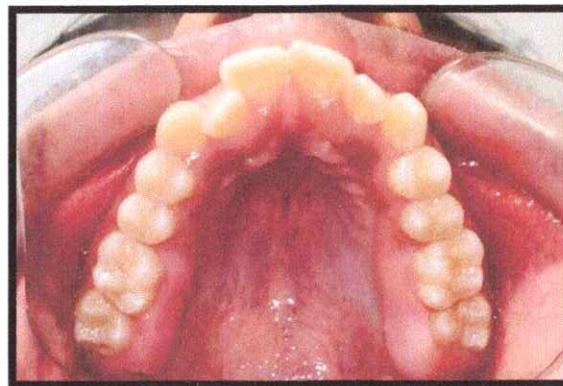

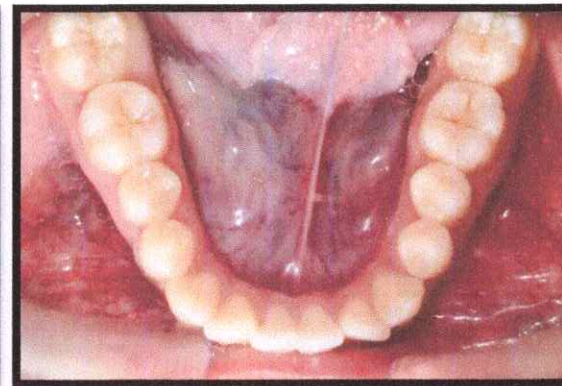

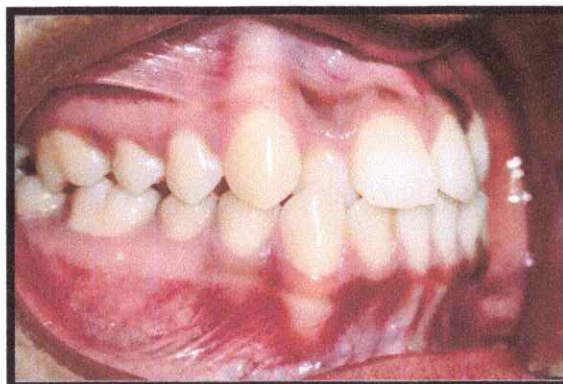

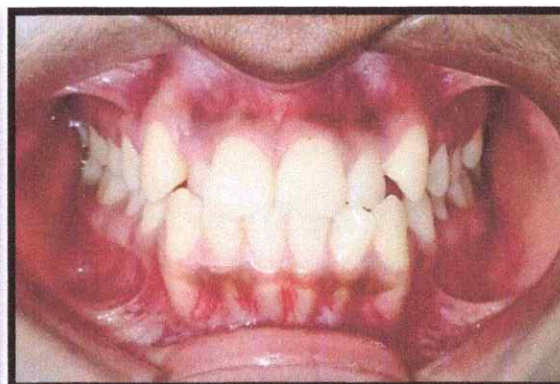

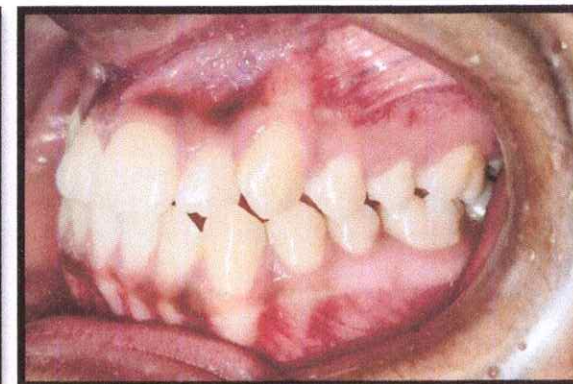

PT NAME: VISHNU PRIYA

AGE/SEX: 15/F

OP NUMBER: 2160027

CASE SERIES: AZ-17

BONDING WITH METAL SELF LIGATION BRACKETS



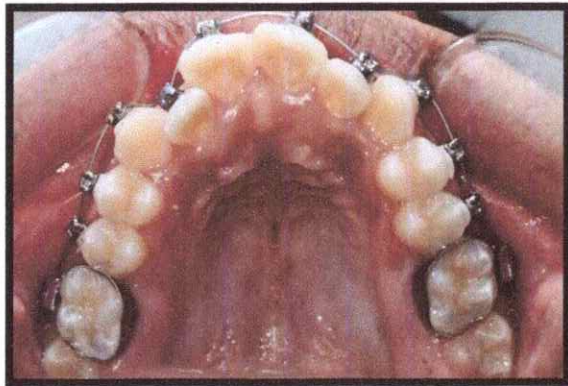

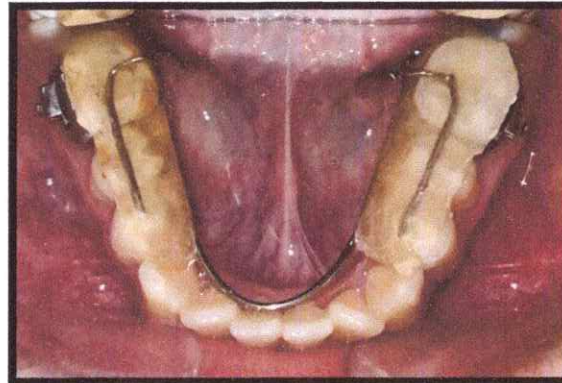

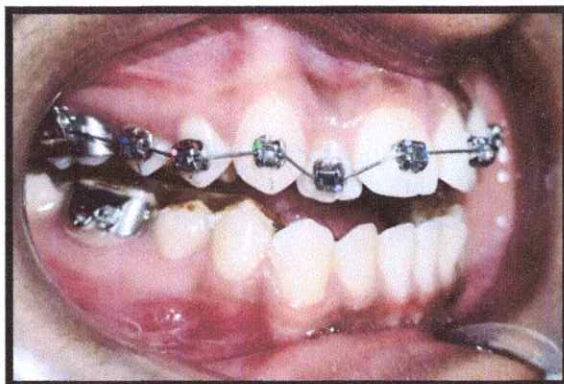

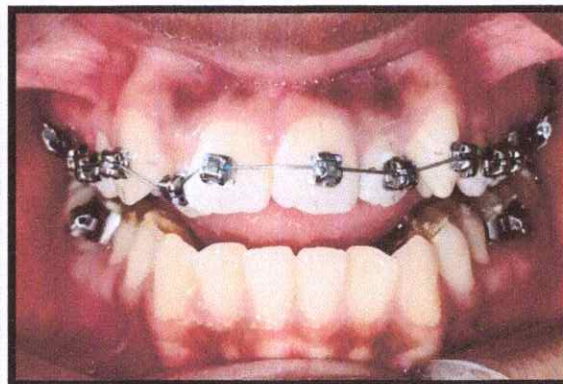

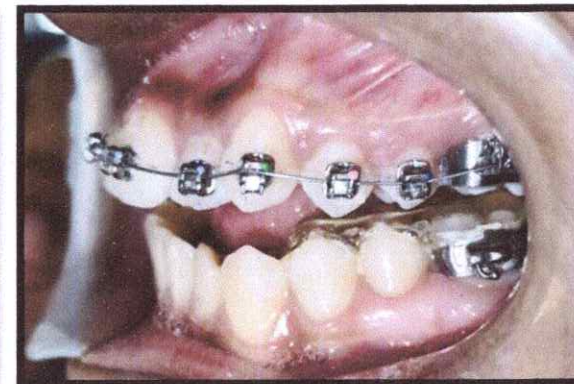

PT NAME: AKSHITHA

AGE/SEX: 16/F

OP NUMBER: 2161409

CASE SERIES: AZ-19

PRE TREATMENT INTRA ORAL PHOTOGRAPHS



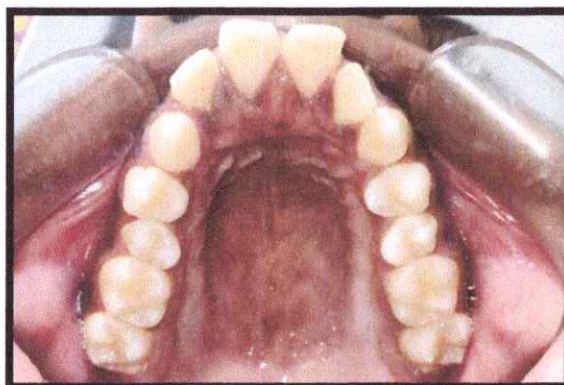

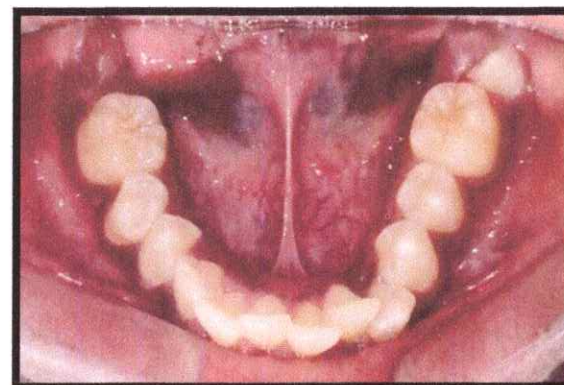

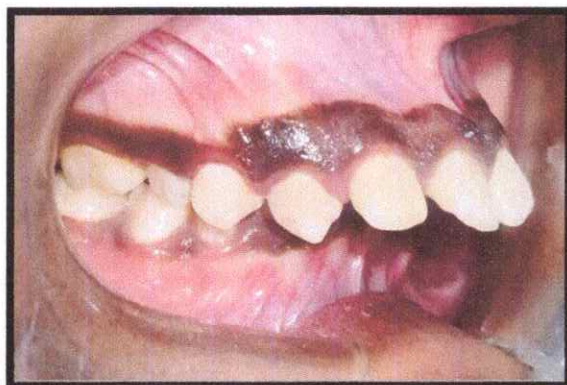

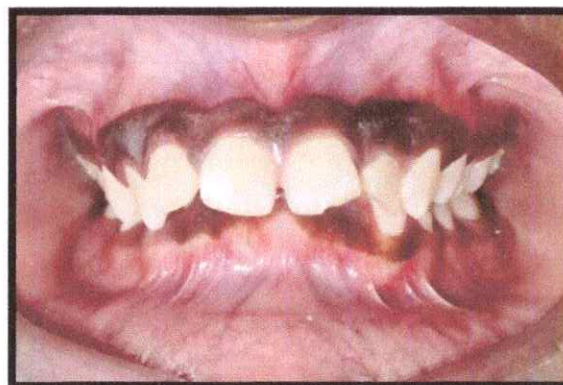

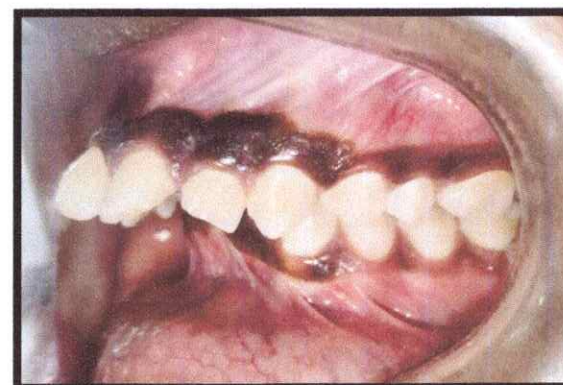

PT NAME: AKSHITHA

AGE/SEX: 16/F

OP NUMBER: 2161409

CASE SERIES: AZ-19

CEMENTATION OF ADVANSYNC



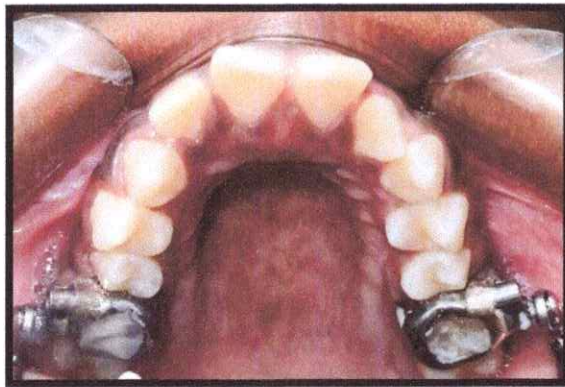

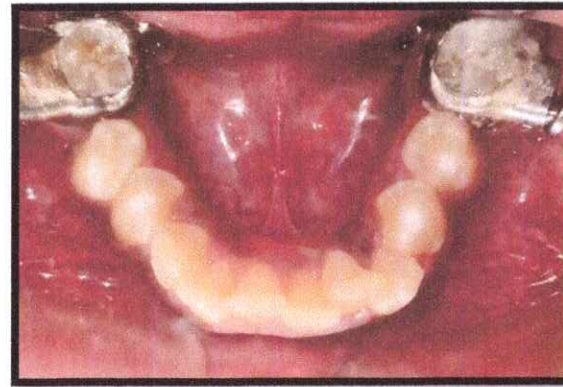

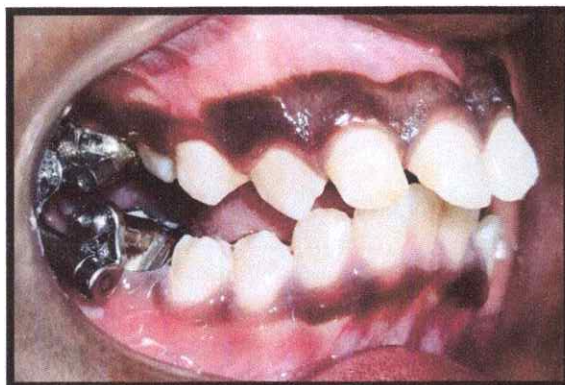

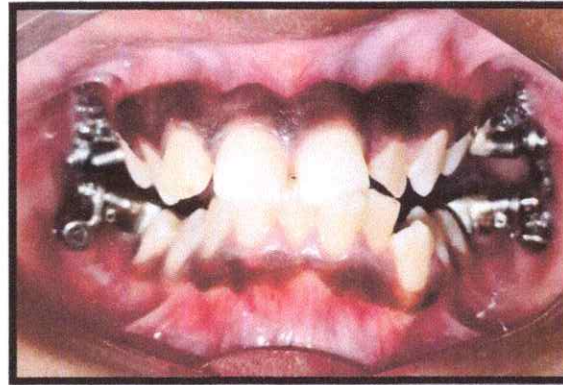

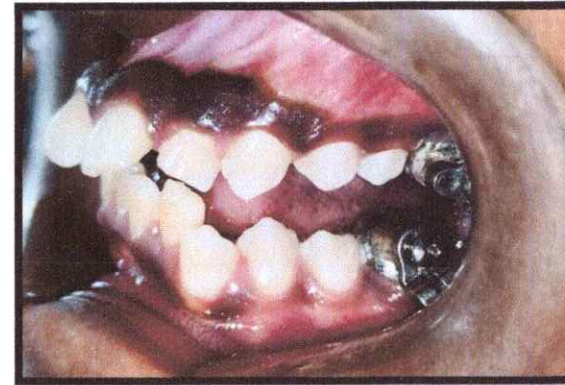

PT NAME: Rhishik Teja

AGE/SEX: 14/M

OP NUMBER:2172867

CASE SERIES: BA-26

PRE TREATMENT INTRA ORAL PHOTOGRAPHS



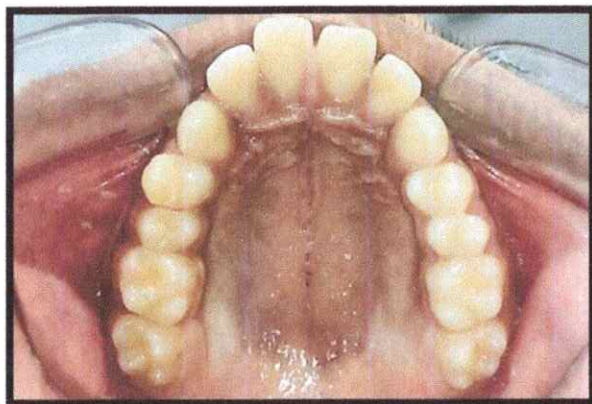

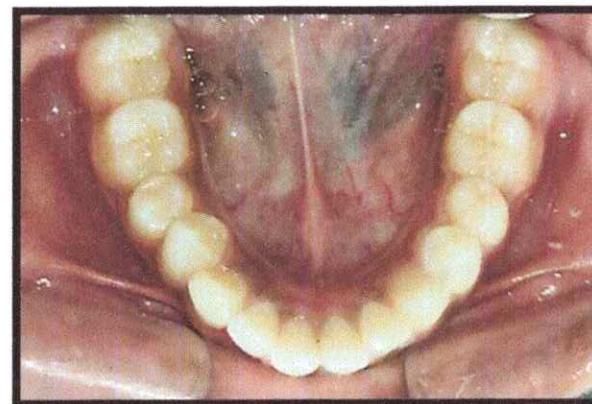

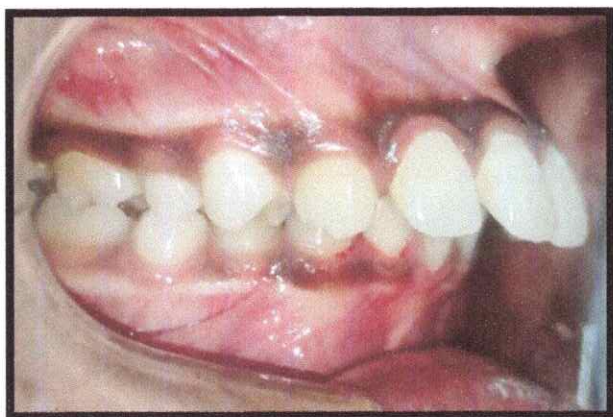

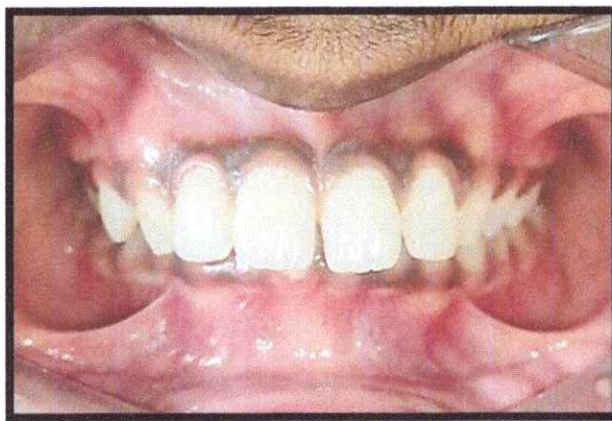

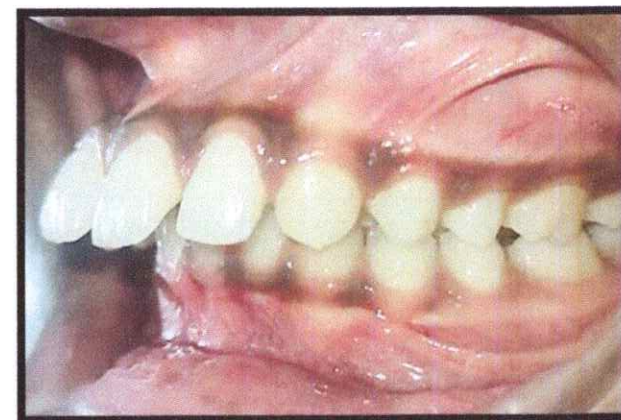

PT NAME: Rhishik Teja

AGE/SEX: 14/M

OP NUMBER:2172867

CASE SERIES: BA-26

PHASE-I ADVANSYNC INTRA ORAL PHOTOGRAPHS



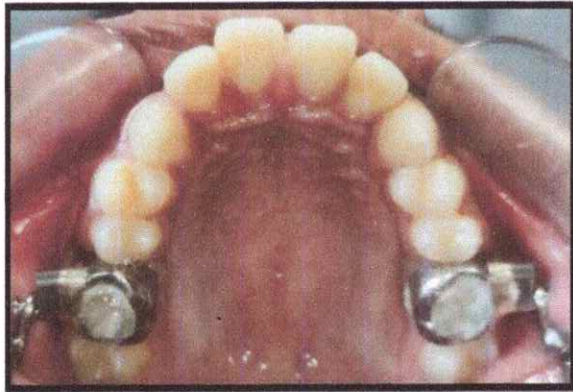

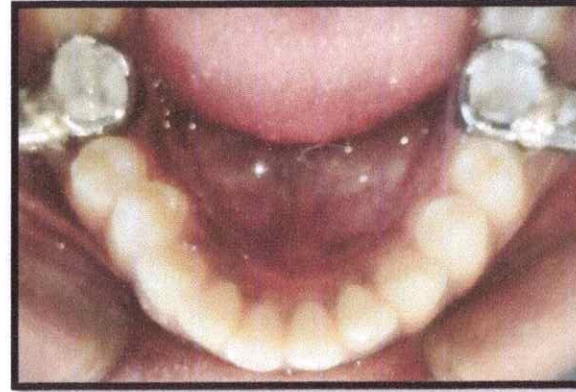

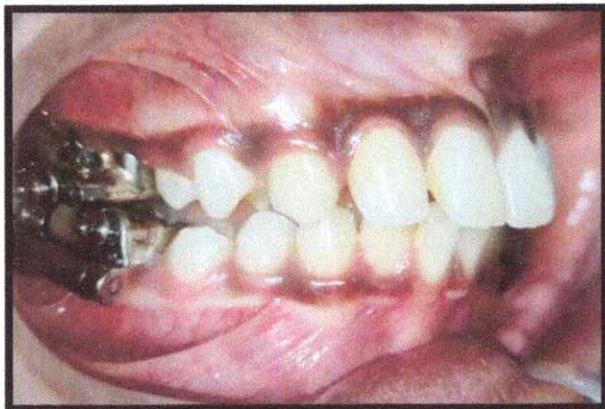

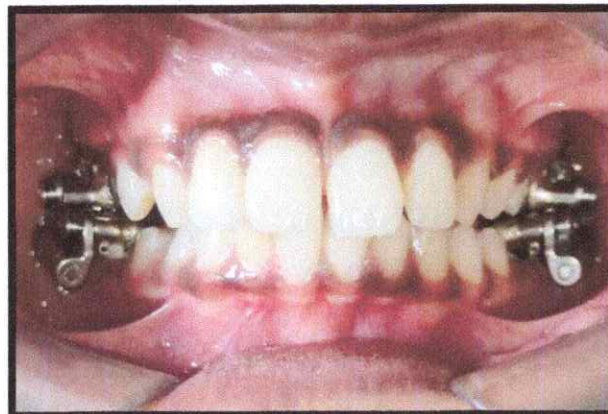

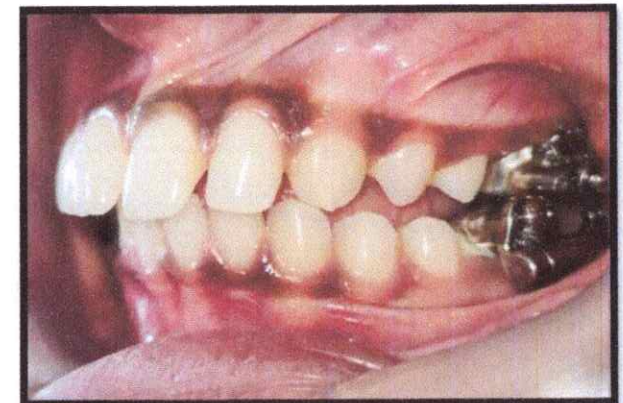

PT NAME: G. BALAJI

AGE/ SEX:30/ M

OP NUMBER: 2191550

CASE SERIES: AY-28

PRE TREATMENT INTRAORAL PHOTOGRAPHS



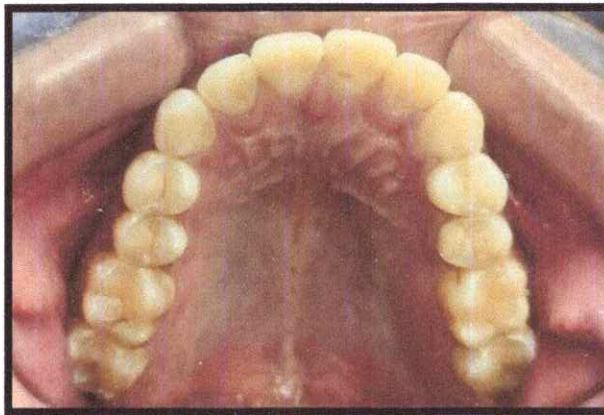

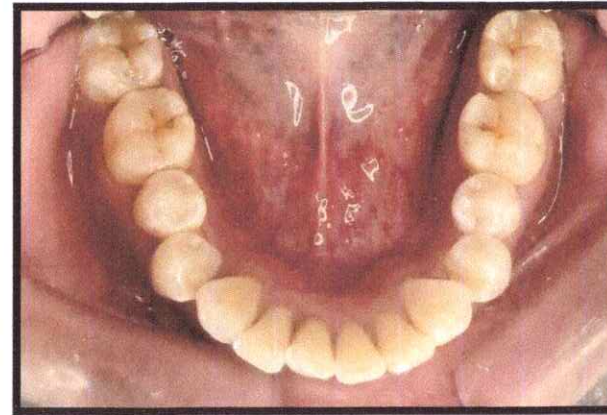

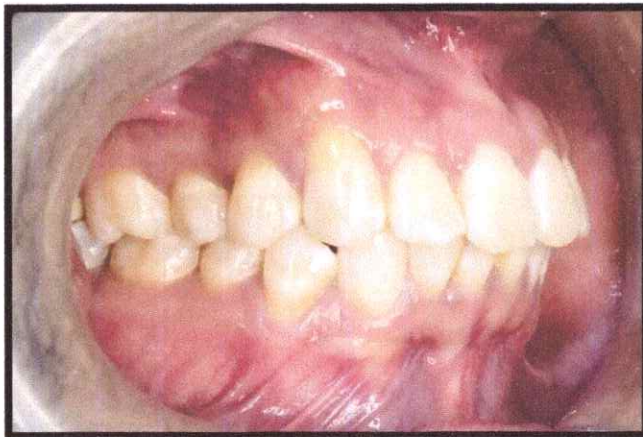

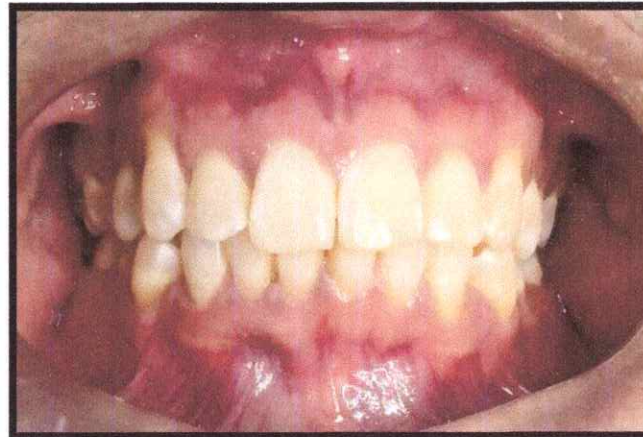

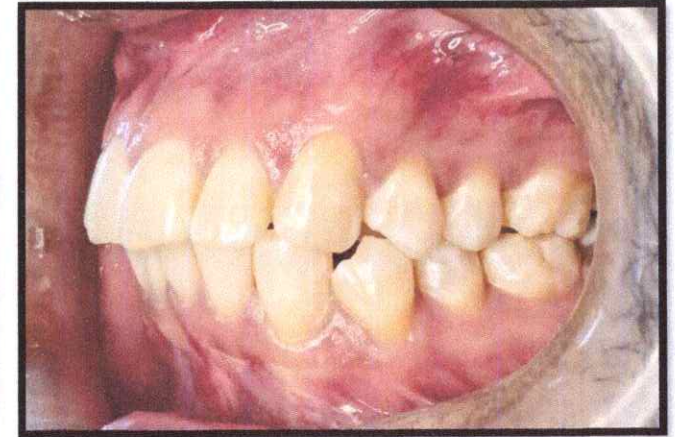

PT NAME: G. BALAJI

AGE/ SEX:30/ M

OP NUMBER: 2191550

CASE SERIES: AY-28

BONDING WITH METAL SELF-LIGATION BRACKETS



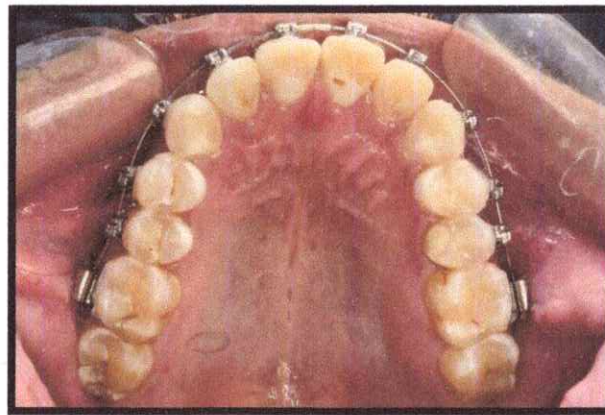

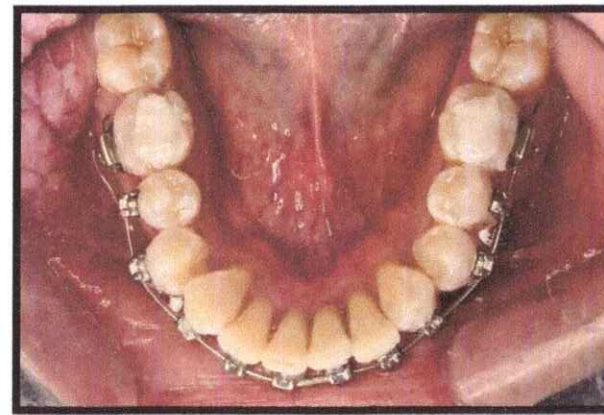

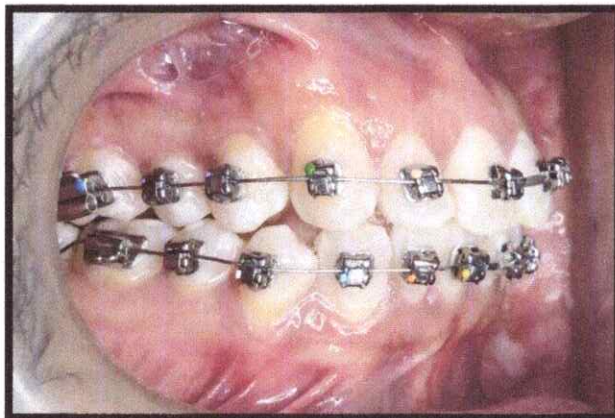

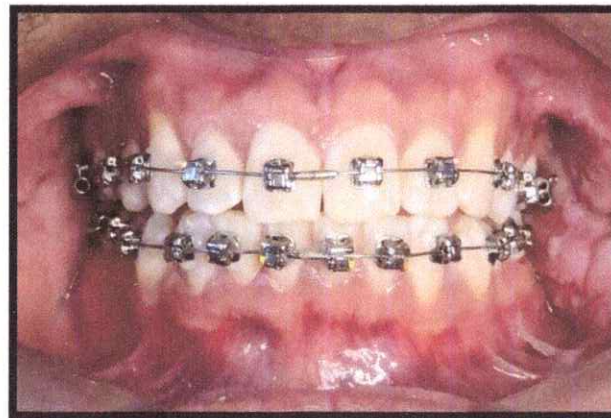

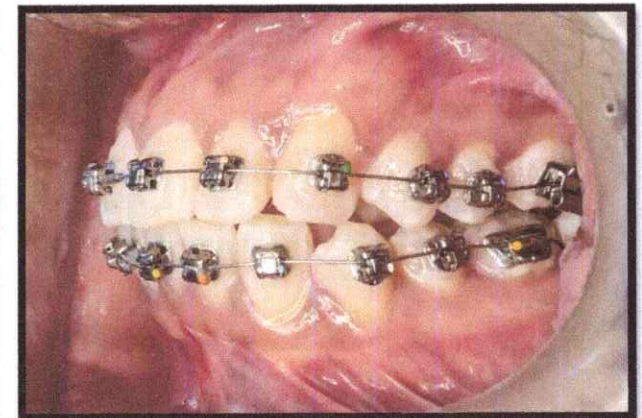

PT NAME: CH. NIKHILA

AGE/SEX: 18/F

OP NUMBER: 2177289

CASE SERIES: AZ-22

PRE TREATMENT INTRA ORAL PHOTOGRAPHS



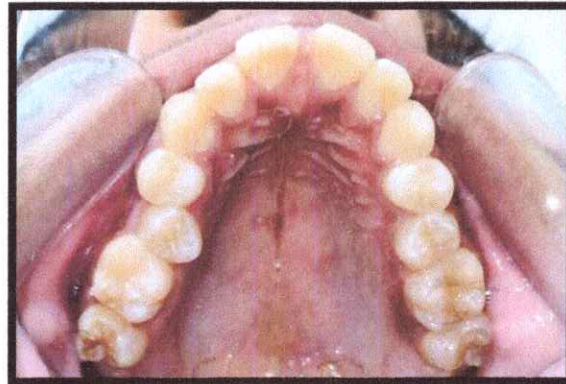

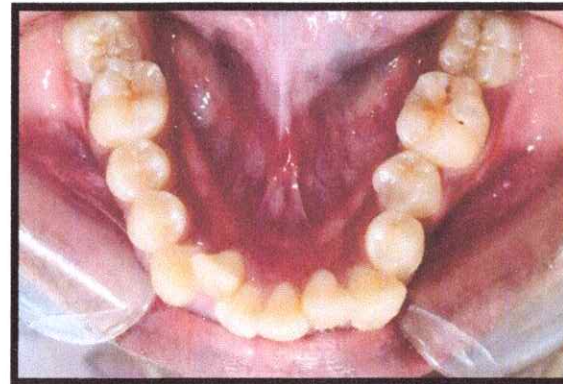

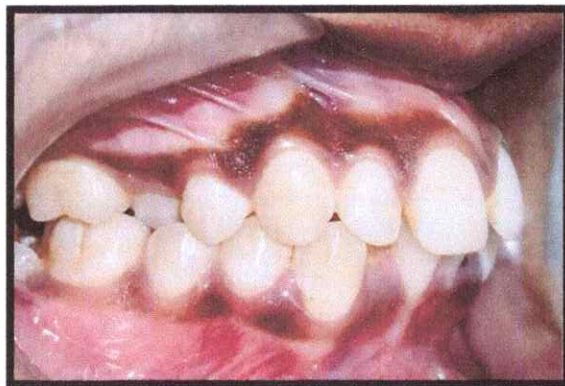

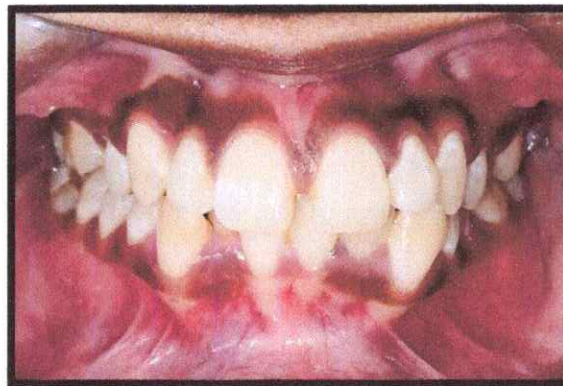

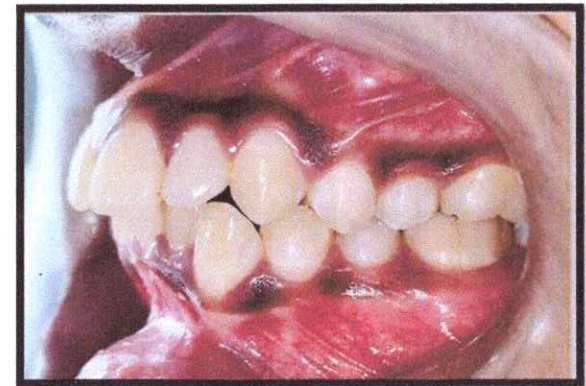

PT NAME: CH. NIKHILA

AGE/SEX: 18/F

OP NUMBER: 2177289

CASE SERIES: AZ-22

BONDING WITH METAL SELF LIGATION BRACKETS



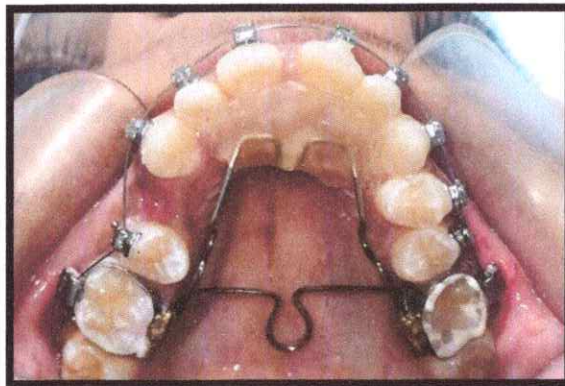

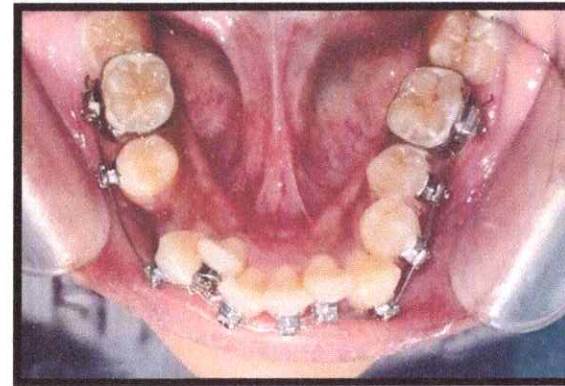

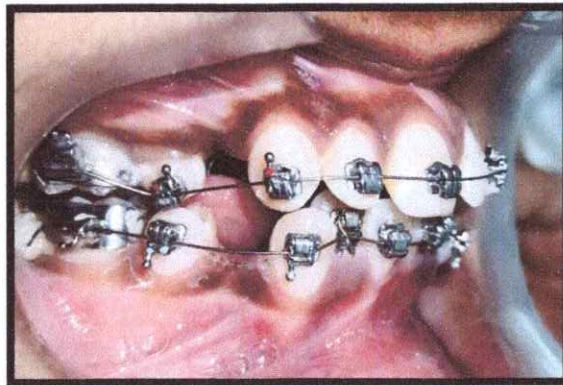

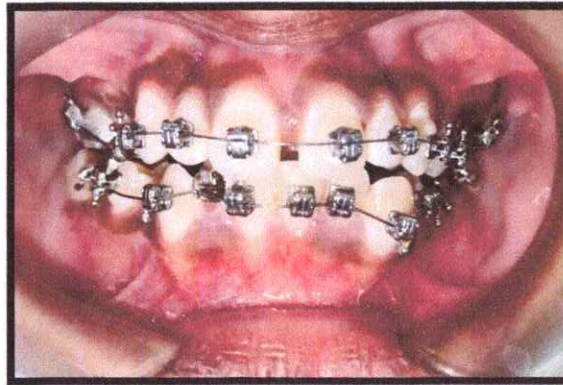

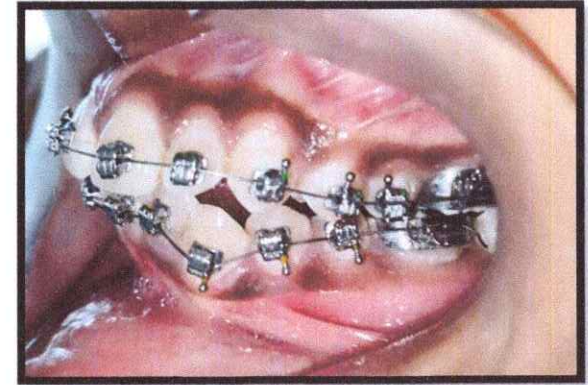

PT NAME: VEDA SRI

AGE/ SEX:14/ F

OP NUMBER:2188219

CASE SERIES: AY-28

PRE TREATMENT INTRAORAL PHOTOGRAPHS



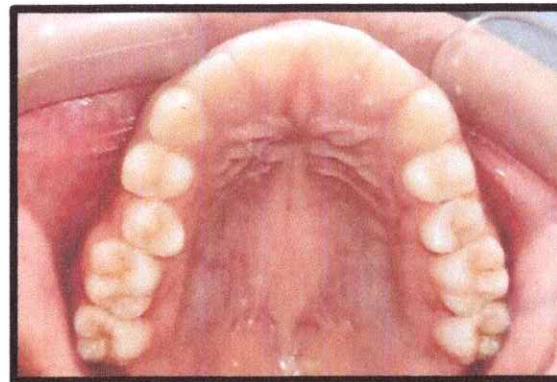

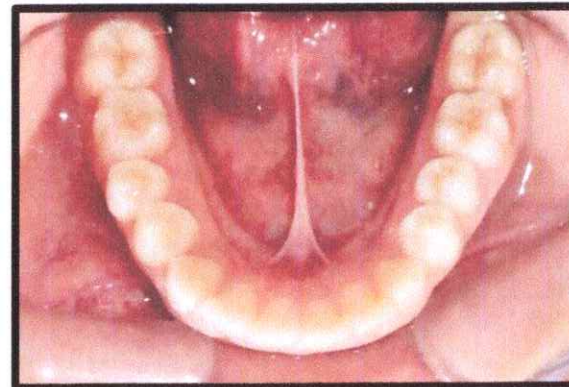

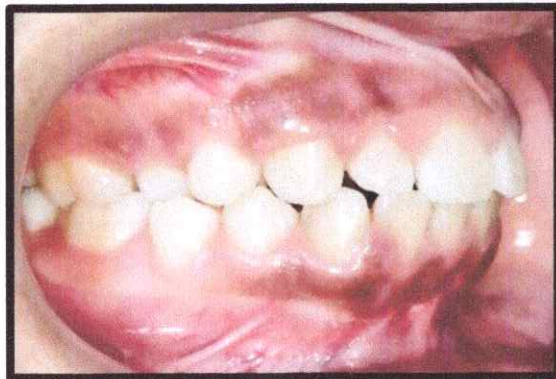

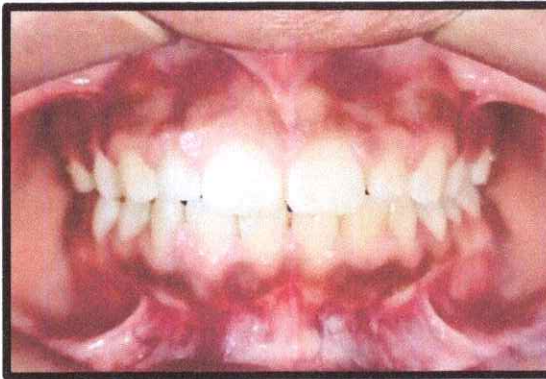

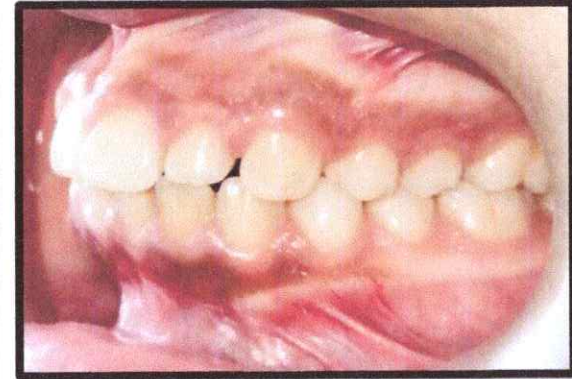

PT NAME: VEDA SRI

AGE/ SEX:14/ F

OP NUMBER:2188219

CASE SERIES: AY-28

FIRST SET OF ALIGNERS



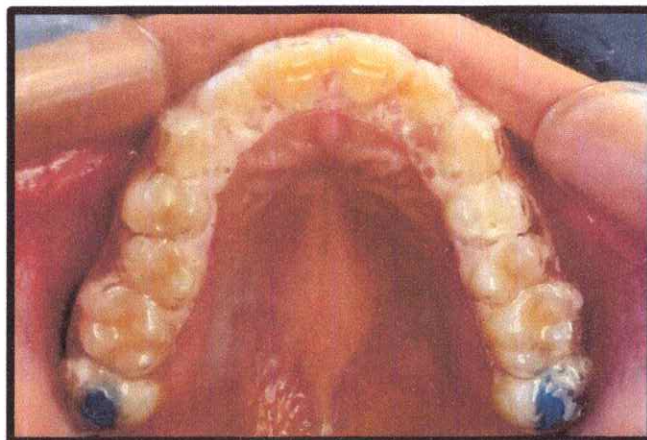

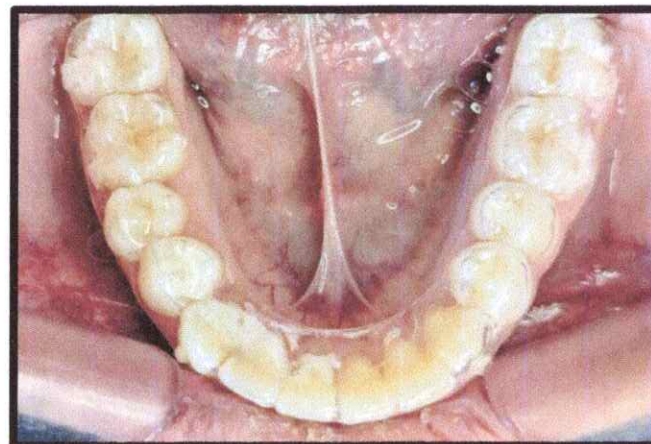

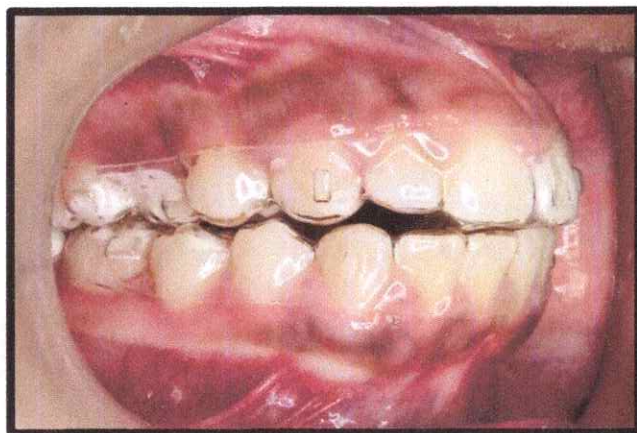

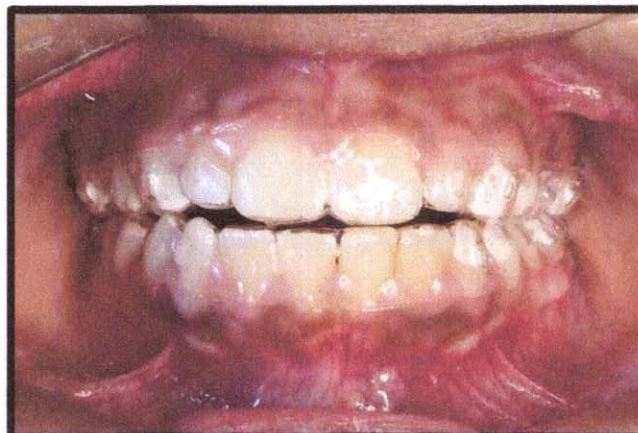

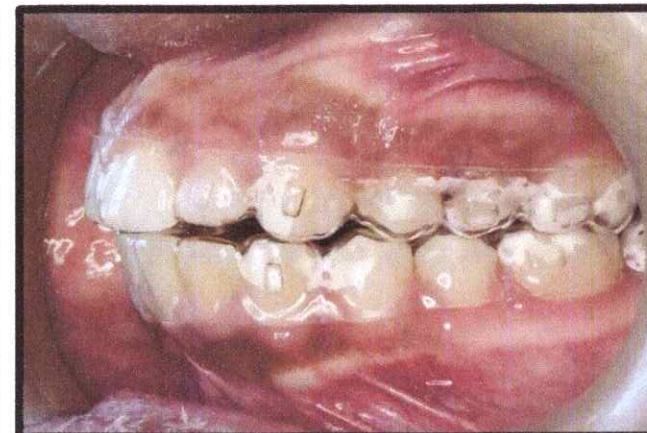

PT NAME: SAI SWAPNIKA

AGE/SEX: 17/F

OP NUMBER: 2048336

CASE SERIES: AV- 21

PRE TREATMENT INTRAORAL



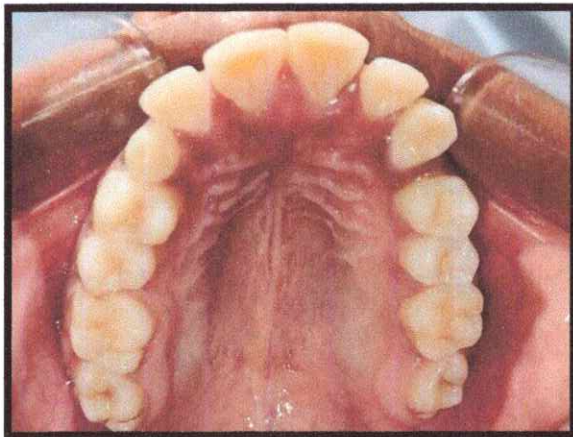

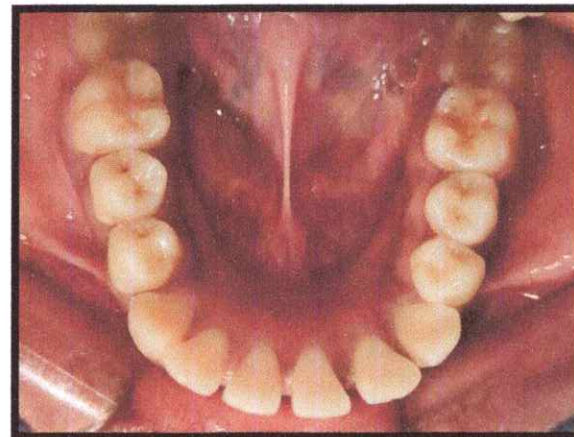

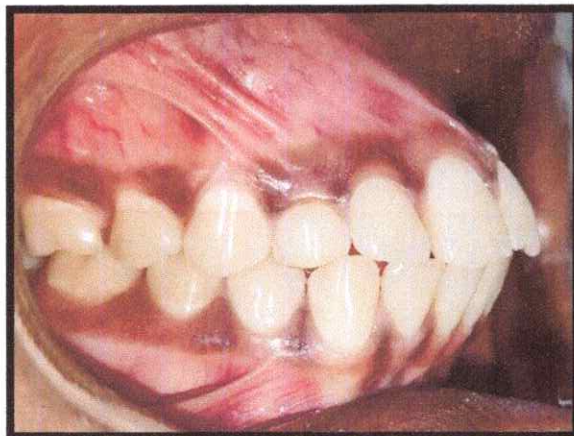

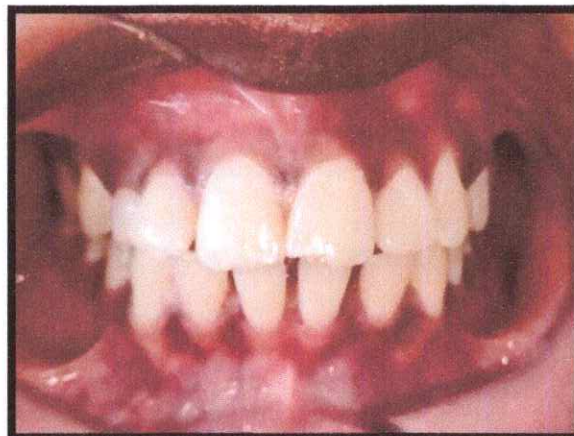

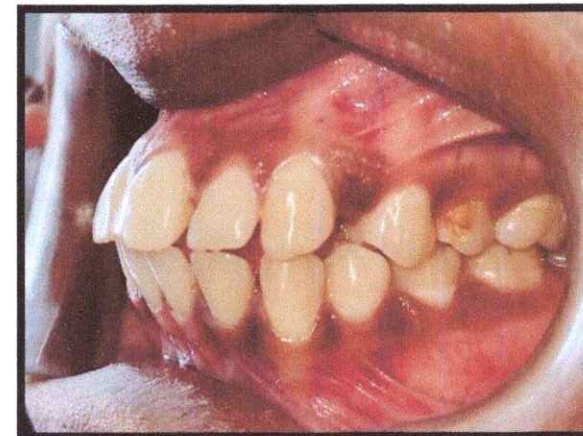

PT NAME: SAI SWAPNIKA

AGE/SEX: 17/F

OP NUMBER: 2048336

CASE SERIES: AV- 21

DISTAL TRACTION - IMPACTED 13



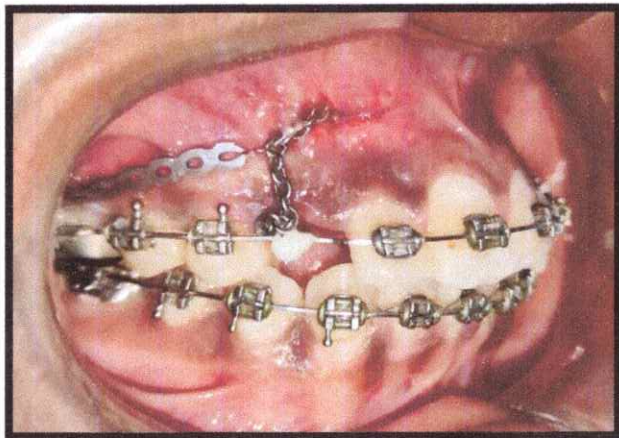

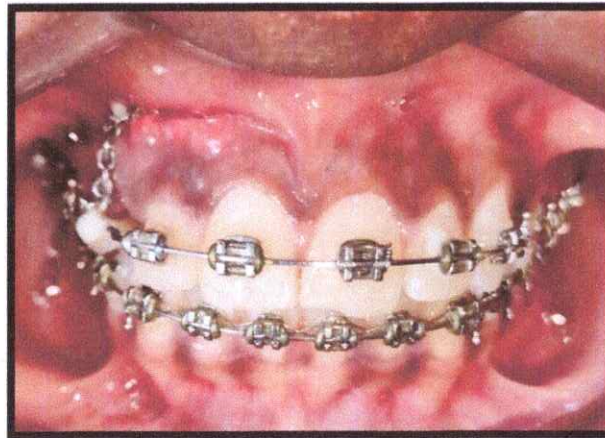

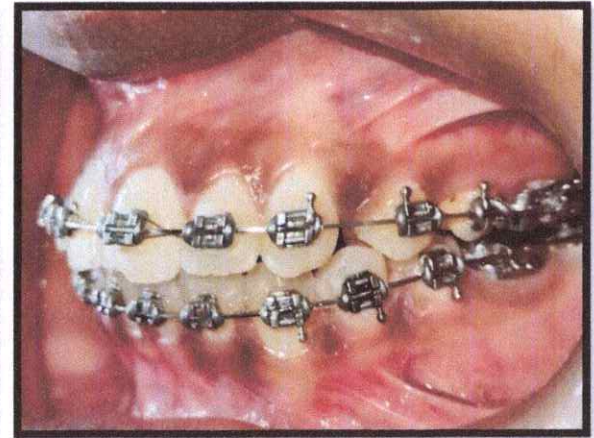

PT NAME: SAI SWAPNIKA

AGE/SEX: 17/F

OP NUMBER: 2048336

CASE SERIES: AV- 21

SURGICAL EXPOSURE OF IMPACTED 13



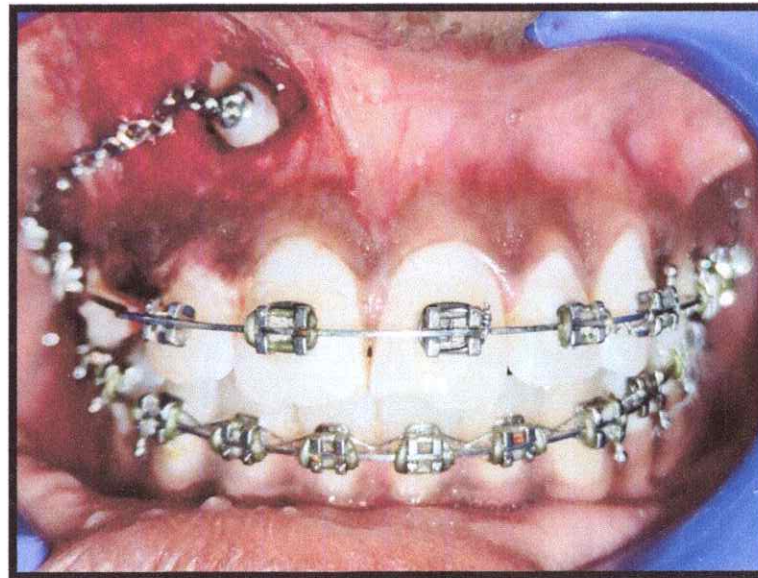

PT NAME: NITISH

AGE/ SEX:22/ M

OP NUMBER: 1875489

CASE SERIES: AR-24

PRE TREATMENT INTRAORAL PHOTOGRAPHS



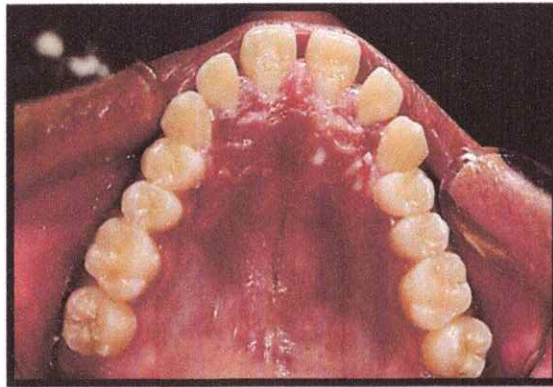

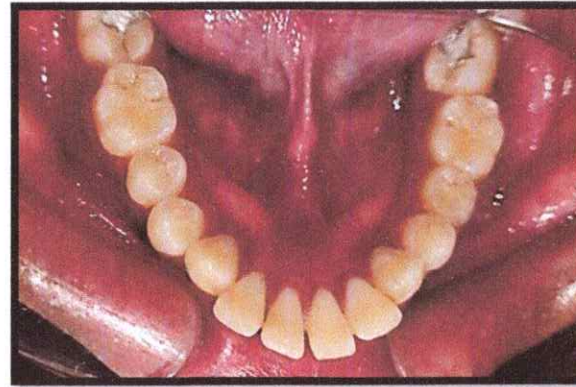

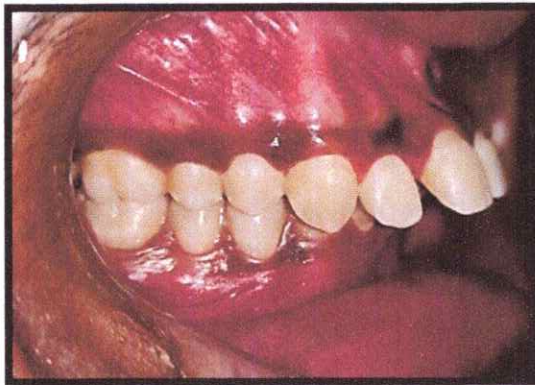

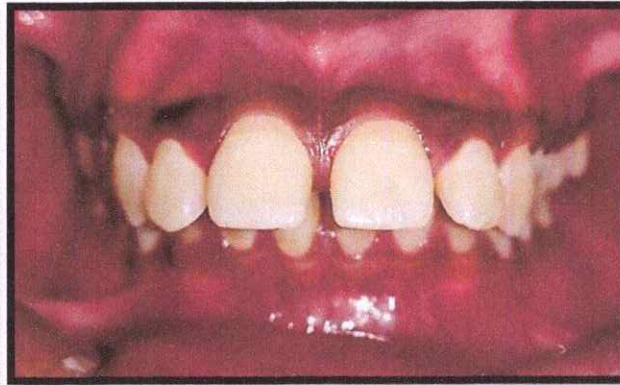

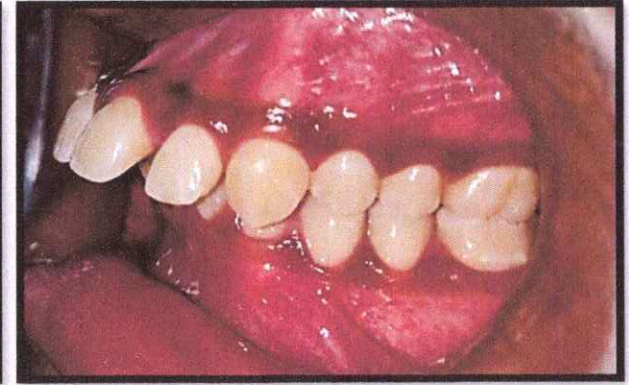

PT NAME: NITISH

AGE/ SEX:22/ M

OP NUMBER: 1875489

CASE SERIES: AR-24

UPPER & LOWER 0.019x0.025 SS WITH TADs IN UPPER ARCH FOR
MAXILLARY ARCH DISTALIZATION



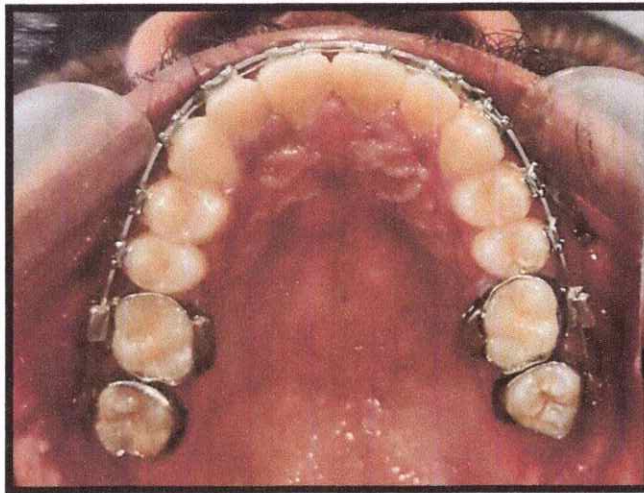

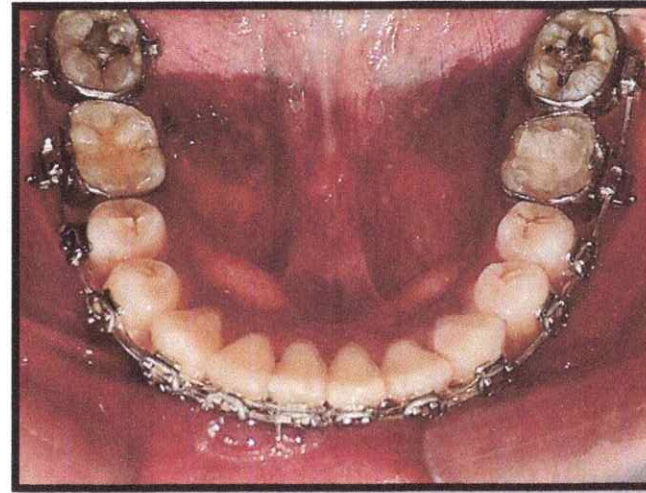

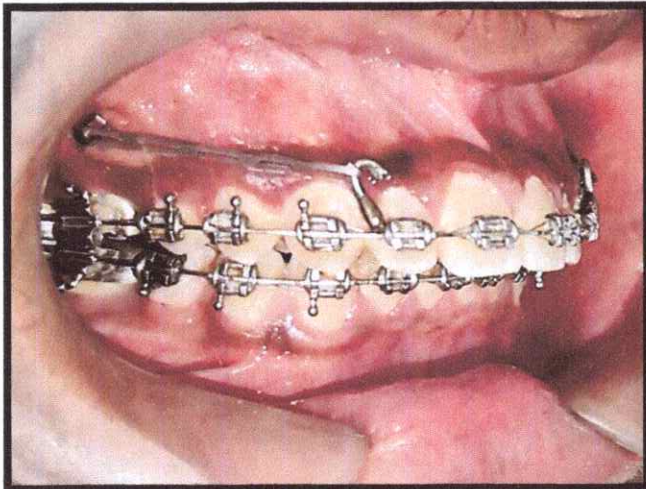

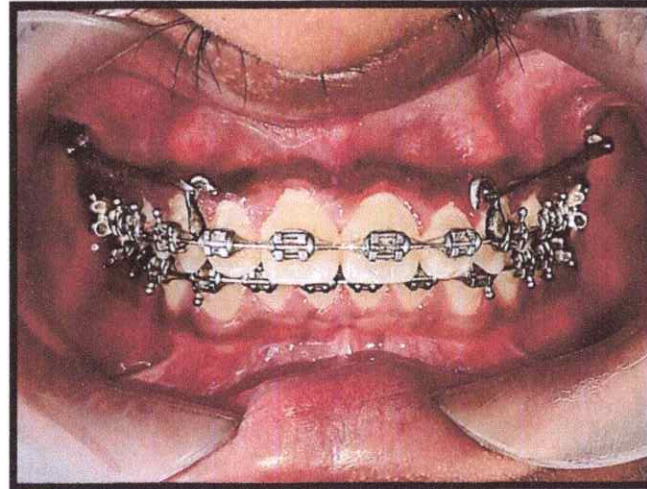

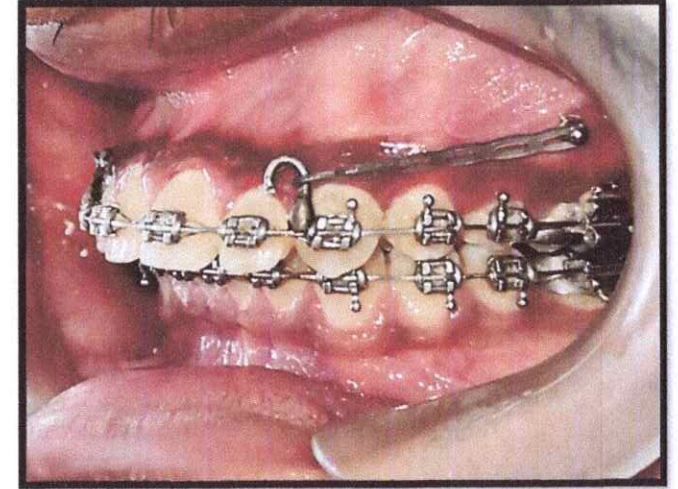

PT NAME: L. SANJANA

AGE/SEX: 19/F

OP NUMBER: 2193368

CASE SERIES: BB-02

PRE TREATMENT INTRA ORAL PHOTOGRAPHS



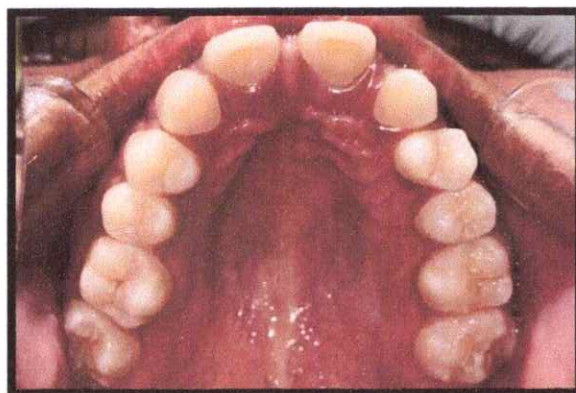

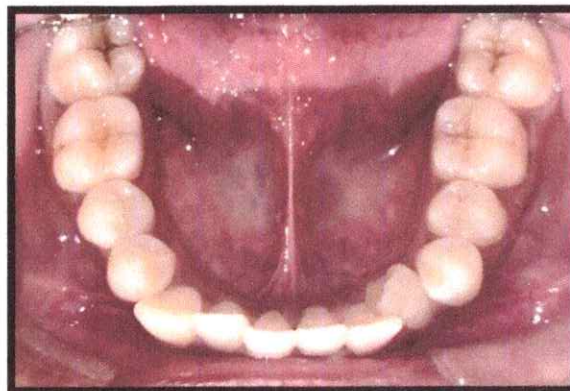

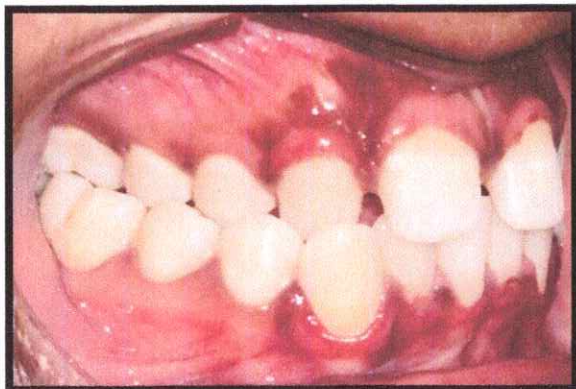

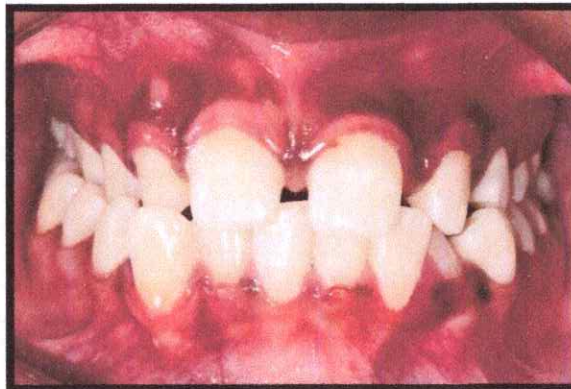

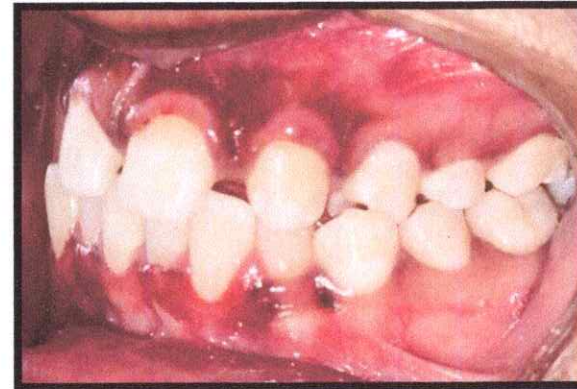

PT NAME: L. SANJANA

AGE/SEX: 19/F

OP NUMBER: 2193368

CASE SERIES: BB-02

CEMENTATION OF RAPID PALATAL EXPANDER



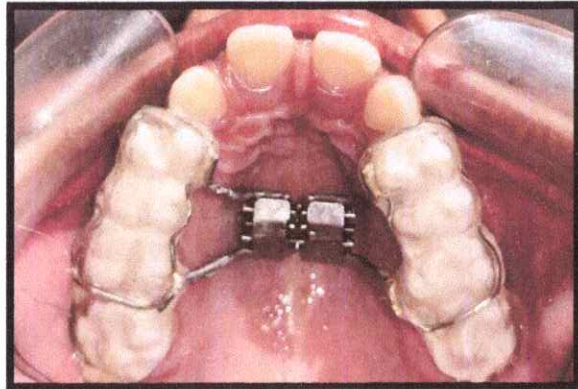

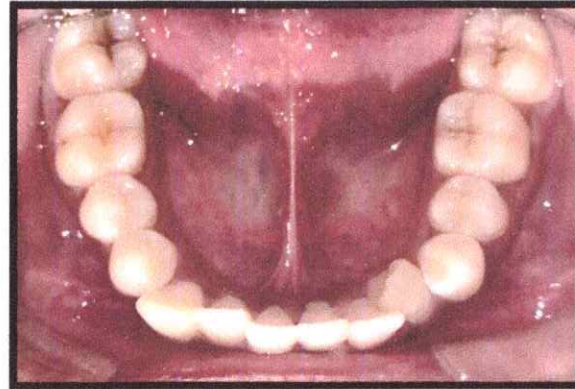

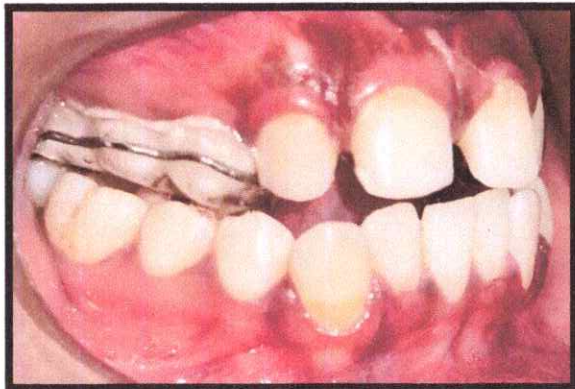

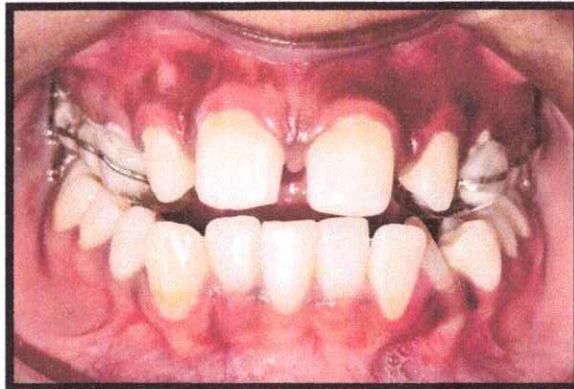

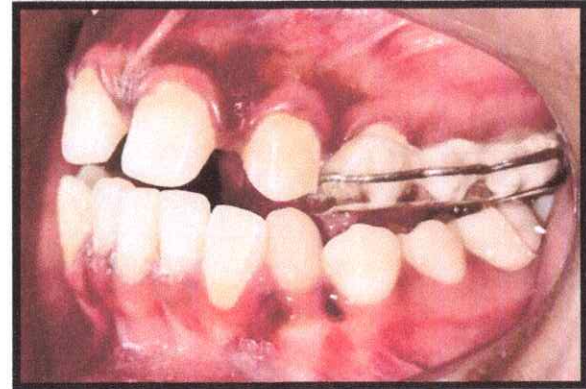

PT NAME: LIKITH ADITYA

AGE/ SEX:13/ M

OP NUMBER: 2105057

CASE SERIES: AY-13

PRE TREATMENT INTRAORAL PHOTOGRAPHS



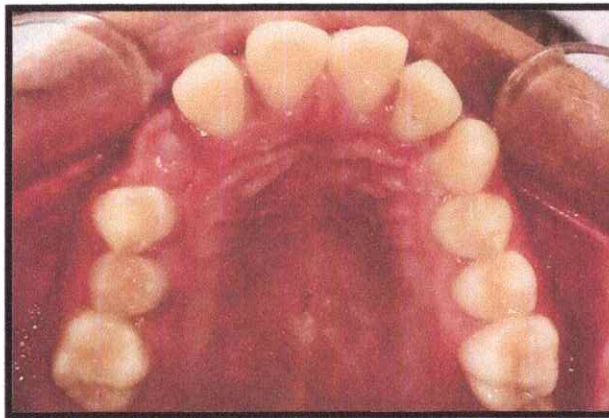

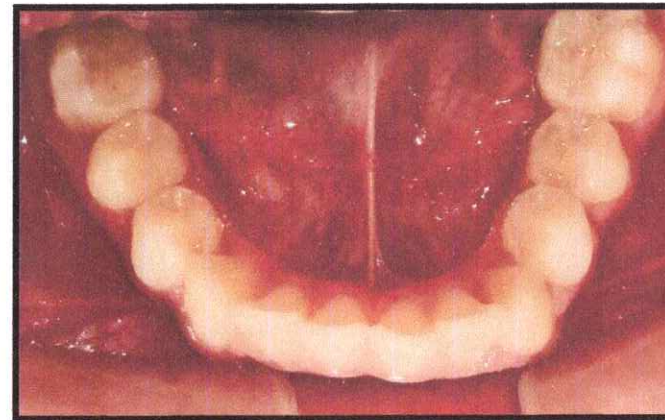

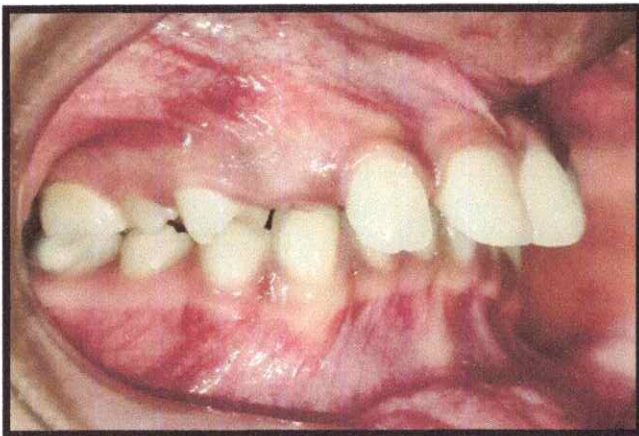

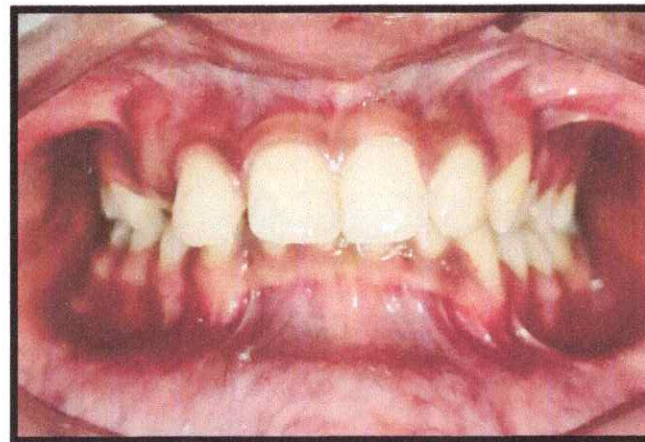

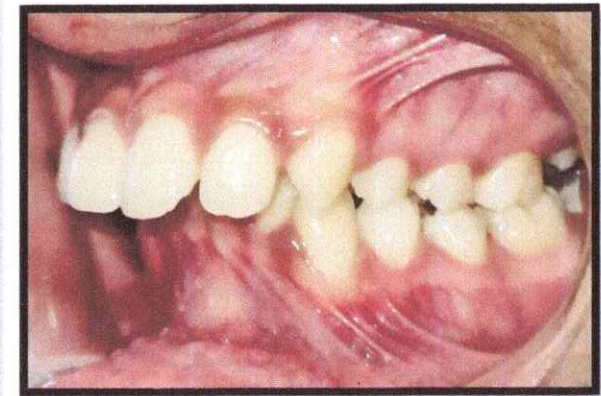

PT NAME: LIKITH ADITYA

AGE/ SEX:13/ M

OP NUMBER: 2105057

CASE SERIES: AY-13

FIXED TWIN BLOCK

