

Department of Periodontics
Special Cases

JANUARY 2026

DATE: 03/01/2026

PATIENT NAME: RENUKA

AGE/SEX:35/F

OP NUMBER: 2121506

ADDRESS: KHAMMAM

TREATMENT DONE: ROOT COVERAGE USING FREEGINGIVAL GRAFT



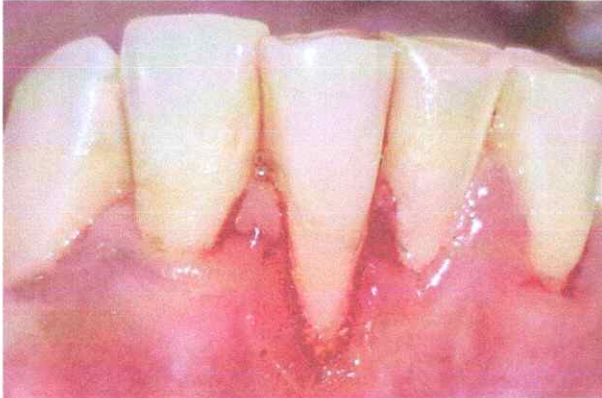

PRE-OPERATIVE VIEW irt 31



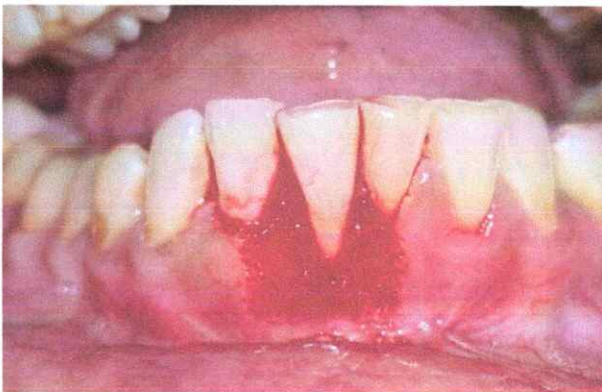

DE EPITHELIZATION irt 31



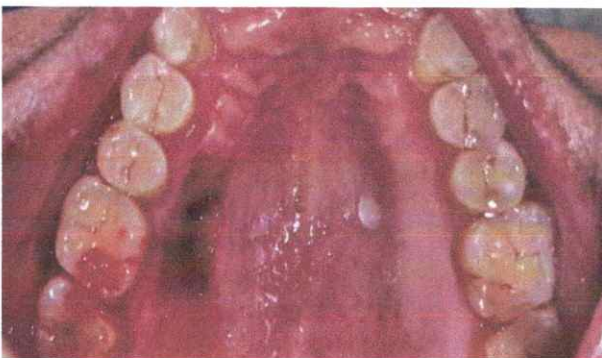

DONOR AREA



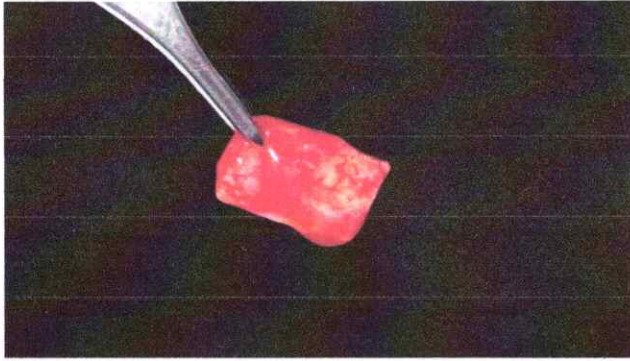

HARVESTED FREEGINGIVAL GRAFT



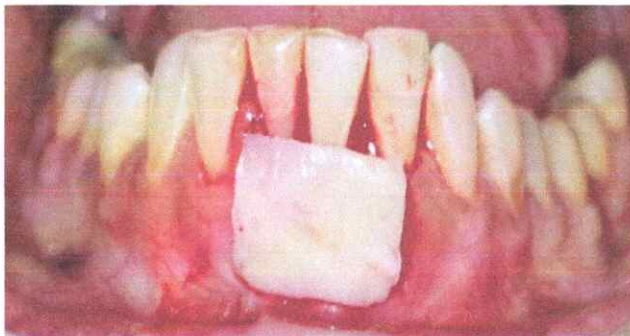

FGG PLACED irt 31



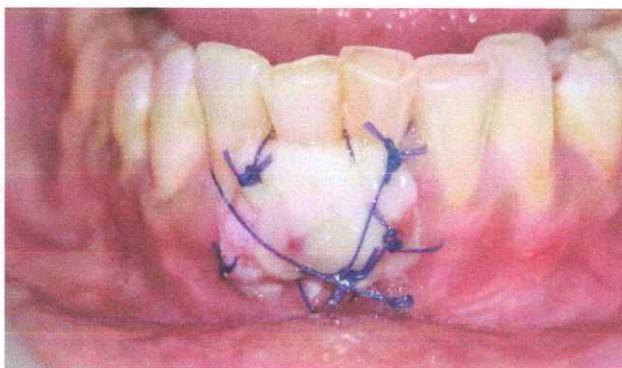

SUTURING



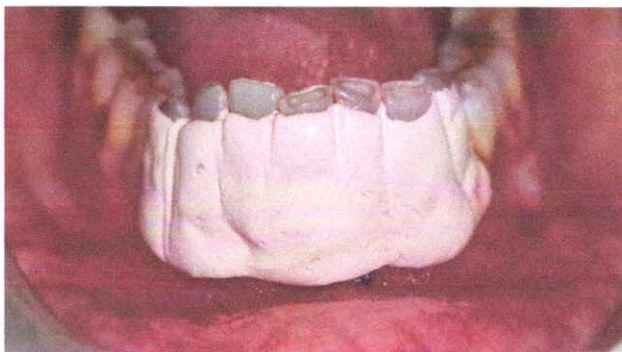

PERIODONTAL PACK PLACED

DATE: 10/01/2026

PATIENT NAME: SURYAKUMARI

AGE/SEX: 70/F

OP NUMBER: 2162783

ADDRESS: KHAMMAM

TREATMENT DONE: FULL MOUTH CURETTAGE USING DIODE LASER



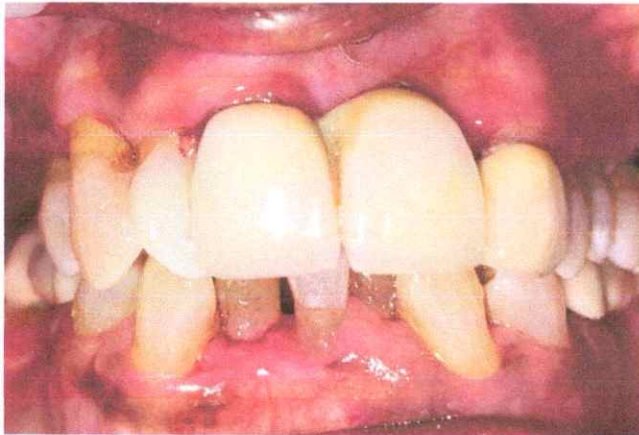

PRE-OPERATIVE VIEW



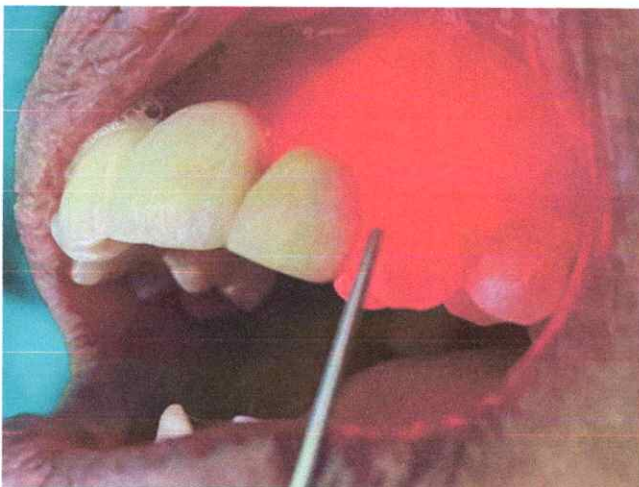

DIODE LASER CURETTAGE



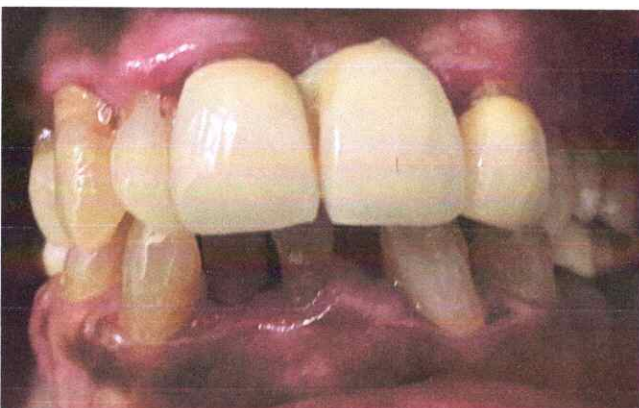

IMMEDIATE POST- OP

FEBRUARY 2026

DATE: 02/02/2026

PATIENT NAME: G.SRIVIDHYA

AGE/SEX:28/F

OP NUMBER: 2171796

ADDRESS: KHAMMAM

**TREATMENT DONE: EXCISION OF FIBROMA IRT LOWER LIP USING
ELECTROCAUTERY**



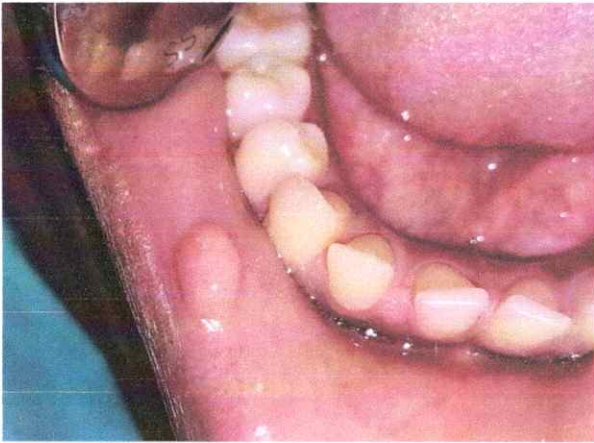

PRE-OPERATIVE VIEW



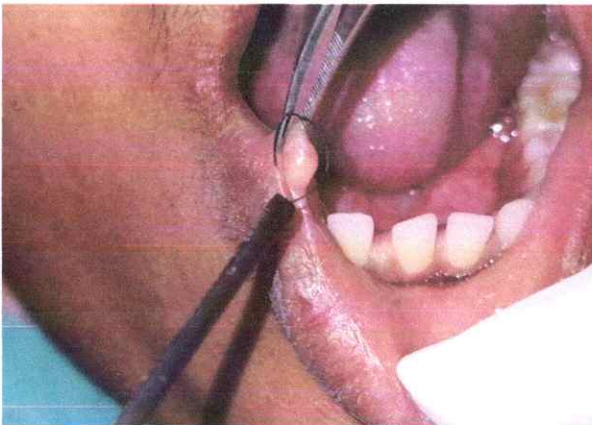

**EXCISION OF FIBROMA USING
ELECTROCAUTERY**



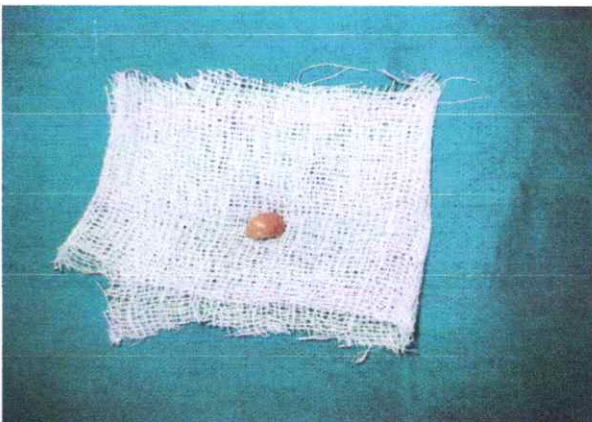

EXCISED TISSUE



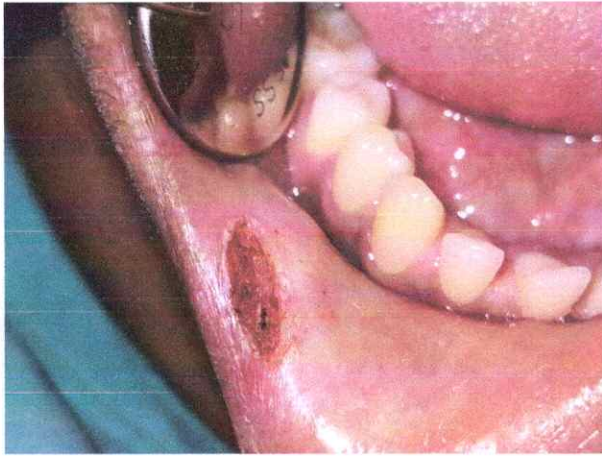

IMMEDIATE POST -OPERATIVE
VIEW

DATE: 19/02/2026

PATIENT NAME: S.UPPALAMMA

AGE/SEX:45/F

OP NUMBER: 2149739

ADDRESS: KHAMMAM

TREATMENT DONE: V-Y PLASTY FRENECTOMY IRT 11,21



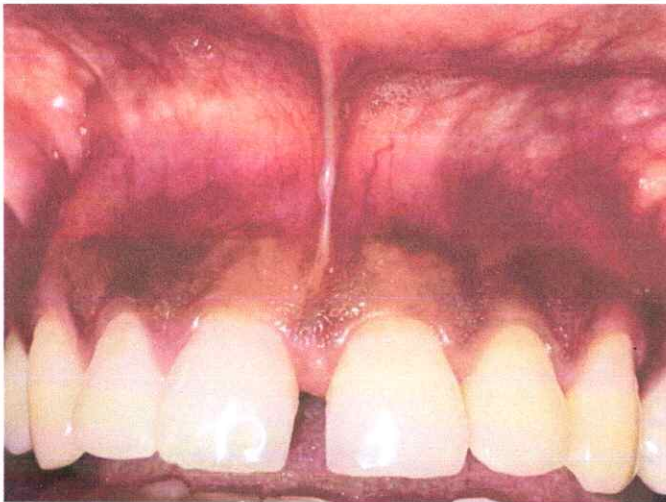

PRE-OPERATIVE VIEW



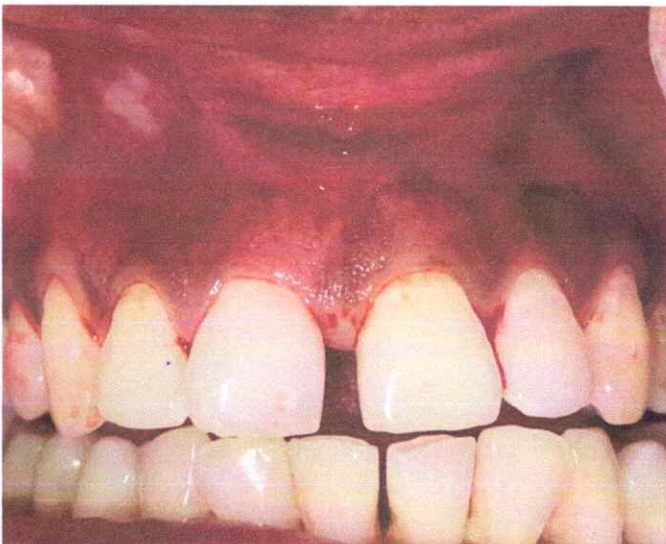

INTRA-OPERATIVE VIEW



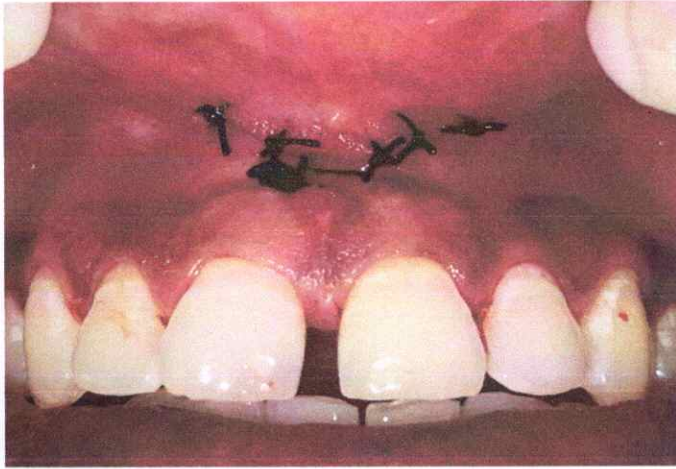

SUTURES PLACED



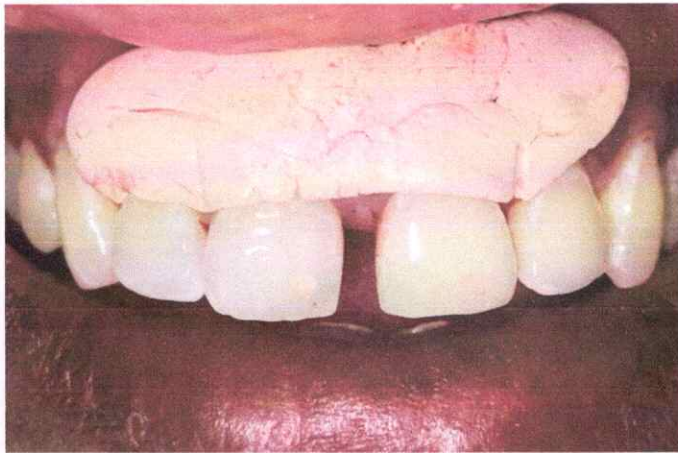

PERIODONTAL PACK
PLACED



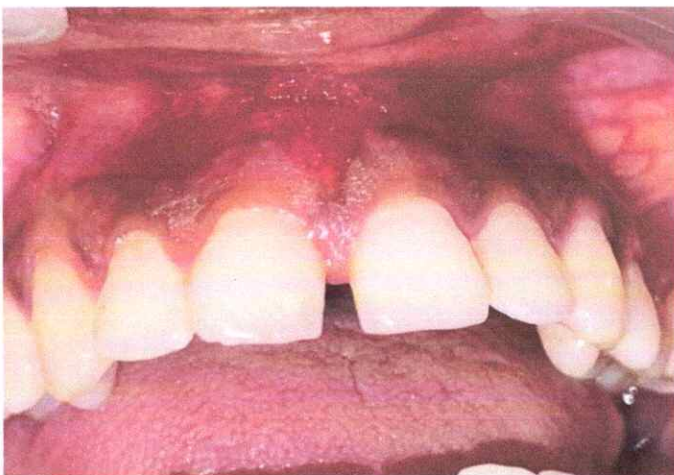

1 WEEK POST-OPERATIVE
VIEW

DATE: 27/02/2026

PATIENT NAME: Y.DHANALAXMI

AGE/SEX:58/F

OP NUMBER: 2181204

ADDRESS: KHAMMAM

TREATMENT DONE: ANTIMICROBIAL PHOTODYNAMIC THERAPY



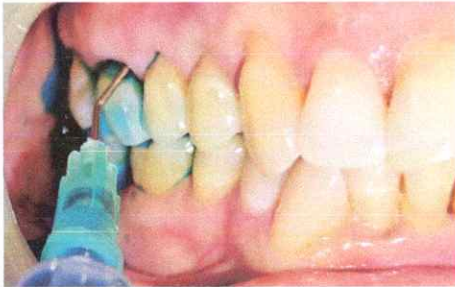

APPLICATION OF METHYLENE BLUE DYE



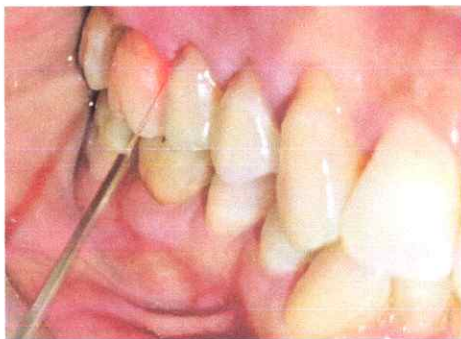

PLACEMENT OF LASER TIP AT THE BASE OF THE
POCKET



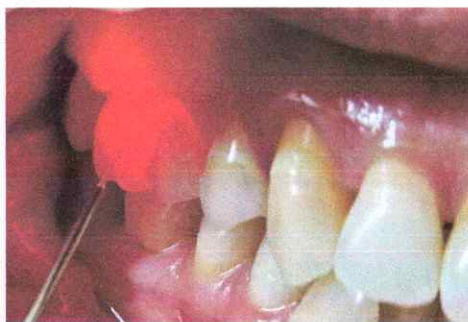

DIODE LASER TIP OF WAVELENGTH 650 nm IS
PLACED AT THE BASE OF THE POCKET

MARCH 2026

DATE: 02/03/2026

PATIENT NAME: A.SRILATHA

AGE/SEX:38/F

OP NUMBER: 2180110

ADDRESS: KARUNAGIRI

TREATMENT DONE: LOW LEVEL LASER THERAPY.



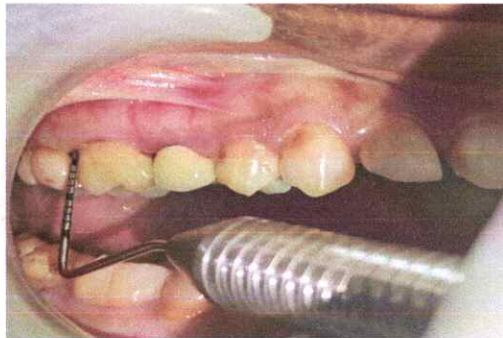

PREOPERATIVE PROBING POCKET DEPTH



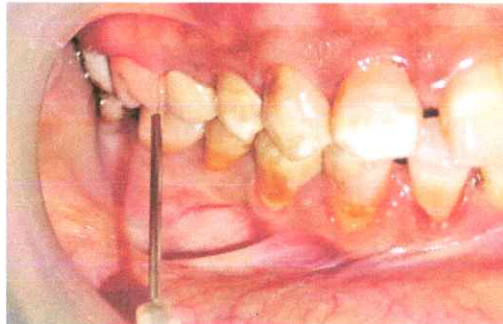

PLACEMENT OF LASER TIP AT THE BASE OF THE POCKET



DIODE LASER TIP OF WAVELENGTH 650 nm IS PLACED AT THE BASE OF THE POCKET



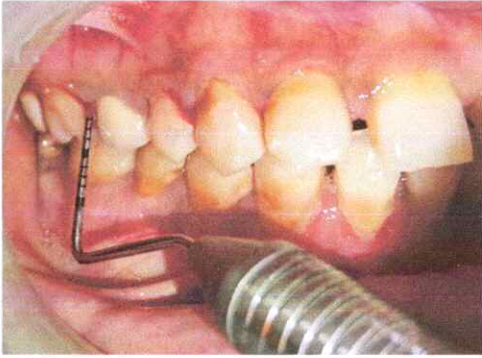

1MONTH POSTOPERATIVE PROBING POCKET
DEPTH

DATE: 12/03/2026

PATIENT NAME: RAJESH

AGE/SEX:32/M

OP NUMBER: 2140445

ADDRESS: KHAMMAM

TREATMENT DONE: POCKET REDUCTION THERAPY USING BORIC ACID GEL



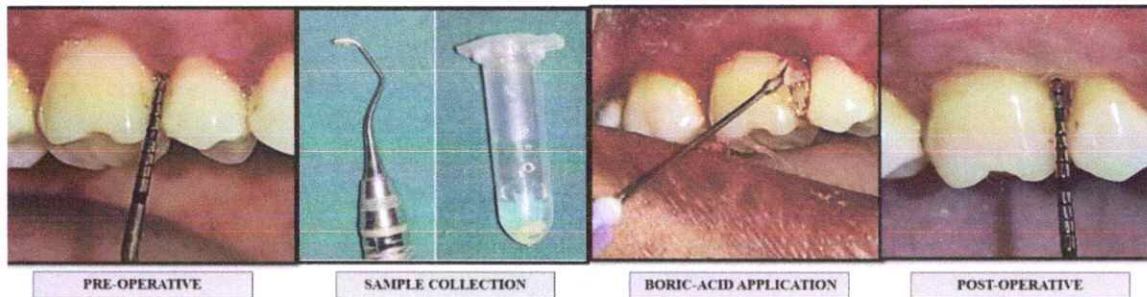

DATE: 12/03/2026

PATIENT NAME: P. BHAGYA LAXMI

AGE/SEX:20/F

OP NUMBER: 2183360

ADDRESS: KHAMMAM

TREATMENT DONE: POCKET REDUCTION THERAPY USING SRP+LASER



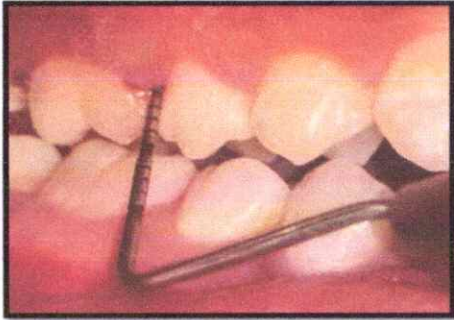

PRE-OP VIEW



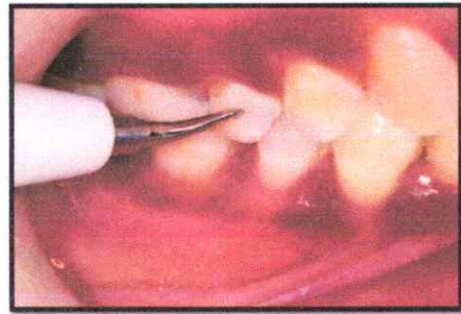

SRP



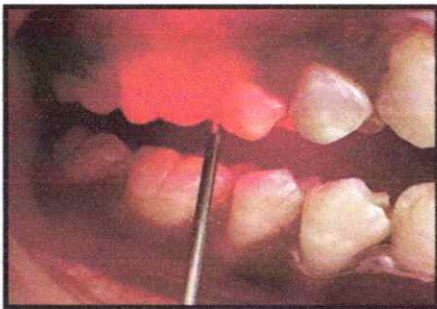

DIODE LASER IRRADIATION



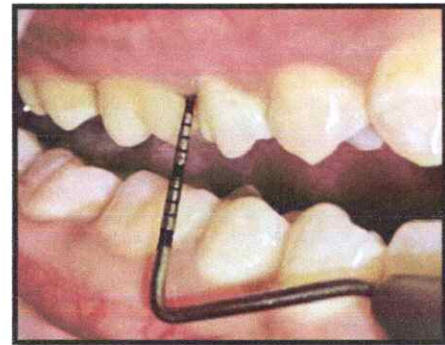

4 WEEK POST-OP VIEW

DATE:13/03/2026

PATIENT NAME:S.SRINIVAS

AGE/SEX:29/F

OP NUMBER:2186866

ADDRESS: KODUMURU

TREATMENT DONE: ANTIMICROBIAL PHOTODYNAMIC THERAPY



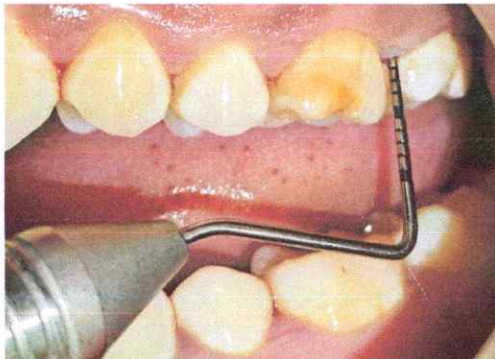

**PREOPERATIVE PROBING POCKET
DEPTH**



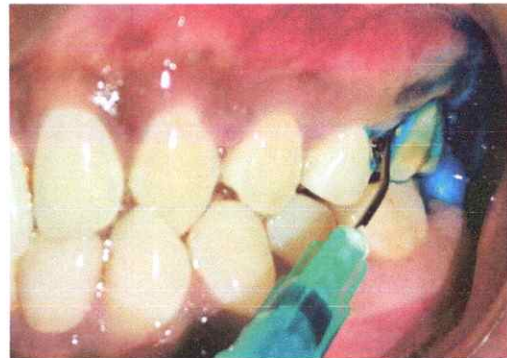

**APPLICATION OF METHYLENE
BLUE DYE**



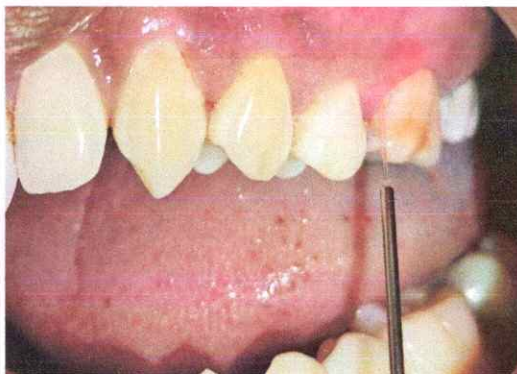

**PLACEMENT OF LASER TIP AT
THE BASE OF THE POCKET**



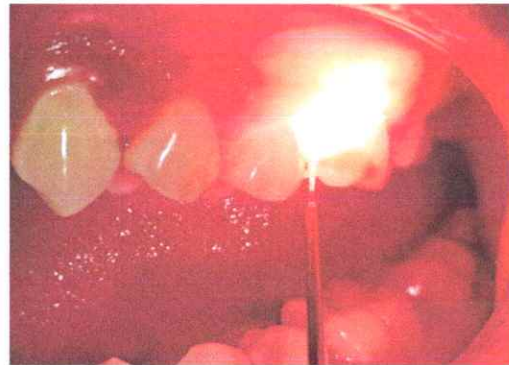

**DIODE LASER TIP OF
WAVELENGTH 650 nm IS PLACED
AT THE BASE OF THE POCKET**



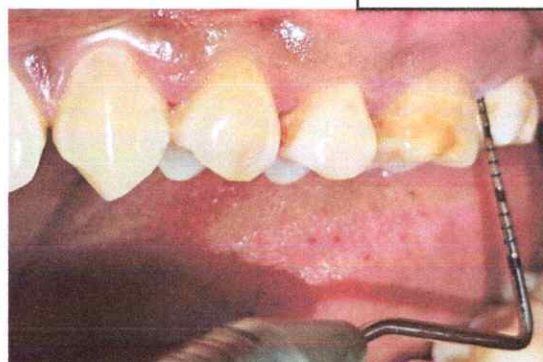

**1MONTH POSTOPERATIVE PROBING POCKET
DEPTH**

DATE: 14/03/2026

PATIENT NAME: K SRINIVAS RAO

AGE/SEX:50/M

OP NUMBER: 2045648

ADDRESS: KODADA

TREATMENT DONE: HORIZONTAL RIDGE AUGMENTATION irt 14



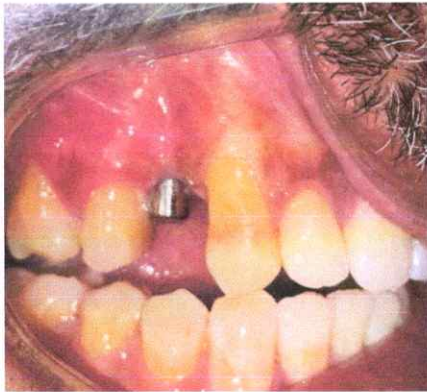

PRE-OPERATIVE VIEW irt 14



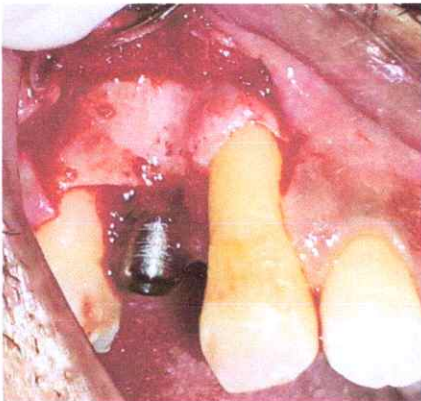

FULL THICKNESS MUCOPERIOSTEAL
FLAP ELEVATED IRT 14 WITH VERTICAL
RELEASING INCISIONS



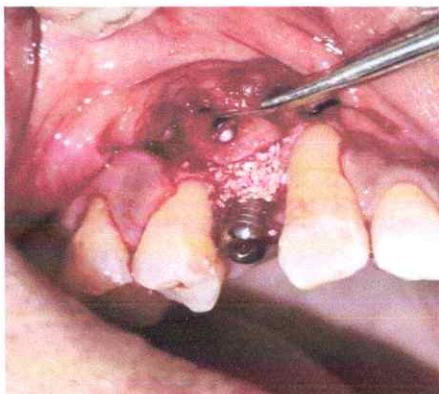

FDBA BLOCK PLACED IRT 14 USING
TITANIUM SCREW ALONG WITH
PLACEMENT OF FDBA PARTICULATE
GRAFT



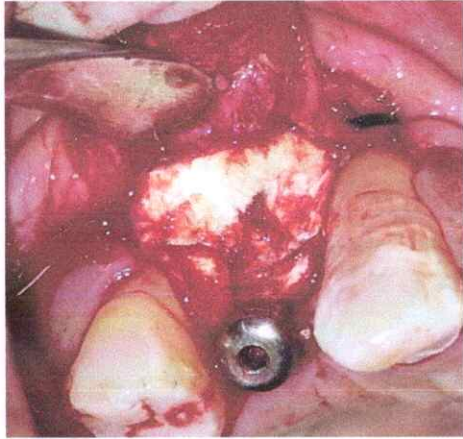

CHORION MEMBRANE PLACEMENT
IRT 14



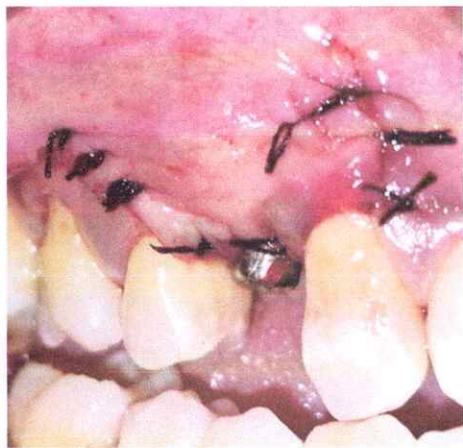

4-0BBBS SUTURES PLACED IRT 14



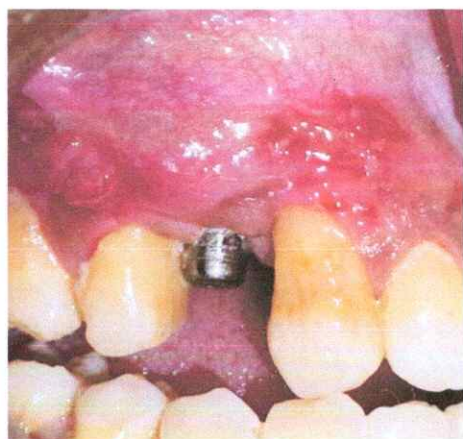

ONE WEEK POST OPERATIVE IRT 14



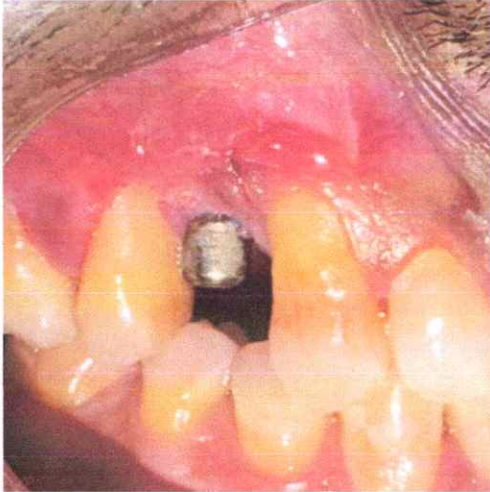

ONE MONTH POST OPERATIVE IRT 14

DATE: 18/03/2026

PATIENT NAME: R. RAVI

AGE/SEX:21/M

OP NUMBER: 2188549

ADDRESS: KHAMMAM

**TREATMENT DONE: POCKET REDUCTION THERAPY USING SRP+ 0.2%
CHLORHEXIDINE+LASER**



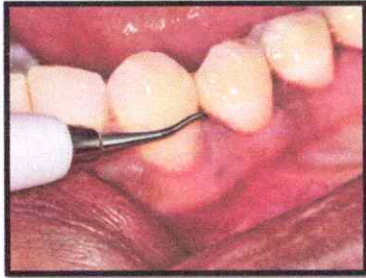

SRP



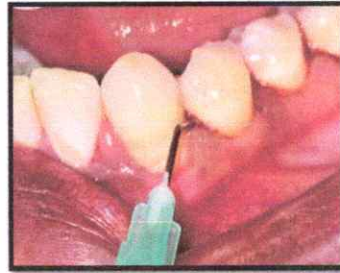

0.2%CHX Irrigation



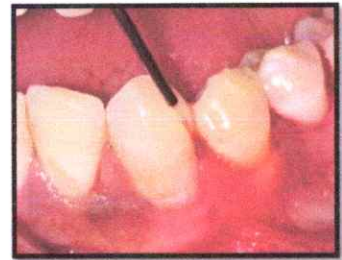

Diode Laser Irradiation



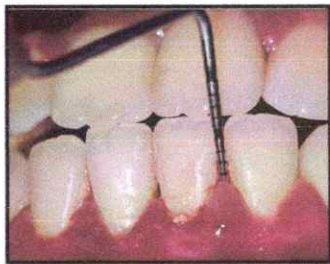

Pre-operative



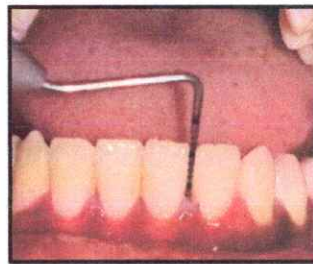

4 weeks post-op

DATE: 23/03/2026

PATIENT NAME: M.MADHU

AGE/SEX:30/M

OP NUMBER: 2189605

ADDRESS: SURYAPET

**TREATMENT DONE: POCKET REDUCTION THERAPY USING SRP+ 3%
HYDROGEN PEROXIDE+LASER**



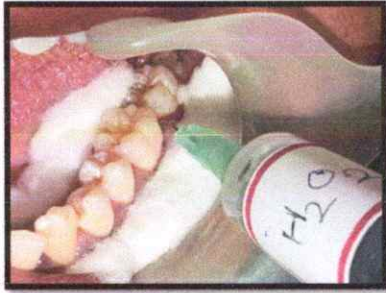

3%HYDROGEN
PEROXIDE



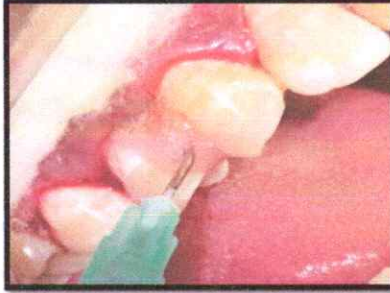

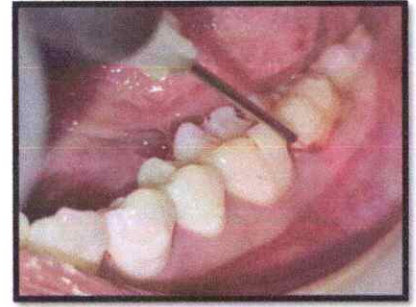

Photoactivation With
Diode Laser



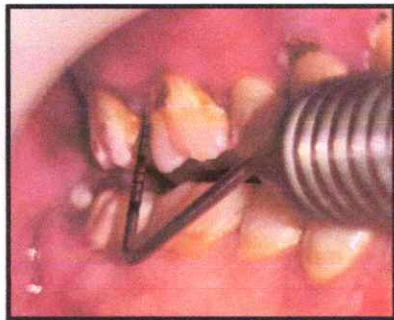

Pre-operative



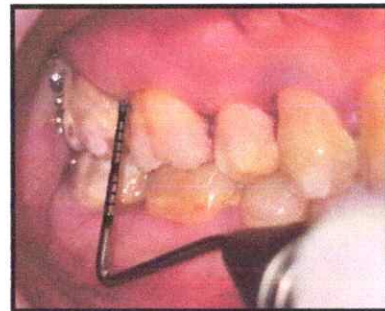

4 weeks post-op

APRIL 2026

DATE: 11/04/2026

PATIENT NAME: P. LAXMI

AGE/SEX:50/F

OP NUMBER: 2169570

ADDRESS: DONAKAL

**TREATMENT DONE: SOCKET PRESERVATION IRT 41 & RIDGE
AUGMENTATION IRT 31 USING DFDDBA & CHORION MEMBRANE**



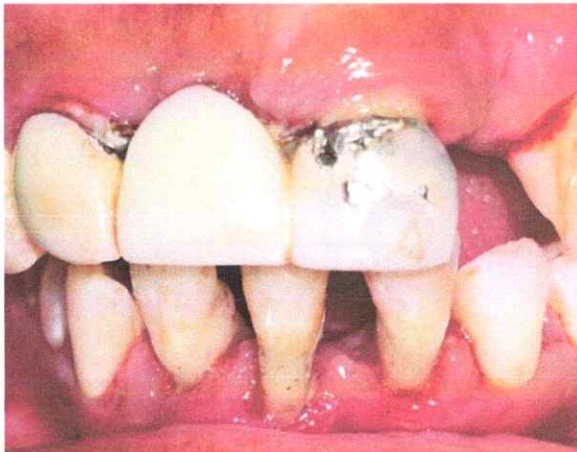

PRE-OPERATIVE VIEW IRT 41,31



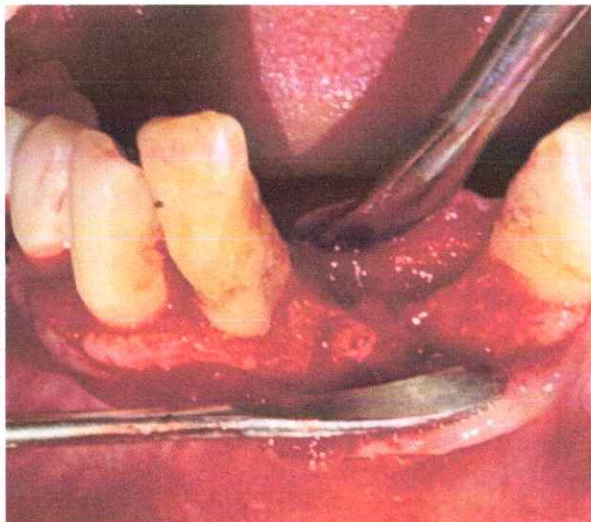

FULL THICKNESS MUCOPERIOSTEAL
FLAP ELAVTED IRT 41,31



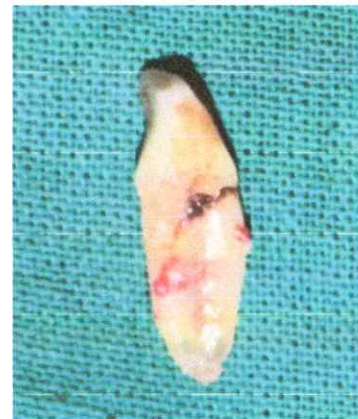

EXTRACTED IRT 41



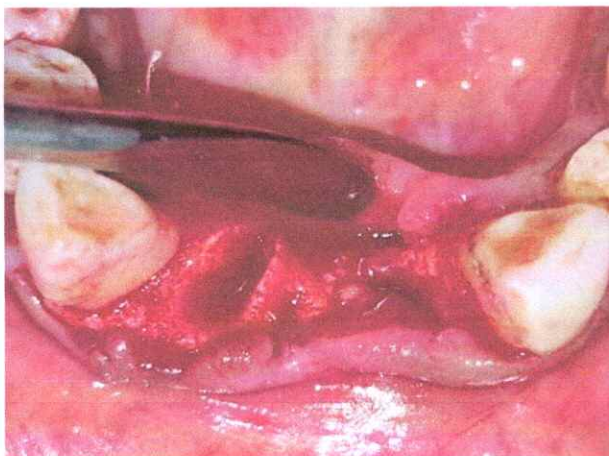

IMMEDIATE POST EXTRACTION
IRT 41



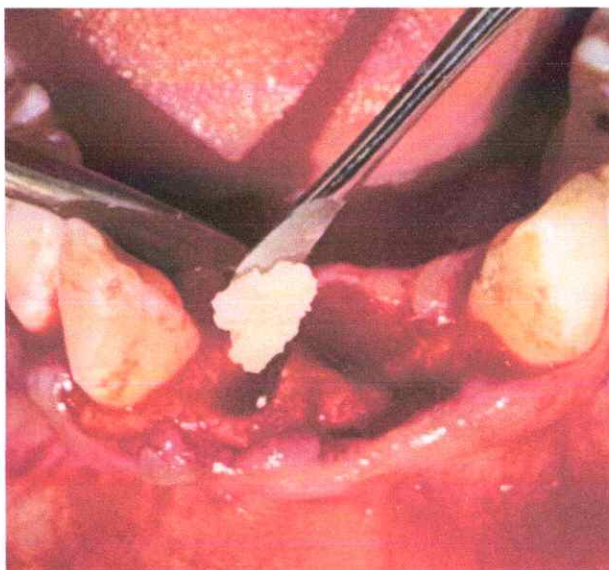

DFDBA GRAFT IRT 41,31



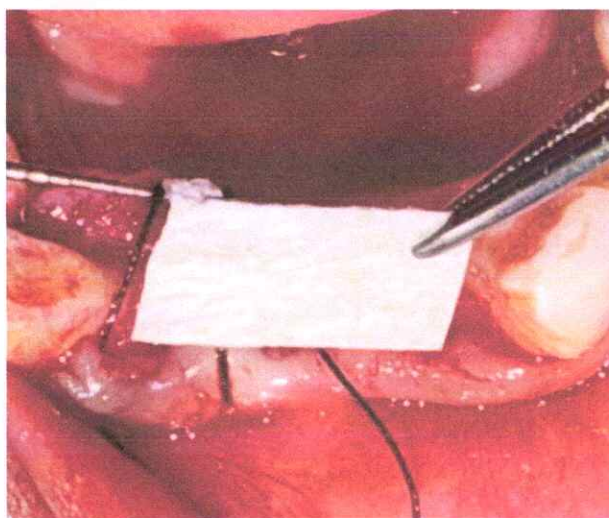

CHORION IRT 41,31



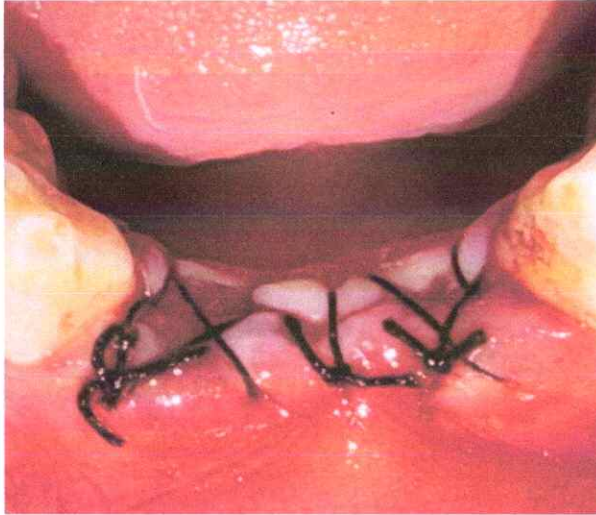

SUTURING IRT 41,31



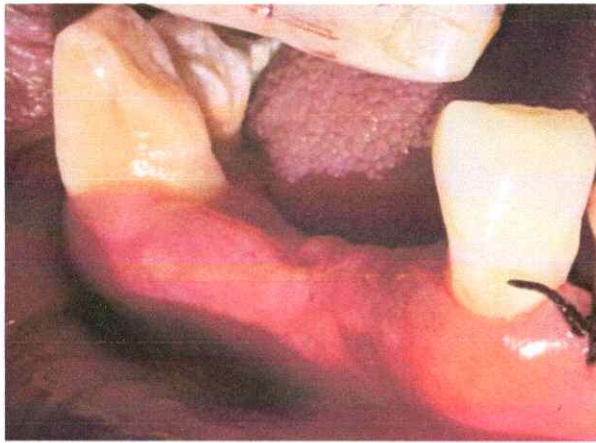

ONE WEEK POST OP VIEW

DATE: 24/04/2026

PATIENT NAME: UPENDER RAO

AGE/SEX:45/M

OP NUMBER: 2191437

ADDRESS: KHAMMAM

TREATMENT DONE: NON-INCISIONAL PAPILLA SURGICAL APPROACH





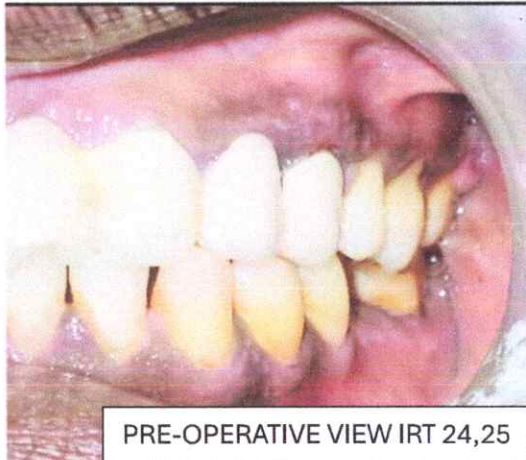

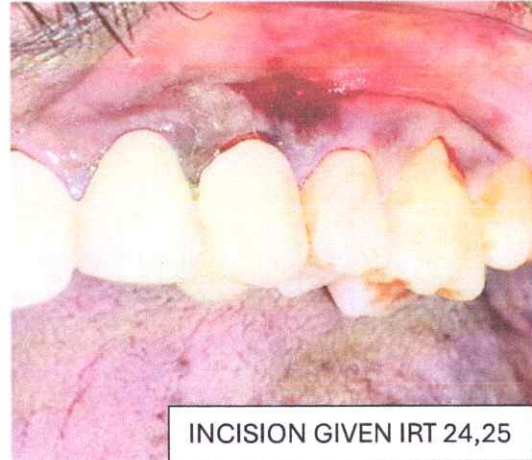

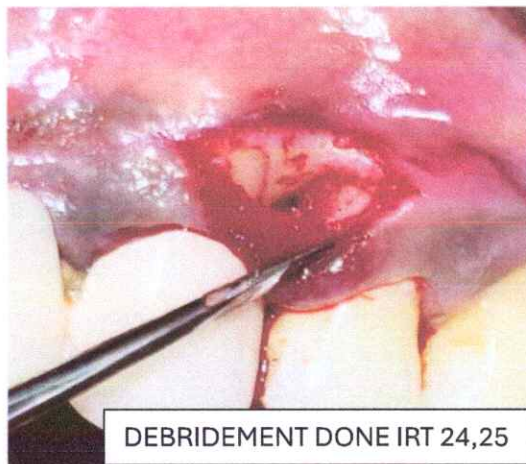

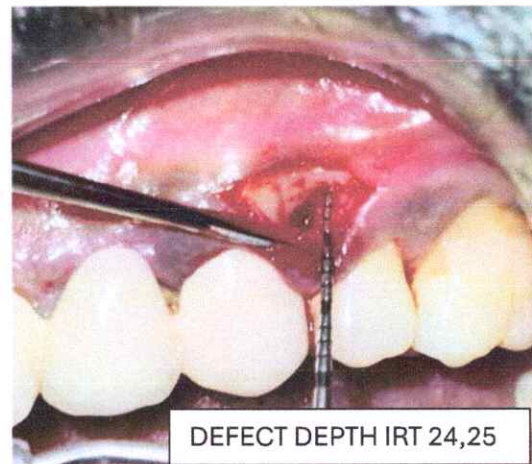

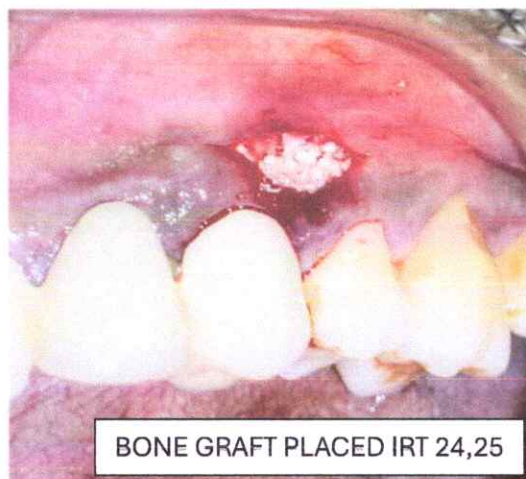

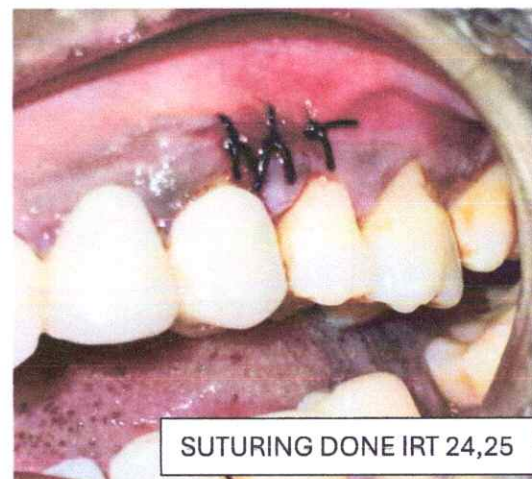

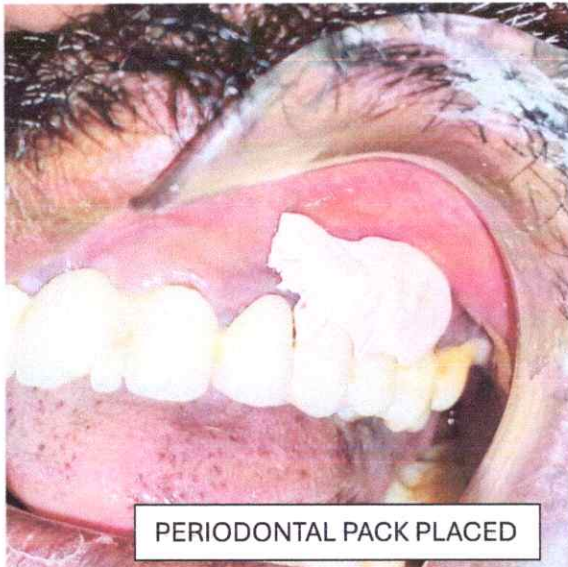

PERIODONTAL PACK PLACED



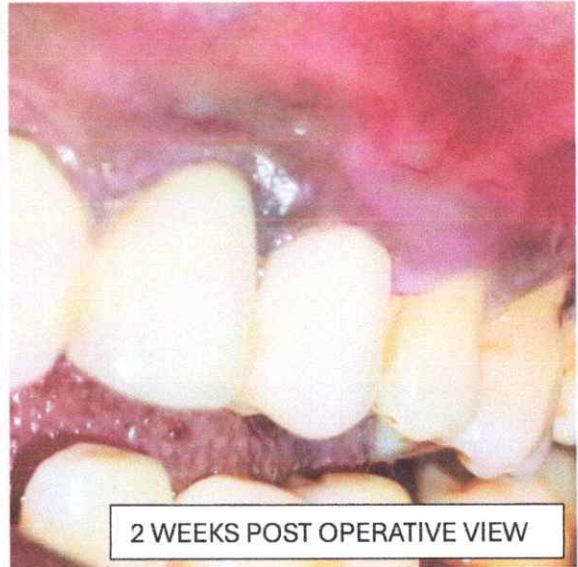

2 WEEKS POST OPERATIVE VIEW

DATE: 24/04/2026

PATIENT NAME:

AGE/SEX:

OP NUMBER:

ADDRESS: KHAMMAM

TREATMENT DONE: GINGIVECTOMY USING LASER

