

MAMATA DENTAL COLLEGE, KHAMMAM

DEPARTMENT OF PEDIATRIC AND PREVENTIVE DENTISTRY

LIST OF SPECIAL CASES

S.NO	DATE	OP.NO	PT. NAME	AGE	DIAGNOSIS	TREATMENT DONE
1.	8-1-26	2165294	B.Spoorthi	9/F	Gingival hyperplasia	Gingivectomy
2.	13-1-26	2067270	P.Manish	11/M	Chronic irreversible pulpitis irt 21	Post and core placement irt 21
3.	20-1-26	2171441	B.Harshini	5/F	Pericoronitis irt 36	Operculectomy irt 36
4.	13-2-26	2174053	M.Rani	13/F	Chronic irreversible pulpitis irt 45	Apexification irt 45
5.	9-3-2026	2137700	M.Aaradhya	14/F	Impacted teeth irt 21	Surgical excision and Orthodontic extrusion irt 21
6.	24-4-26	2198532	R.Abhimanya	12/M	Mesiodens irt 11&21	Surgical Extraction irt mesiodens
7.	1-5-26	2200582	Thanish	10/M	Impacted irt 11, 21	Operculectomy done irt 11,21
8.	4-5-26	2023883	Tanvitha Sai	5/F	Class III malocclusion	Impressions taken
9.	8-5-26	2202625	D. Rakesh	13/m	Extrusion irt 32 Peri apical cyst irt 22	Splinting done irt 23,22,21,11,12,13
10.	15-5-26	2200272	Yuvaraj	11/M	Talon's cusp	Enameloplasty irt 11,21
11.	15-5-26	2202976	Rohith Sai	9/M	Ellis class v	Allotransplantation done irt 21 Splinting done irt 11,12,13,21,22,23
12.	21-5-26	2206319	Rithika	6/F	Pericoronitis irt 46	Operculectomy done irt 46
13.	21-5-26	2206293	A. Kishore	10/M	Mesiodens irt 11,21	Extraction done
14.	23-5-26	2199926	K. Janavi	11/F	Class I malocclusion with anterior proclination	Myobrace insertion done
15.	27-5-26	22080407	Naga Varshith	9/M	Ellis class VI irt 21 Class IX irt 63	extraction and splinting done irt 63,21
16.	29-5-26	2206690	Lokesh	11/M	Mesiodens irt 11,21	Extraction done
17.	1-6-26	2206266	Gagan Pratheek	3/M	Ellis class IX irt 51	RPD given
18.	2-6-26	2209936	B. Chathish	13/M	Clinically missing irt 11	Incision given irt 11
19.	13-6-26	2210687	N. Lasritha	8/F	Angle's class I with anterior proclination	myobrace given
20.	16-6-26	2200968	Dhanush	7/M	Chronic irreversible pulpitis irt 84,85,75	RPD given
21.	18-6-26	2102132	Venkat Rao	12/M	Dental caries irt 47,46,44,45,34,35,36,37,16,26	GIC irt 44,45,46,34,35,26 SDF irt 16,37,47
22.	23-6-26	2205845	Rushikesh	10/M	Chronic irreversible pulpitis	Apexification done

					irt 11,21	irt 11,21
23.	25-6-26	2202696	Uday Saketh	8/M	Subluxation irt 11	Flexible splinting given irt 11
24.	30-6-26	2210712	Renesh Arya	5/M	Chronic irreversible pulpitis irt 74	3D space maintainer given irt 74
25.	1-7-26	221914	Mariyam	7/F	Chronic irreversible pulpitis irt 54	3D space maintainer insertion irt 54
26.	1-7-26	2154938	S. Kishore	14/M	Chronic irreversible pulpitis irt 46	Post and core placement irt 46
27.	3-7-26	2203710	Triveni	4/F	Chronic irreversible pulpitis irt 51,52,61,62	Post and core placement irt 51,52,61,62
28.	7-7-26	2216185	Joy	13/F	Mucocoele	Mucocoele excision done
29.	16-7-26	2217648	Gagan	14/M	Multiple impacted supernumerary teeth	Surgical extraction done under GA
30.	18-7-26	2221410	k. Joshika	11/F	Anterior Proclination, increased overjet	Myobrace insertion done
31.	20-7-26	2217675	Devansh	10/M	Mucocoele	Laser excision of mucocoele done
32.	31-7-26	2228010	Deepak Kumar	11/M	Ellis class III fracture irt 21	Apexogenesis done irt 21
33.	31-7-26	2227881	Aryan Subash	7/M	Bruxism	Night guard insertion done

*TAKON
Davenwari*

**Dept. of Pedodontics &
Preventive Dentistry**
Mamata Dental College, Khammam.

LIST OF SPECIAL CASES

JANUARY 2026

GINGIVECTOMY

Name : B.Spoorthi

Age /sex : 9/F

OP.NO: 2165294

Diagnosis: Gingival hyperplasia

Treatment done : Gingivectomy

PRE OP PHOTOGRAPH



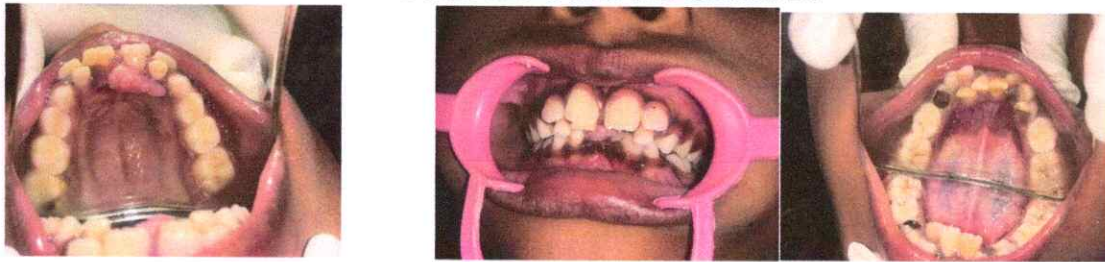

INTRA OP PHOTOGRAPH



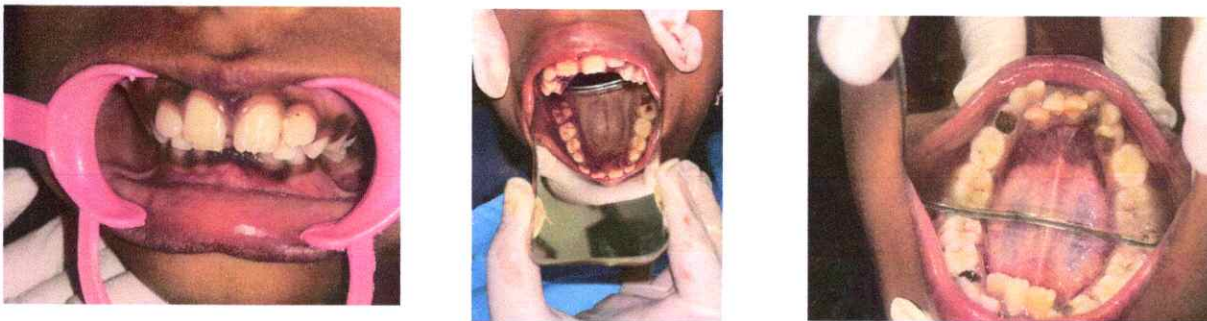

POST OP PHOTOGRAPH



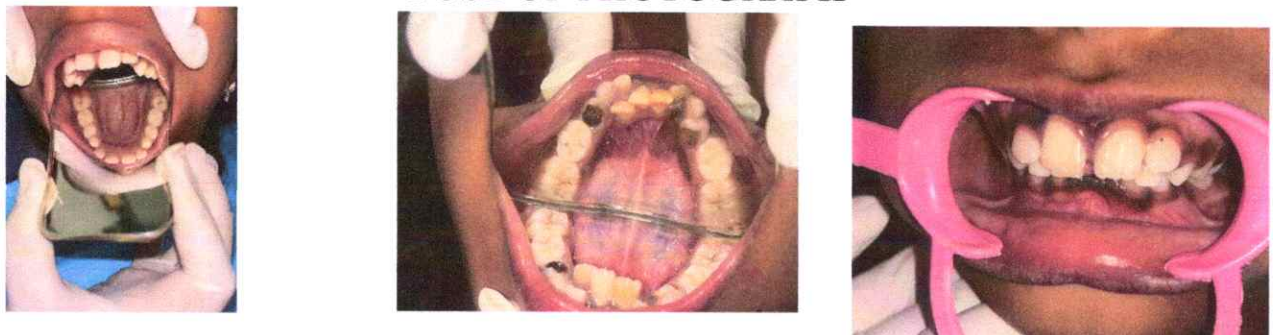

BIOLOGICAL POST AND CORE PLACEMENT IRT 21

Name : P. Manish

Age /sex : 11/male

OP.NO: 2067270

Diagnosis: Chronic irreversible pulpitis irt 21

Treatment done : Biological Post and core placement irt 21

PRE OP PHOTOGRAPH



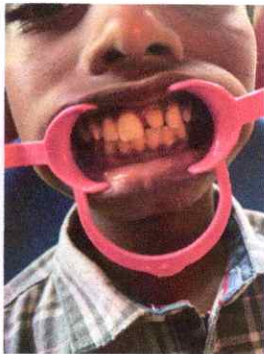

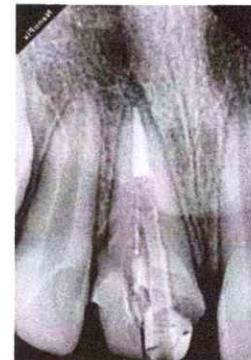

INTRA OP PHOTOGRAPH



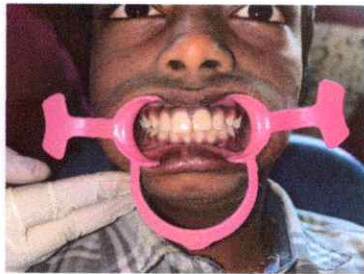

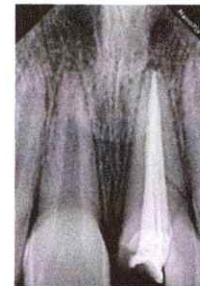

POST OP PHOTOGRAPH



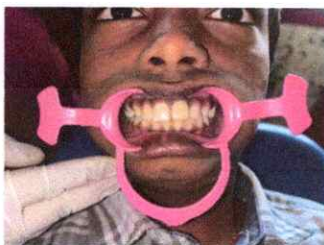

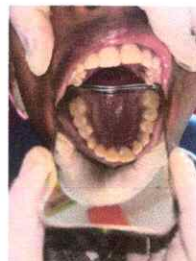

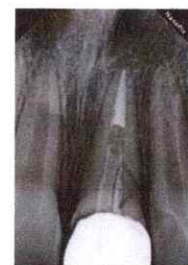

OPERCULECTOMY

Date: 20-01-2026

Patient name : B.Harshini

Age/sex : 5/M

Op number : 2171441

Diagnosis :pericoronitis irt 36

Treatment: adv operculectomy irt 36

Preop



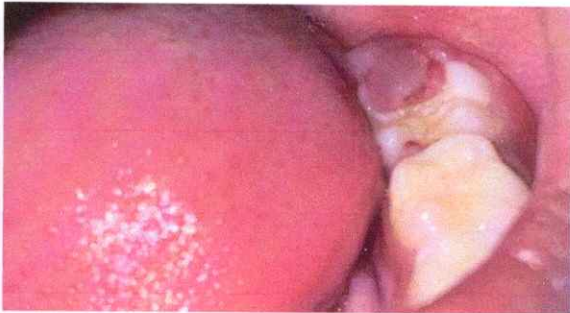

Excised tissue



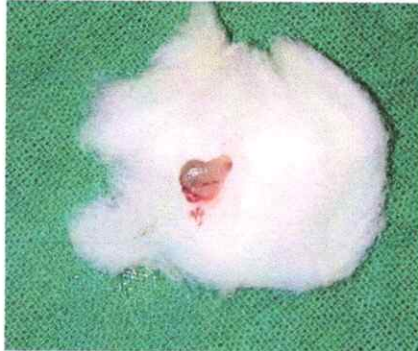

Post op



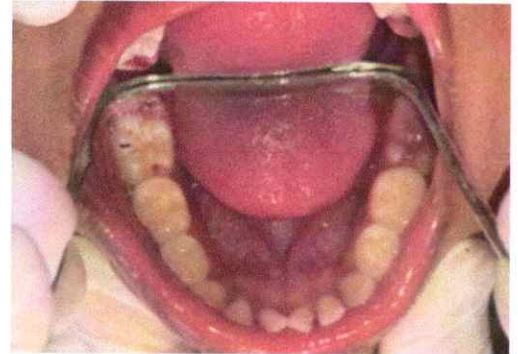

FEBRAURY
APEXIFICATION

Name: Rani.M

Age:13/F

OP NO:2174053

Treatment : Apexification irt 45

Date: 9/3/2026

Pre-operative



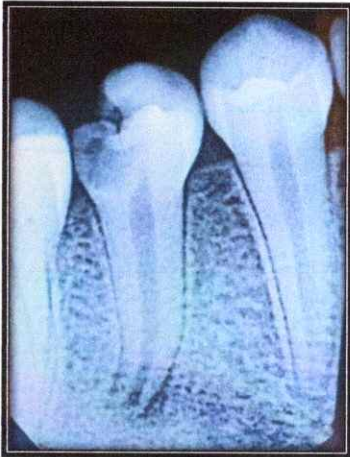

MTA placed



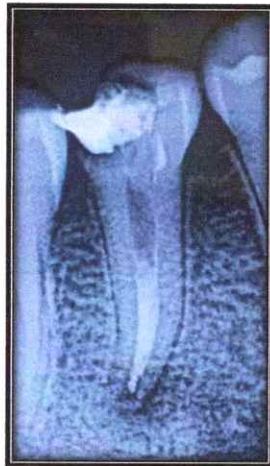

Obturation



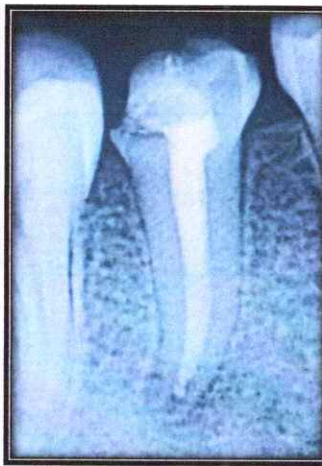

Metal ceramic crown



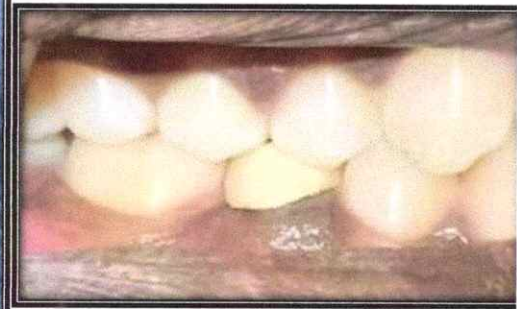

MARCH

COMPOUND ODONTOMA

Patient Name – M. Aaradhya

Age – 14 Years

Sex – Female

Op No – 2137700

Date – 29- 08-2025

Treatment – surgical extraction of compound odontome and orthodontic extrusion of 21

Pre op



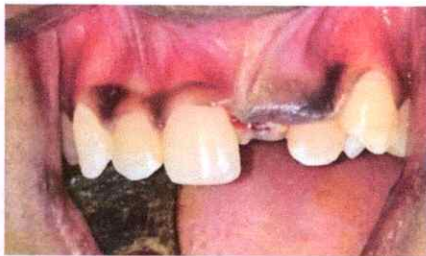

Elevation of flap



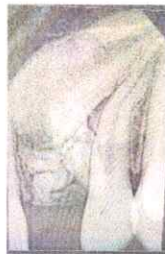

Exposure of odontoma and bone guttering done



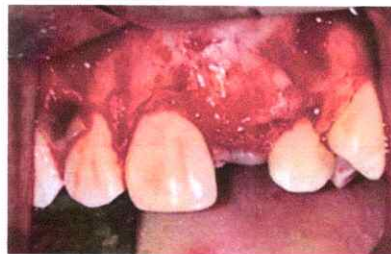

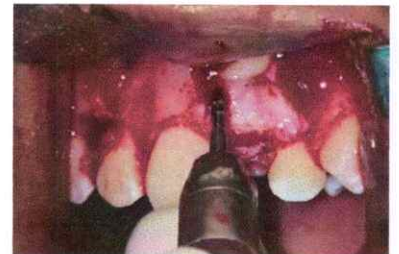

Extraction of compound odontome



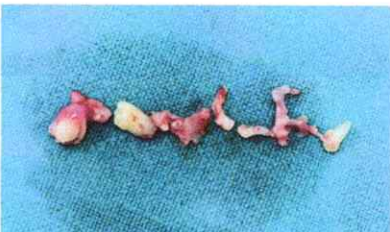

Exposure of 21



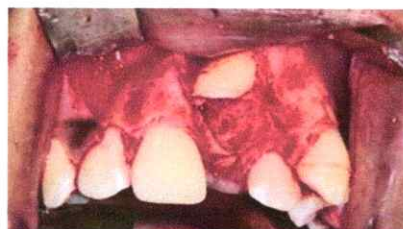

Etching of 21



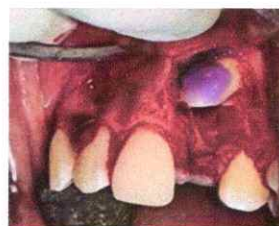

Bonding agent applied



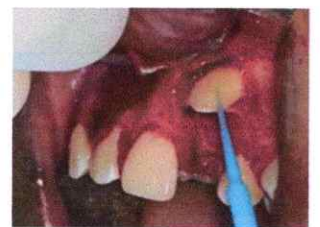

Light curing done



Bracket placement



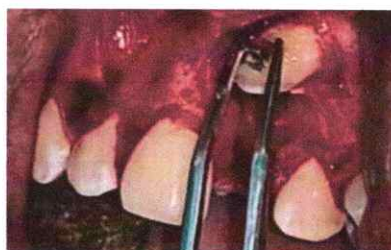

Light curing done



Suturing and bracket exposure done



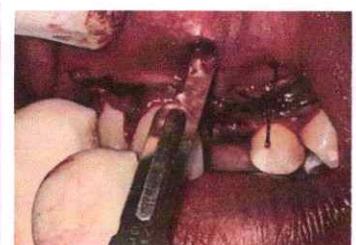

Ligature wire placed irt 21



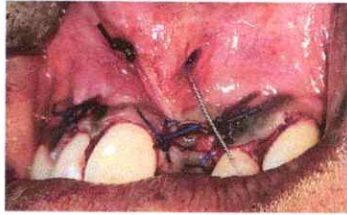

Post op



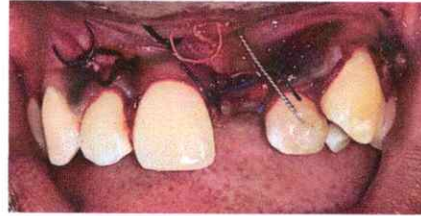

Brackets placement done irt 23 12 11 22 23 with 0.16'' niti wire, elastic modules placed and ligature wire activated



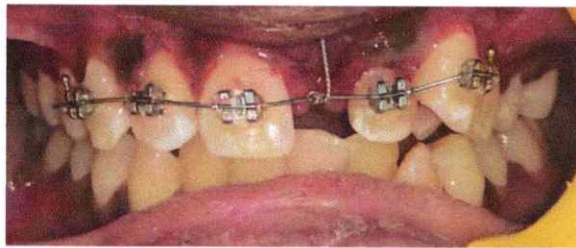

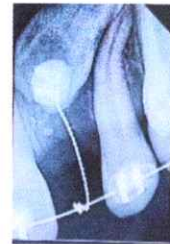

Follow up after 1 month



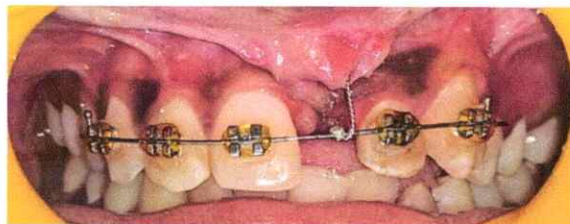

Follow up on 25-03 2026



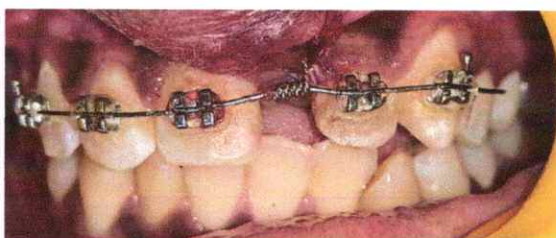

APRIL
MESIODENS

Date: 24-04-2026

Patient name : R.Abhimanya

Age/sex : 12/M

Op number : 2198532

Diagnosis: Mesiodens irt 11&21

Treatment: Extraction of mesiodens

Mesiodens irt 11&21



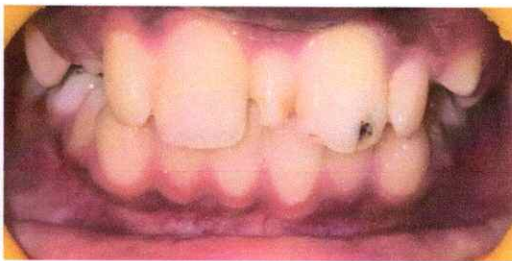

Extraction of mesiodens



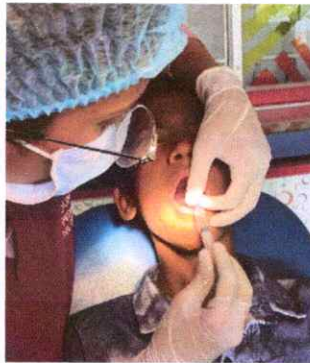

Extracted teeth



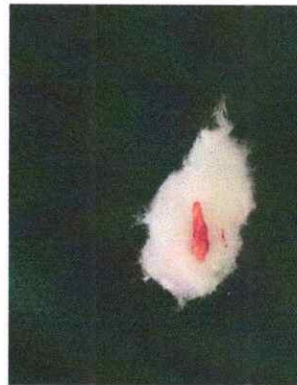

Post op image



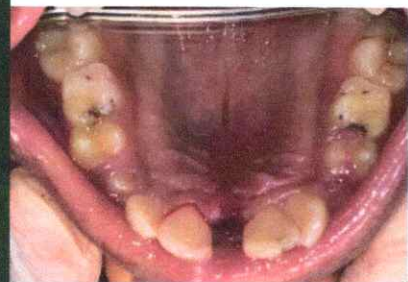

MAY

OPERCULECTOMY IRT 11 & 21

Patients name: Thanish

Age/sex: 10/M

Op number: 2200582

Treatment done: Surgical exposure irt 11 & 21

Intra oral



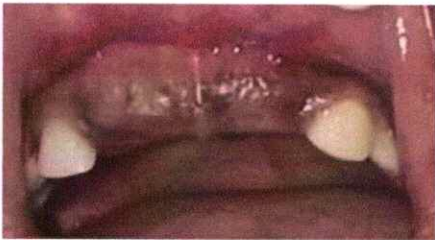

Post-op



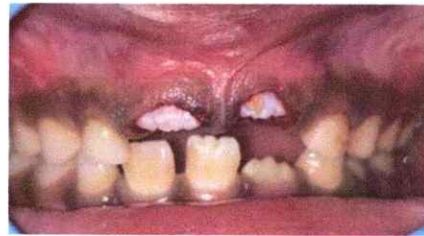

MYOBACE

Patient name: **Thanvitha**

Age: 8 years

Sex: female

Op number: 2023883

Pre operative



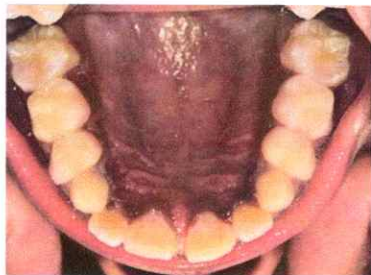

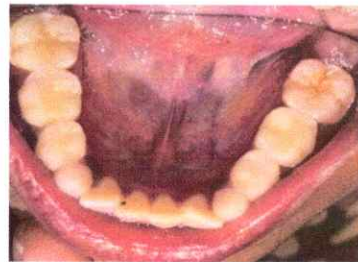

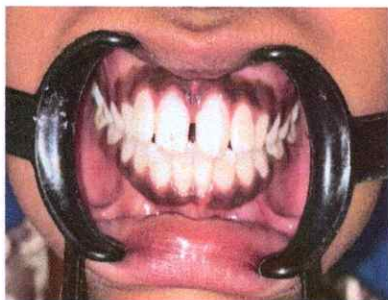

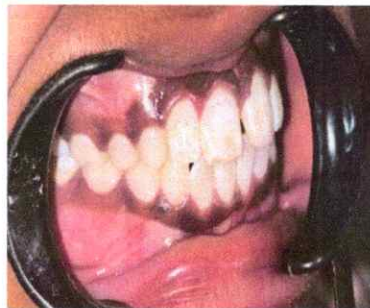

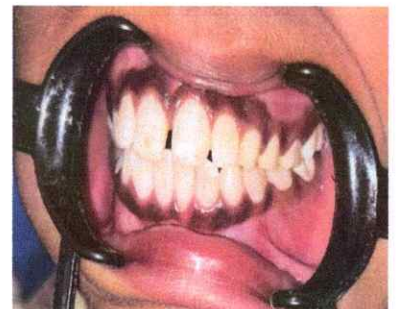

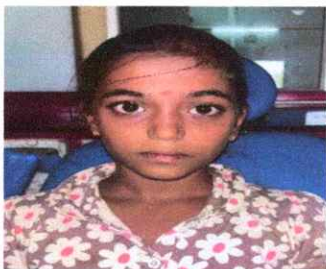

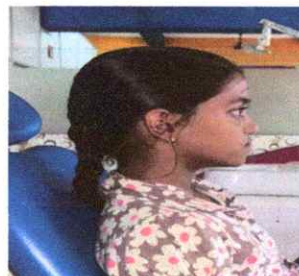

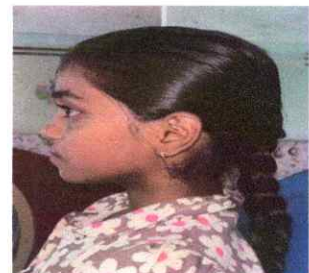

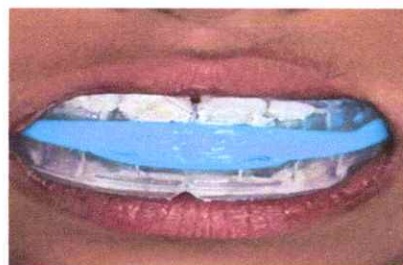

SPLINTING

Name - Rakesh

Op no - 2202625

Age - 13/m

Date - 8-05-26

Diagnosis – extrusion irt 21, 222211

Periapical cyst irt 22

Pre op



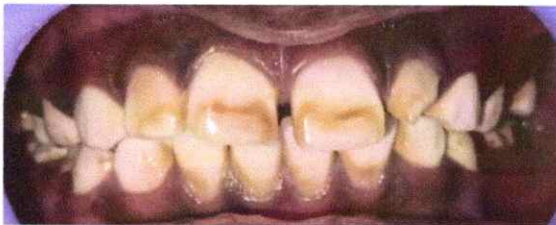

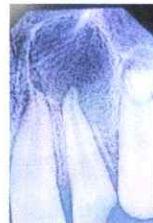

Splinting done



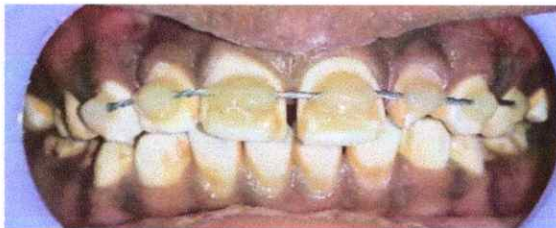

access opening done irt 21, 22



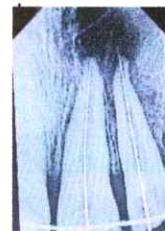

TALONS CUSP

Patient name : B.Yuvaraj

Age/sex : 14/M

Op number : 2200272

Diagnosis: Talons cusp irt 11&21

Treatment: Enameloplasty irt 11&21

Pre op talons cusp itr 11&21



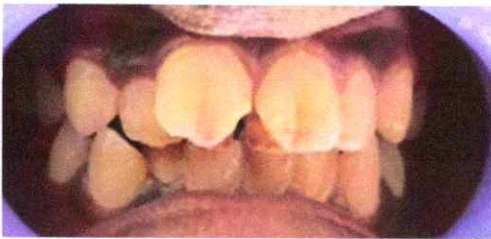

enameloplasty irt 11&21



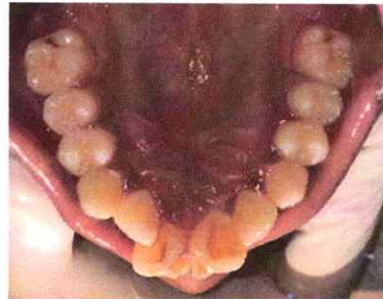

NSF application irt 11&21



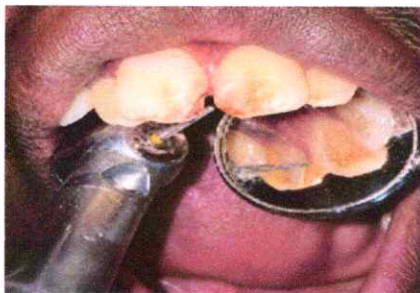

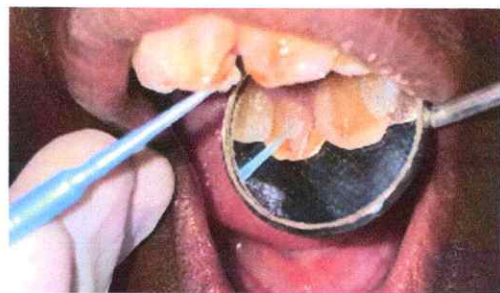

ALLOTRANSPLANT

Name – Nagavarshith

Age – 9 Years

Sex – Male

OP NO – 2208047

PRE OP



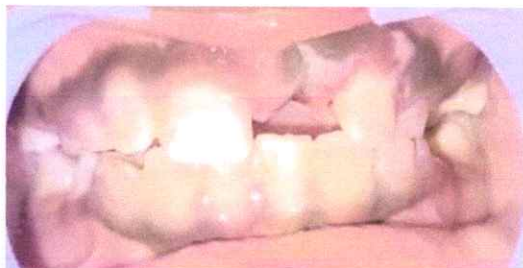

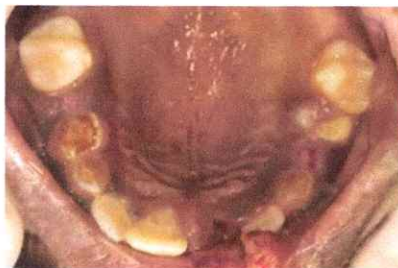

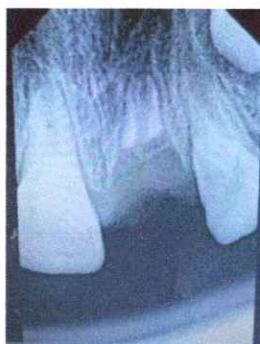

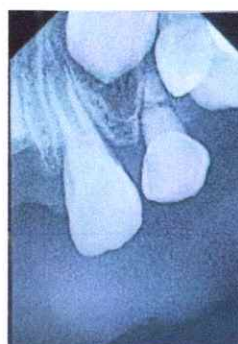

POST OP



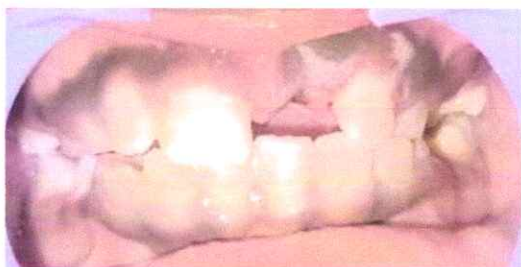

Extraction done irt 21, 63

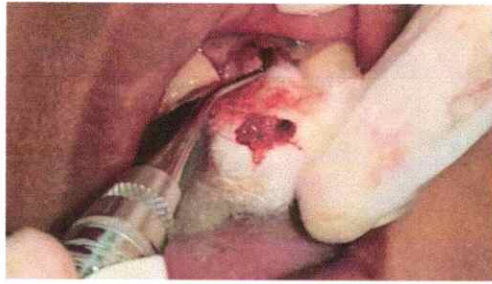

Debridement of the socket done and irrigated with antibiotic solution

Selection of the tooth is done that is to be allotransplanted and extraoral root canal treatment is done.



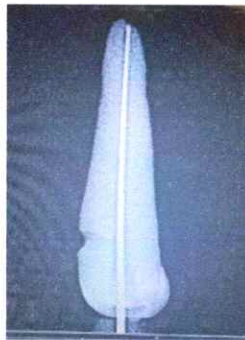

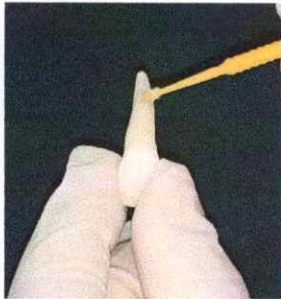

Nsf application done



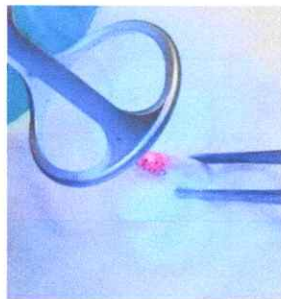

Co2 laser application done



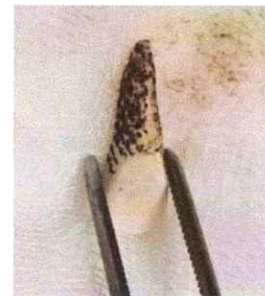

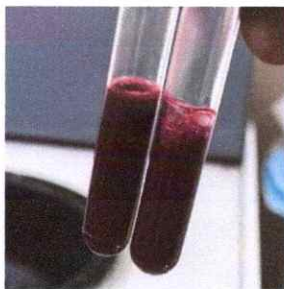

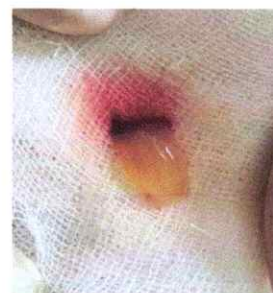

Blood sample collected from the patient and subjected to centrifuge for 8min with 1500rpm to obtain A – PRF.



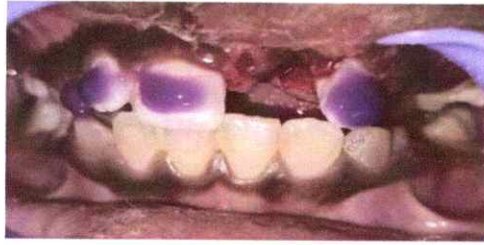

Etching and bonding agent application done irt 16 12 11 21 22 26



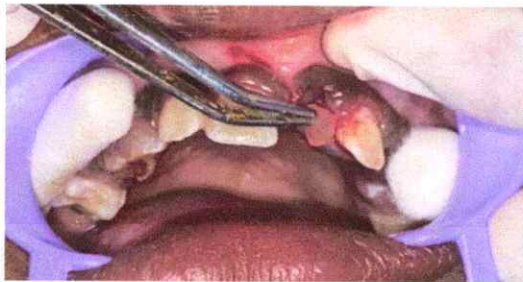

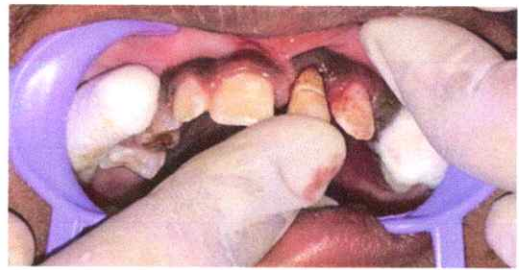

A – PRF obtained is placed into the socket and the tooth is transplanted irt 21



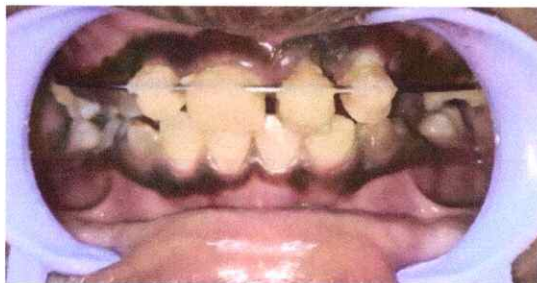

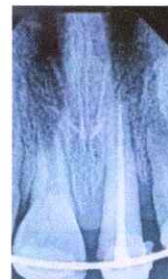

Splinting done

ALLOTRANSPLANT

Name – Rohith Sai

Age – 9 Years

Sex – Male

OP NO – 2202976

PRE OP



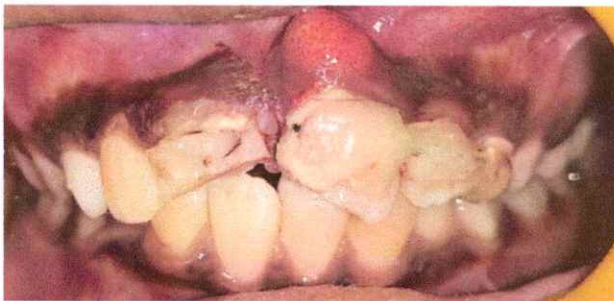

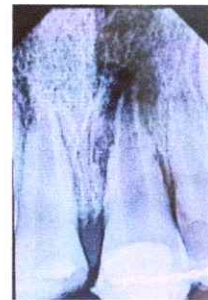

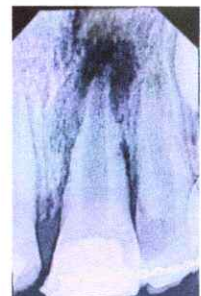

POST OP

Splint removal done irt 21 22 23 and composite was removed



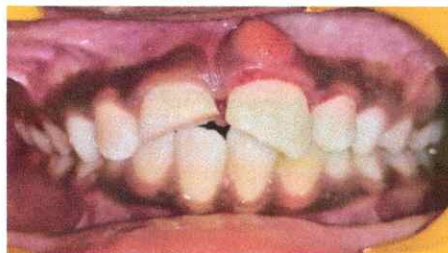

Extraction done irt 21



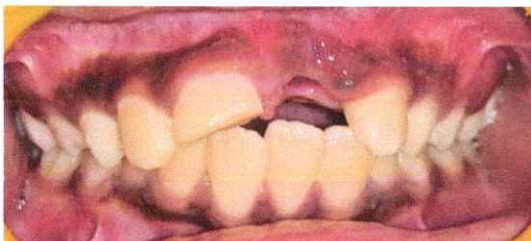

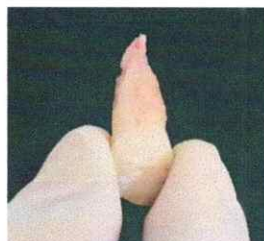

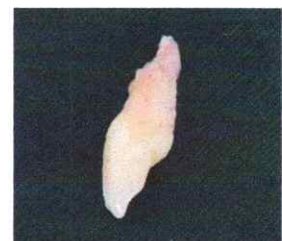

Debridement of the socket done and irrigated with antibiotic solution

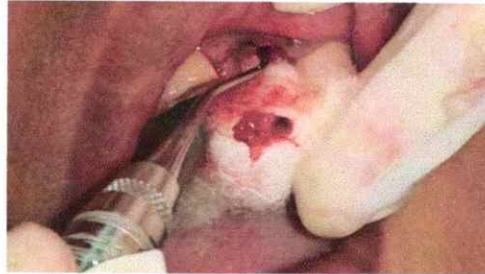

Selection of the tooth is done that is to be allotransplanted and extraoral root canal treatment is done.



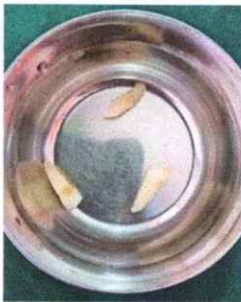

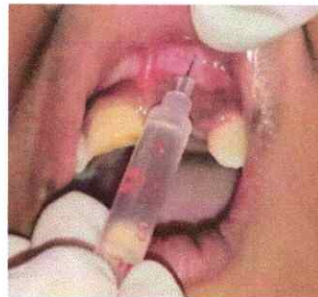

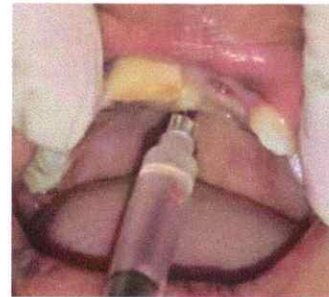

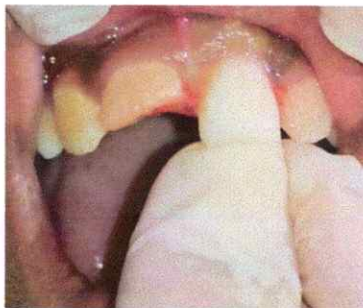

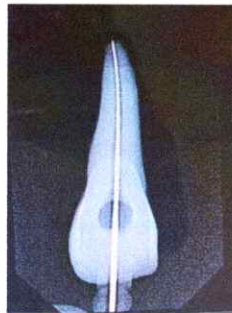

Nsf application done

co2 laser application done





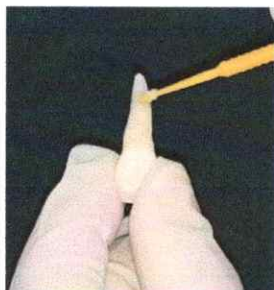

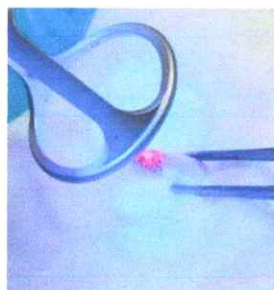

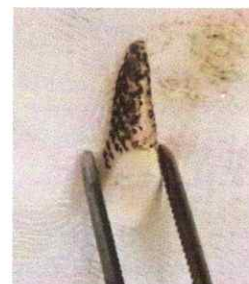

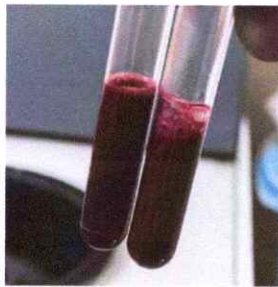

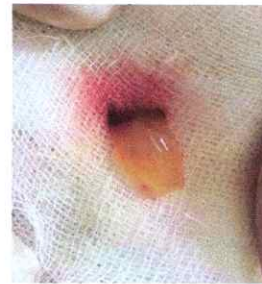

Blood sample collected from the patient and subjected to centrifuge for 8min with 1500rpm to obtain A – PRF.



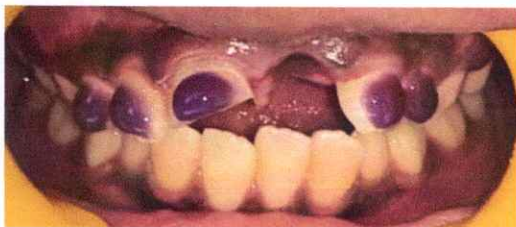

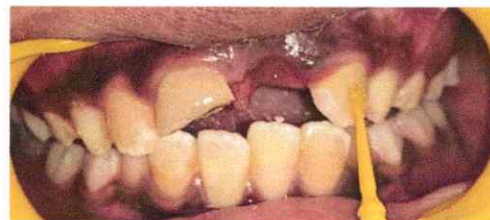

Etching and bonding agent application done irt 14 53 12 11 21 22 63 24



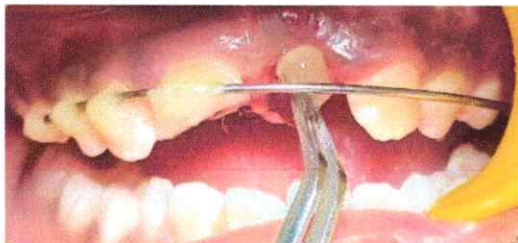

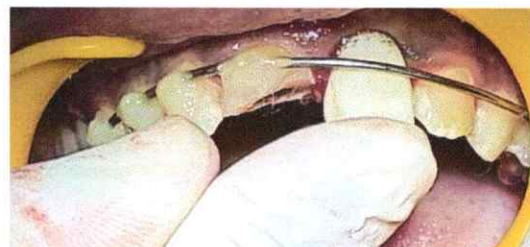

A – PRF obtained is placed into the socket and the tooth is transplanted irt 21



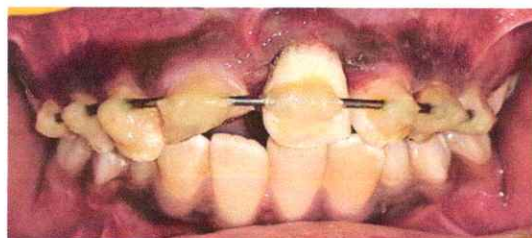

Splinting done

POST AND CORE

Name: S.Kishore

Age: 14/M

OP NO: 2154938

Treatment: Root Canal irt 46 followed by post and core

Date: 6-7-2026

Pre-operative pictures



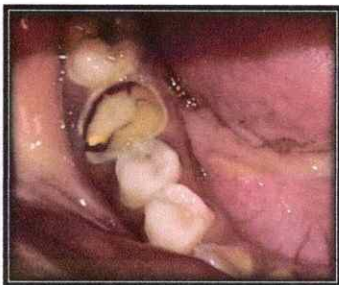

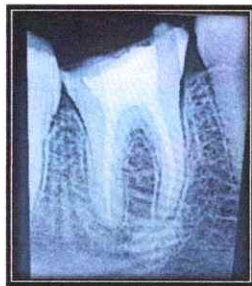

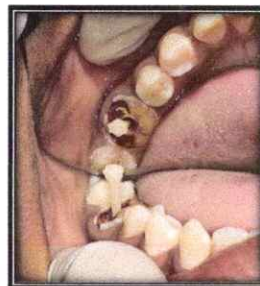

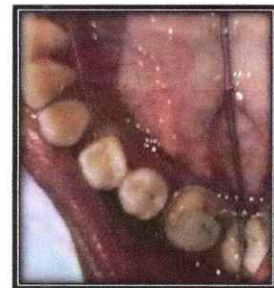

operative

post and core irt 46

post-



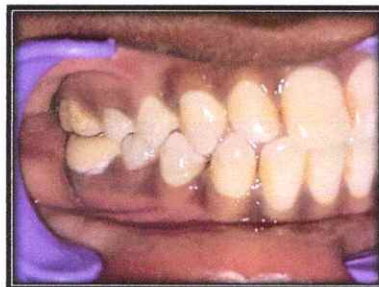

PERICOCRONITIS irt 46

PATIENT DETAILS:

OP NUMBER: 2206319

PATIENT NAME: Rithika

TREATMENT: Adv. Operculectomy irt 46

AGE / SEX: 6 years/ Female

DIAGNOSIS: Pericoronitis irt 46



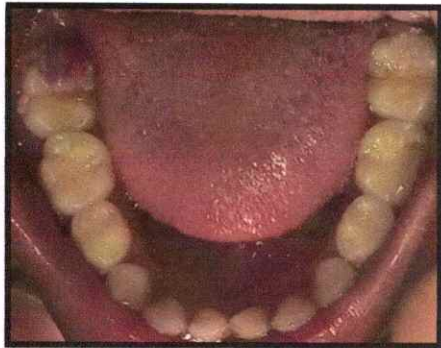

Pre-op



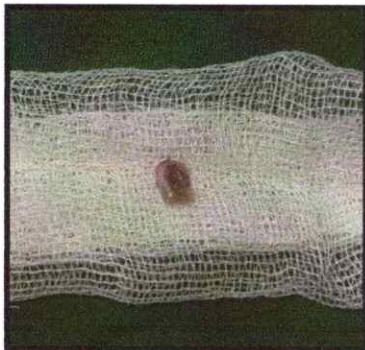

Excised tissue



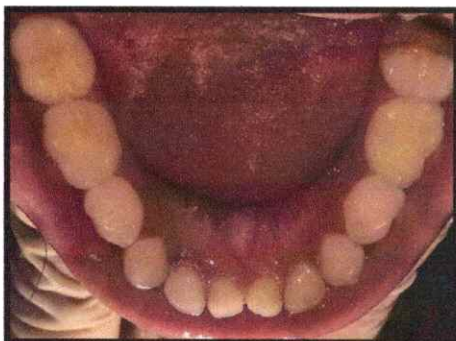

Post-op

MESIODENS IRT 11 & 21

Patients name: Lokesh

Age/sex: 11/M

Op number: 2200690

Treatment done: Extraction of mesiodens irt 11 & 21

Pre op



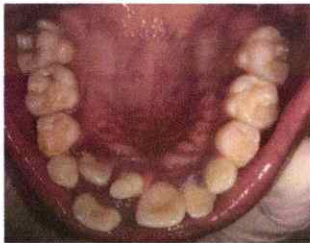

Post-op



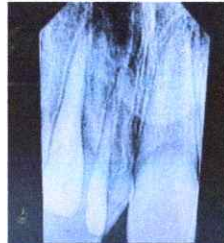

Post-op



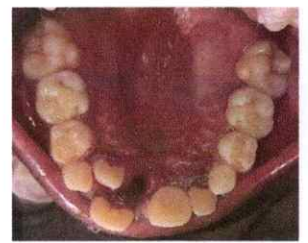

JUNE

SUPERNUMERARY TEETH

Date: 16-07-26

Patient name : Gagan

Age/sex : 14/M

Op number : 2217648

Diagnosis: supernumery teeth

Treatment: surgical extraction

Preop OPG



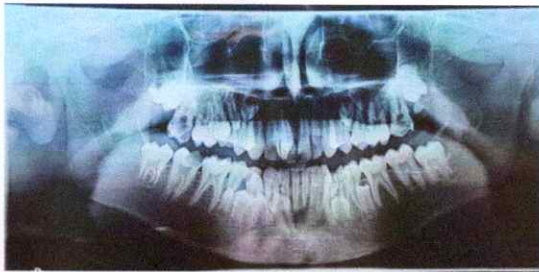

maxillary right quadrant



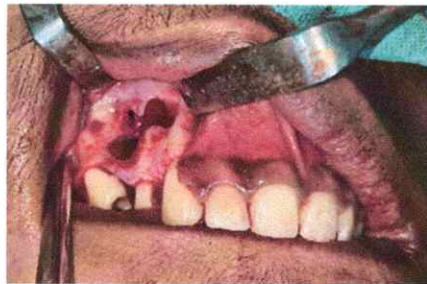

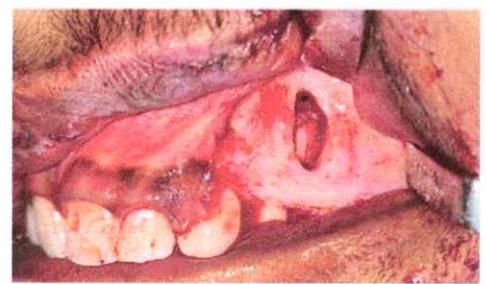

surgical window for

maxillary left quadrant



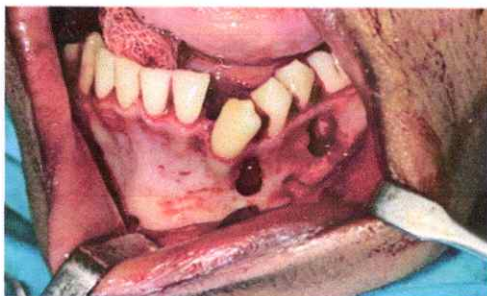

mandibular right quadrant



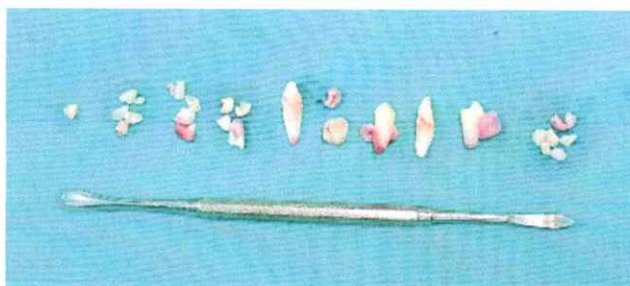

extracted teeth

BIOLOGICAL POST AND CORE PLACEMENT IRT 21

Name : chaitesh

Age /sex : 14/f

OP.NO: 2209936

Diagnosis: clinically missing irt 11

Treatment done : insion irt 11 done

PRE OP PHOTOGRAPH



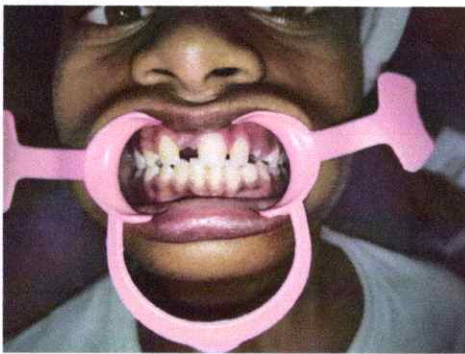

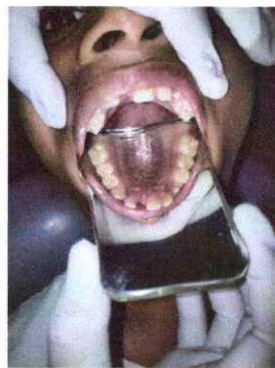

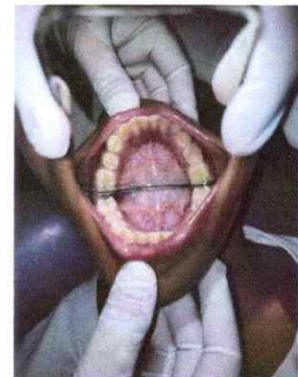

Surgical procedure



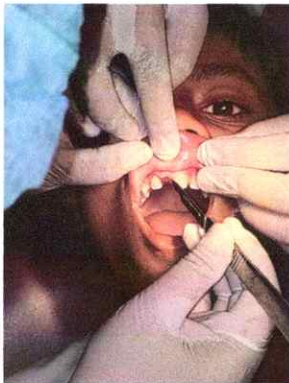

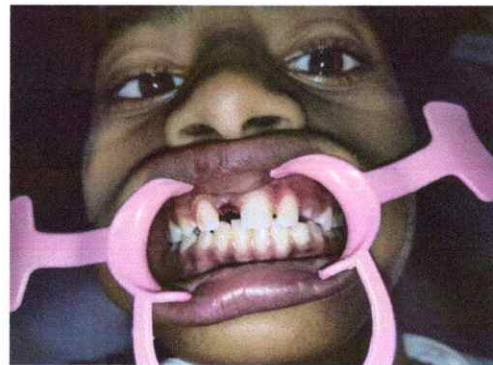

MYOBRACE

Patient name:lasritha

Age:8 years

Sex: female

Op number:2210687

Pre operative:

04-06-2026



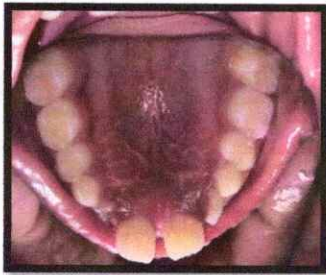

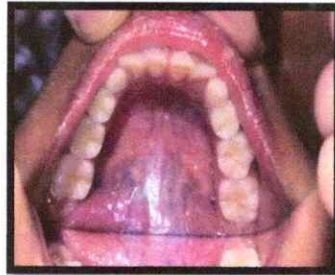

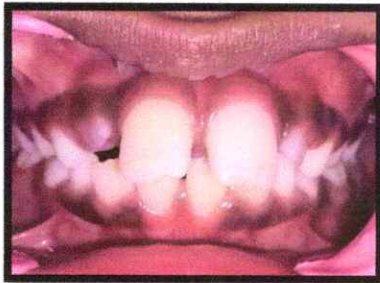

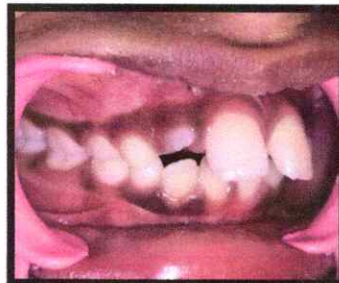

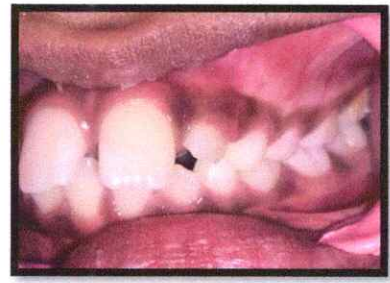

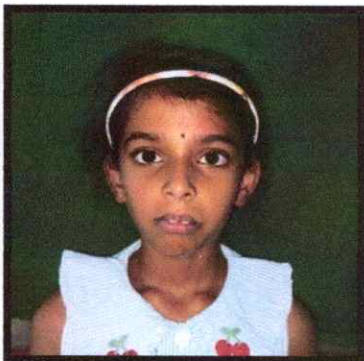

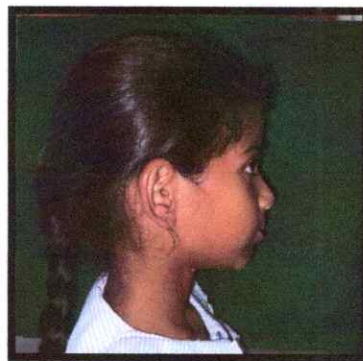

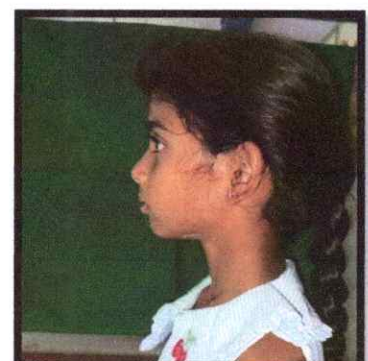

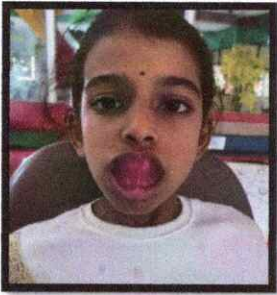

13-06-2026

10-07-2026



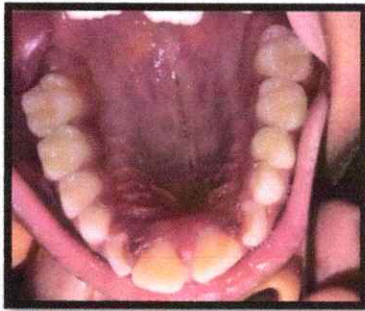

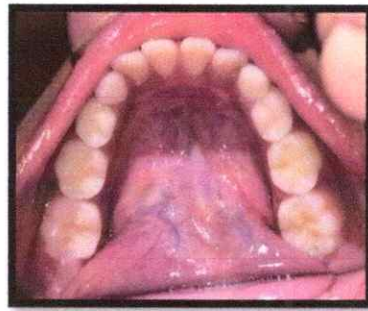

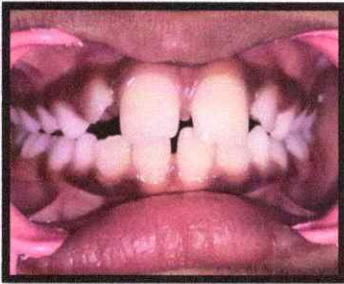

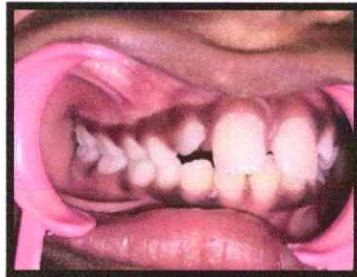

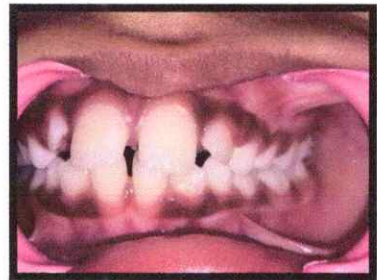

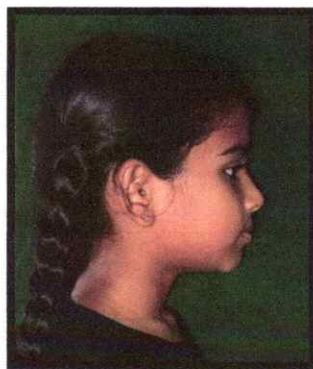

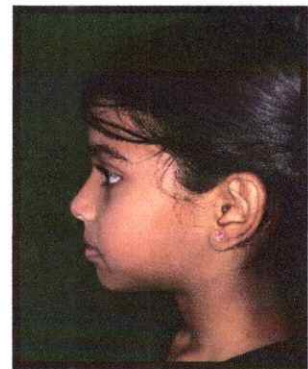

IMPROVEMENT OF FACIAL PROFILE AFTER 27 DAYS FOLLOW



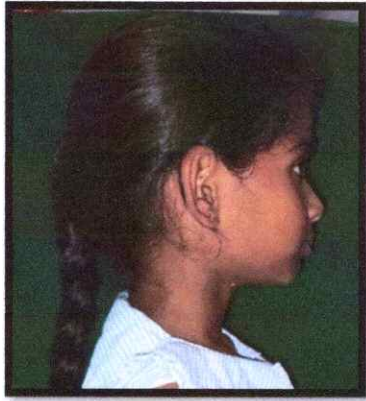

REMOVABLE PARTIAL DENTURE

Name: Dhanush

Age: 7/M

OP NO:

Treatment: advised extraction irt 84,85 and 75 followed by removable partial denture

Pre-operative



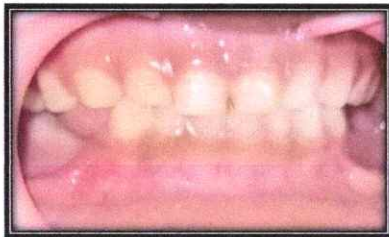

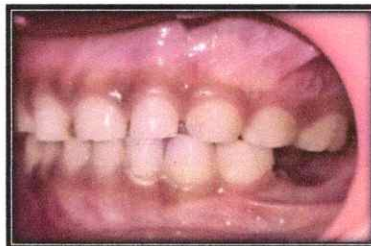

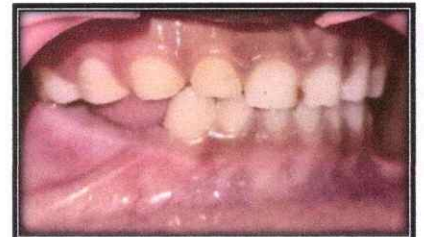

Post-operative



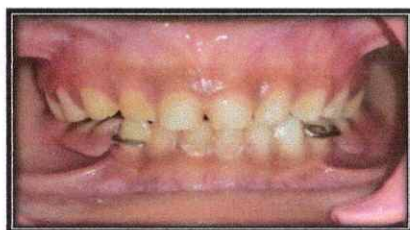

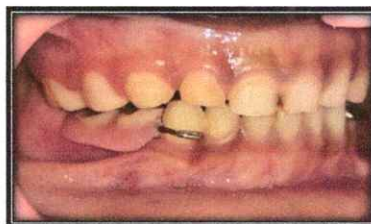

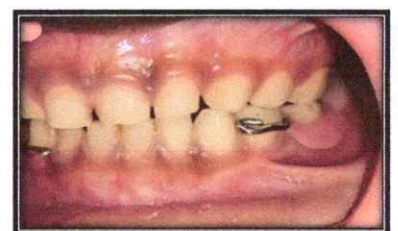

BETA – THALASSAMIA

Name: Venkat rao

Age: 12/M

OP NO: 2102132

Treatment: SDF irt 26,37,47,46,47 , GIC irt 16,27,37,36,35,46,47,45

Pre-operative



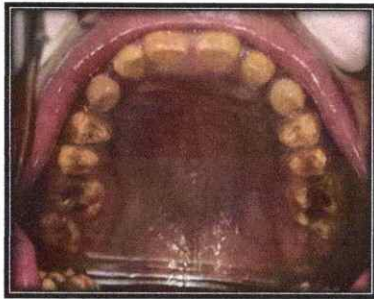

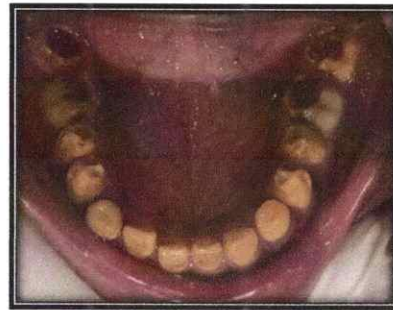

Post-operative



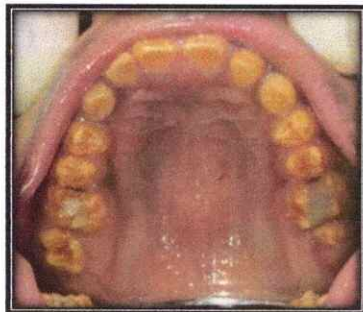

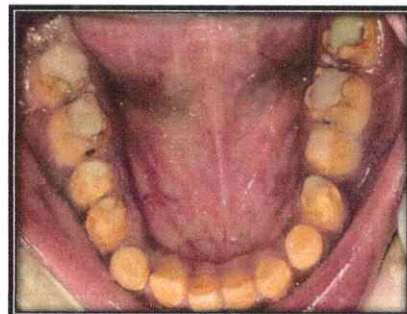

APEXIFICATION IRT 11 & 21

Patient name: Rushikesh

Age/Sex: 10/M

OP number: 2205845

Treatment done: Apexification irt 11 & 21

Pre-op



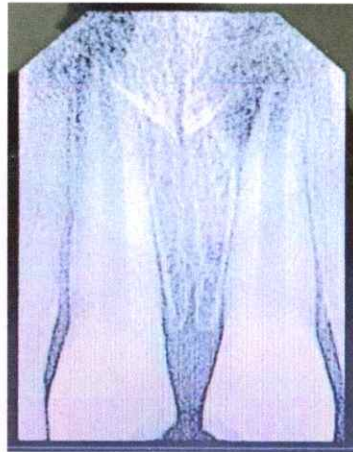

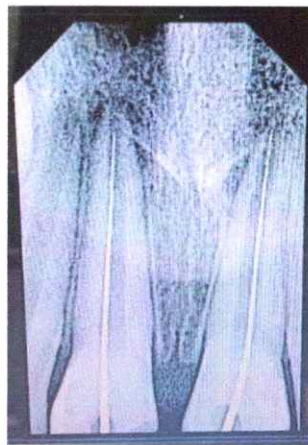

Post-op



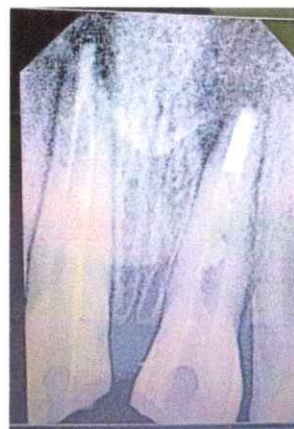

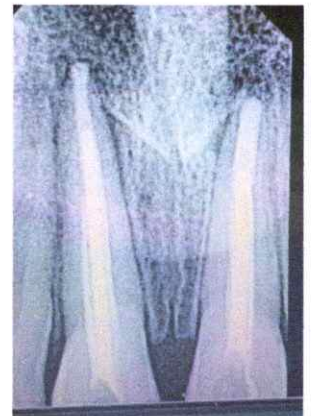

3D SPACE MAINTAINER

Name: Renesh arya

Age: 5/M

OP NO: 2210712

Treatment: 3D space maintainer irt 74



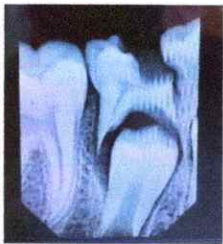

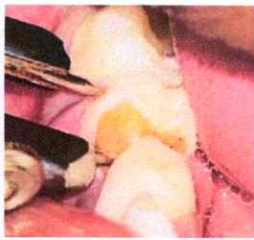

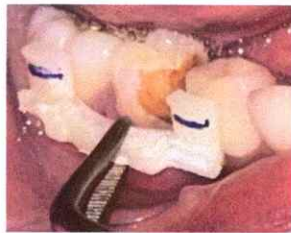

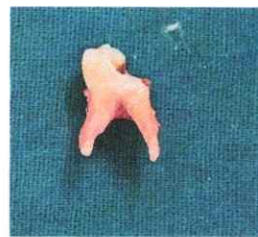

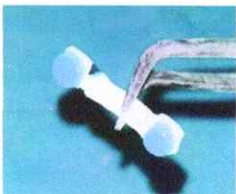

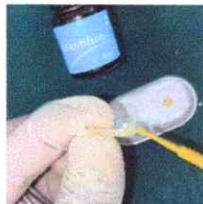

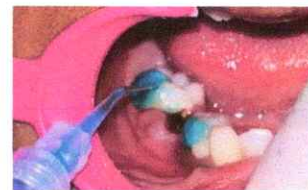

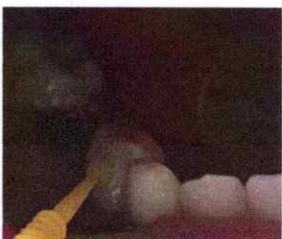

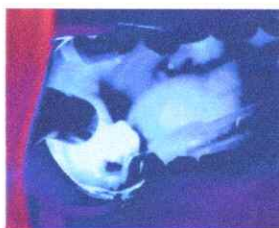

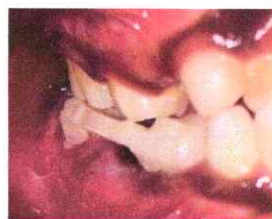

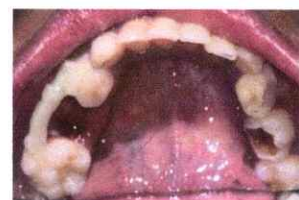

JULY

POST AND CORE AND RESIN CROWNS

Name –P. Triveni

Age – 4 years

Sex – female

Op.no – 2203710

Diagnosis – chronic irreversible pulpitis irt 51,52,61,62

Treatment plan – advised pulpectomy irt 51,52,61,62 followed by post and core and resin crowns.



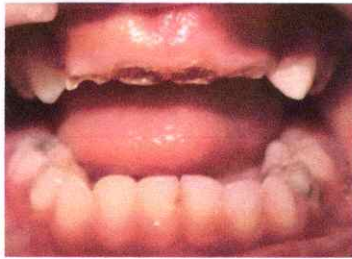

Preop image



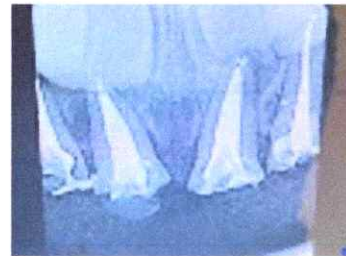

pulpectomy irt 51,52,61,62



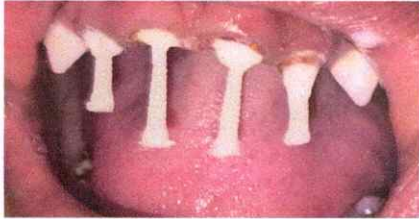

post placement



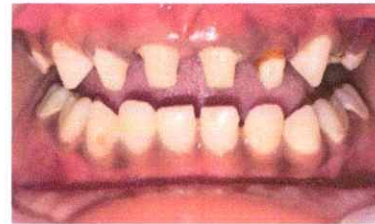

composite build up



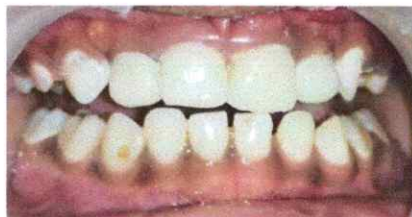

Resin crown cementation

MUCOCELE

Name : joy smyra

Age /sex : 13/female

OP.NO: 2216185

Diagnosis: mucocle

Treatment done : excision done.



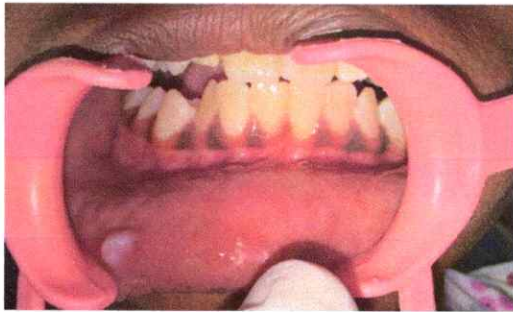

Pre op photograph



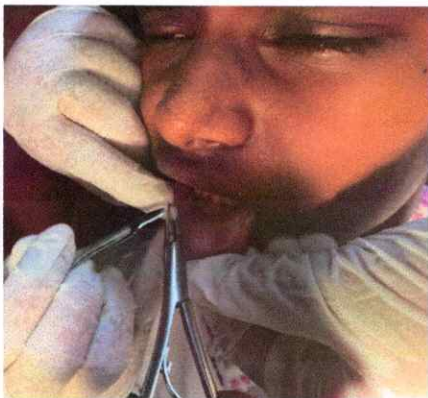

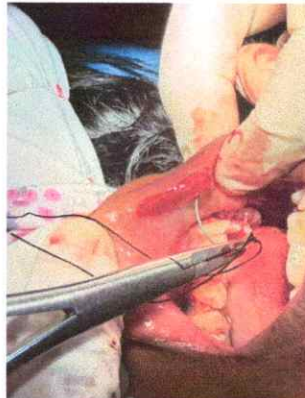

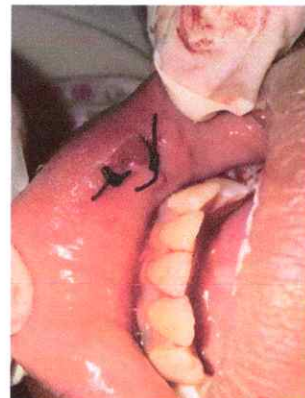

Surgical procedure

MYOBRACE

Patient name: k. Josnika

Age: 11 years

Sex: female

Op number:2221410

08-07-2026

PRE OP:



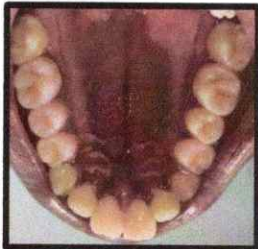

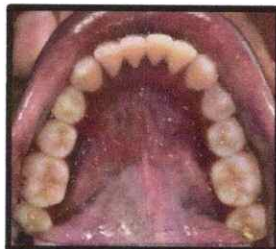

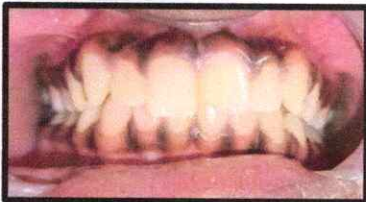

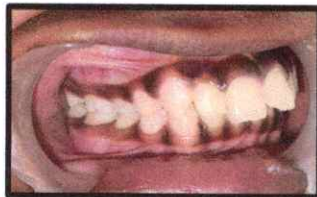

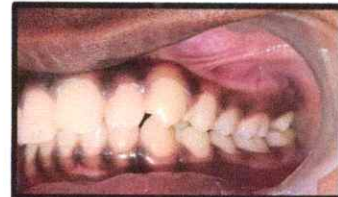

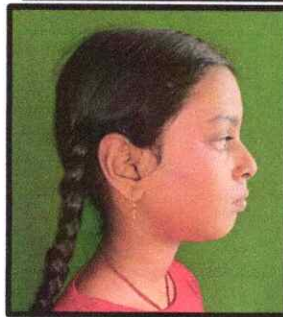

18-07-2026



MUCOCELE – LASER EXCISION

Op number -2217675

name devansh

Age – 10/m

date 20-07-2026



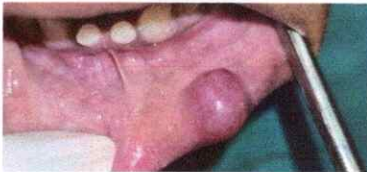

PRE OP VIEW
SIZE OF LESION



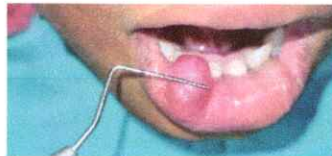

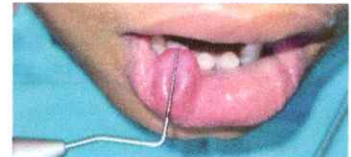

MEASURING THE



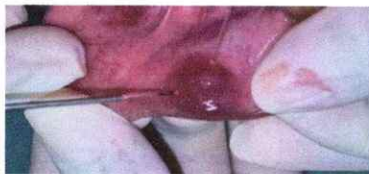

LASER ASSISTED EXCISION OF LESION
MUCOCELE SPECIMEN



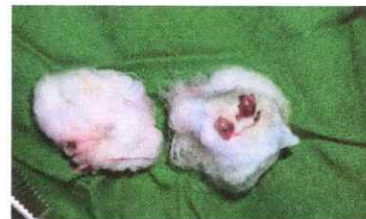

EXCISED



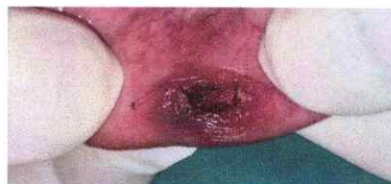

IMMEDIATE POST OP SURGICAL SITE



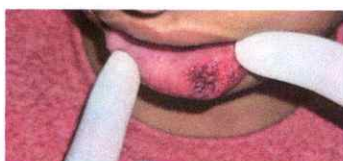

AFTER PLACING SUTURES



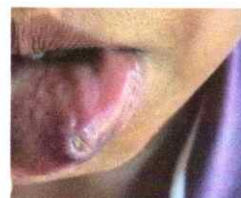

HEALING OF SURGICAL SITE

APEXOGENESIS irt 21

Patient details:

Op number: 2228010

age / sex: 11 years/ male

Patient name: deepak kumar diagnosis: ellis class – iii in young permanent tooth irt 21

Treatment: adv. Apexogenesis irt 21



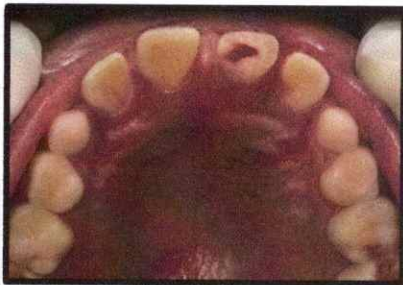

**Pre-op clinical photograph
photograph**



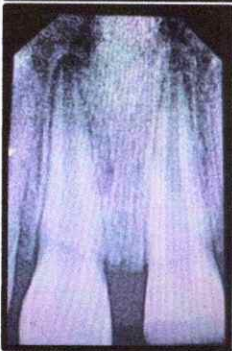

Pre-op radiograph



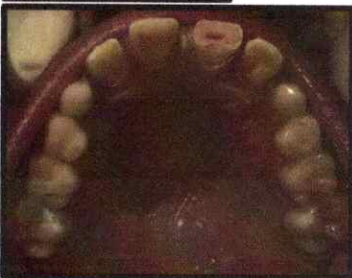

**Clinical photograph after
controlling bleeding**



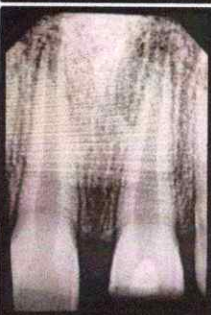

**Post-op after MTA
placement**

NIGHT GUARD – BRUXISM

Op number 2227881

Name – aryan subhash

Age -7/m

Date 31-7-2026



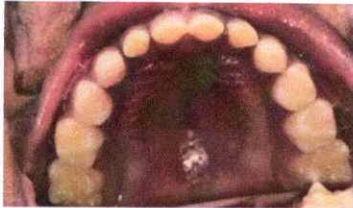

PRE OP MAXILLA



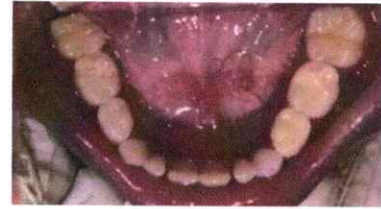

PRE OP MANDIBLE

NIGHT GUARD INSERTION IRT MANDIBLE



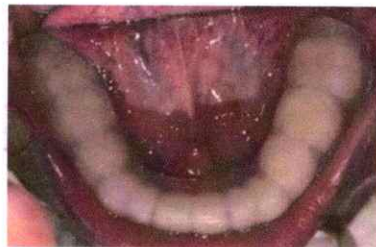

*In HOD
Panwar*

**Dept. of Pedodontics &
Preventive Dentistry
Mamata Dental College, Khamman.**