

DEPARTMENT OF PROSTHODONTICS

SPECIALCASES

JANUARY, 2026

IMPLANT CASE

DATE: 08/01/2026

PATIENTNAME–MANJULA

AGE/SEX-53/F

OPNO-2164930

TREATMENTDONE-IMPLANT PLACEMENT I.R.T35364647



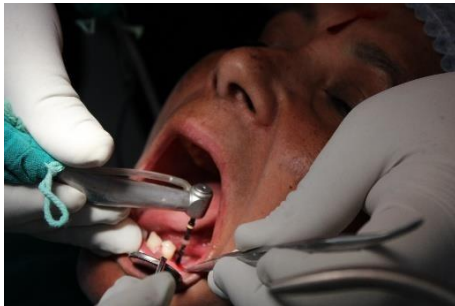

SEQUENTIAL DRILL OF IMPLANT



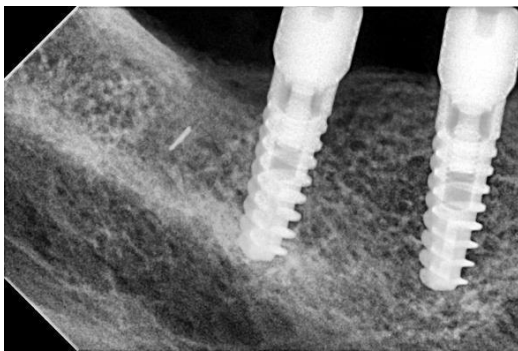

IMPLANT PLACEMENT IRT 35, 36



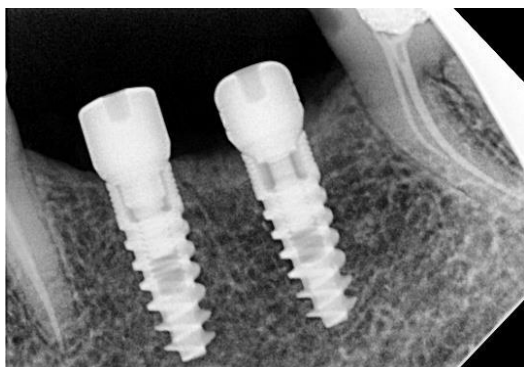

IMPLANT PLACEMENT IRT 45,46

DATE:09/01/2026

PATIENTNAME:BHADRAMMA

OP no:2178117

AGE/SEX:45years/FEMAL

TREATMENT:Full mouth Implant



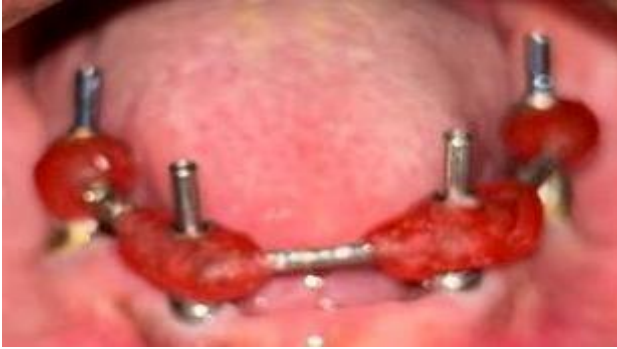

Verification jig try-in.



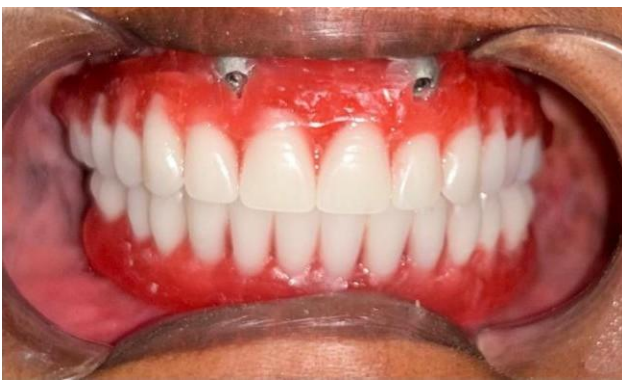

Full-arch implant prosthesis try-in.



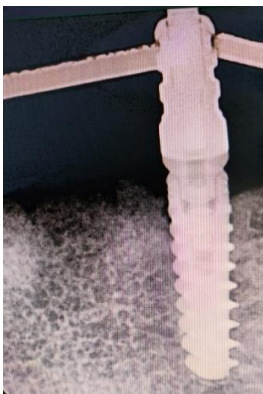

Implant fixture placement.



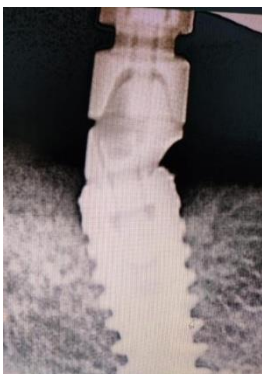

Post-implant placement.

FULL MOUTH IMPLANT CASE

DATE: 17/01/2026

PATIENTNAME-LAXMI

AGE/SEX-54M

OPNO-2089947

TREATMENT DONE – FULL MOUTH IMPLANT PROSTHESIS



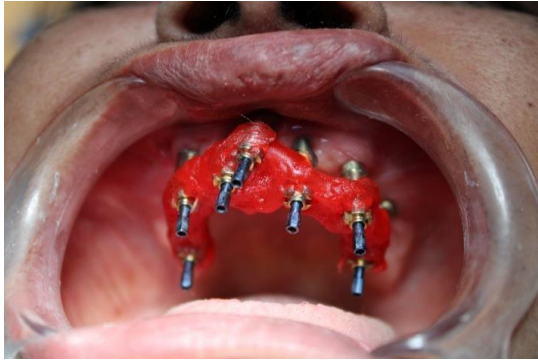

IMPLANT PLACEMENT IRT
MAXILLARY ARCH



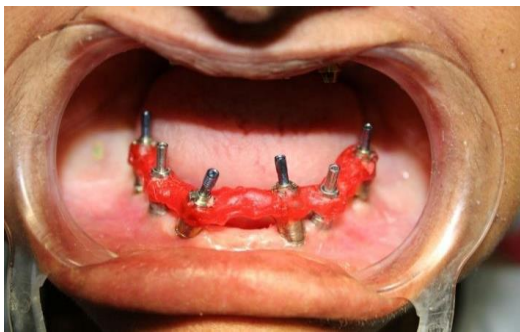

IMPLANT PLACEMENT IRT
MANDIBULAR ARCH



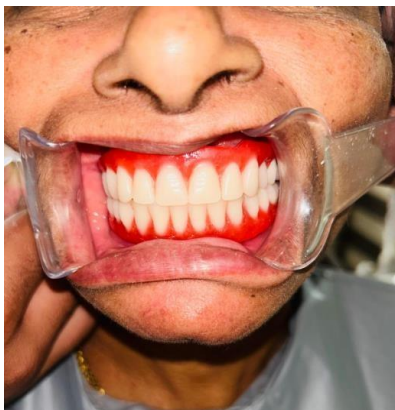

WAX TRIAL OF FULL MOUTH
IMPLANT PROSTHESIS

DATE:27/01/26

PATIENT NAME-M.SOMAIAH

AGE/SEX-65/M

OPNO-2110468

**TREATMENT DONE – COMPLETE DENTURE I.R.T MANDIBULAR ARCH AND TOOTH
RETAINED OVER DENTURE I.R.T MAXILLARY ARCH**



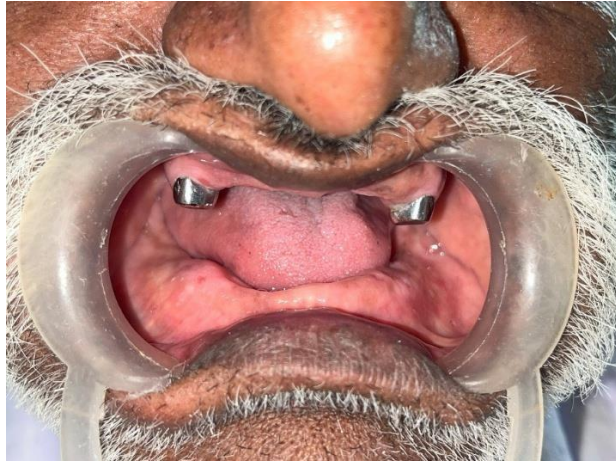

**METAL COPINGS ON THE RETAINED
TEETH**



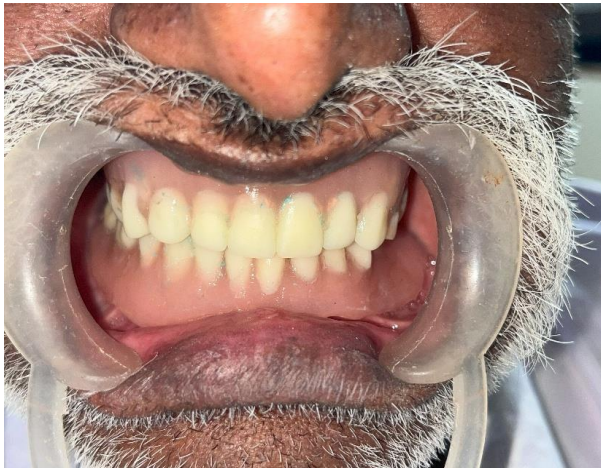

**FINAL INSERTION OF THE OVER
DENTURE**

Date:30/01/26

NAME: SUGUNAMA

AGE/SEX:60/F

OP NO:2119398

TREATMENT:COMPLETE DENTURE WITH CHEEK PLUMPERS



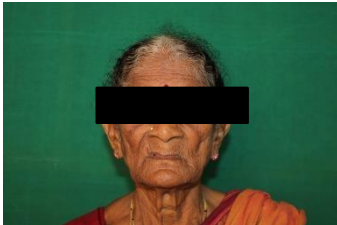

PREOPERATIVE VIEW OF PATIENT



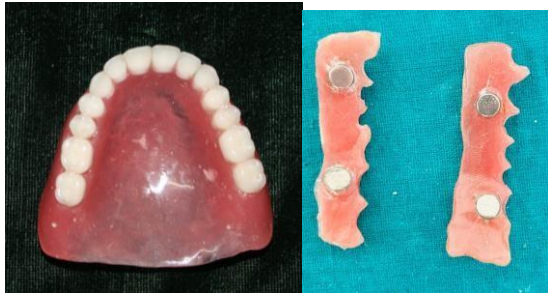

MAXILLARY DENTURE AND MAGNETS ATTACHED



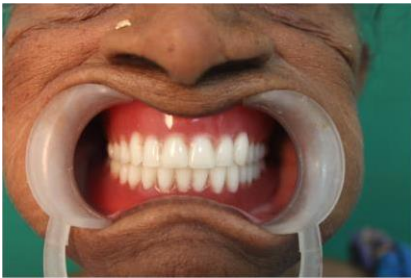

INSERTION



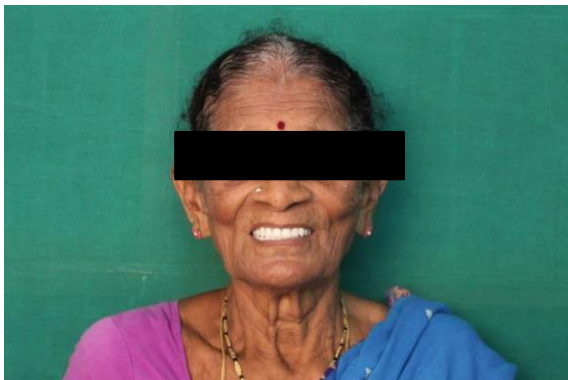

POSTOPERATIVE VIEW OF PATIENT

FEBRUARY 2026

DATE:4/2/26

PATIENTNAME: Nagamani

OPNO:2178934

AGE/SEX:60Years/ FEMALE

TREATMENT:Full mouth rehabilitation



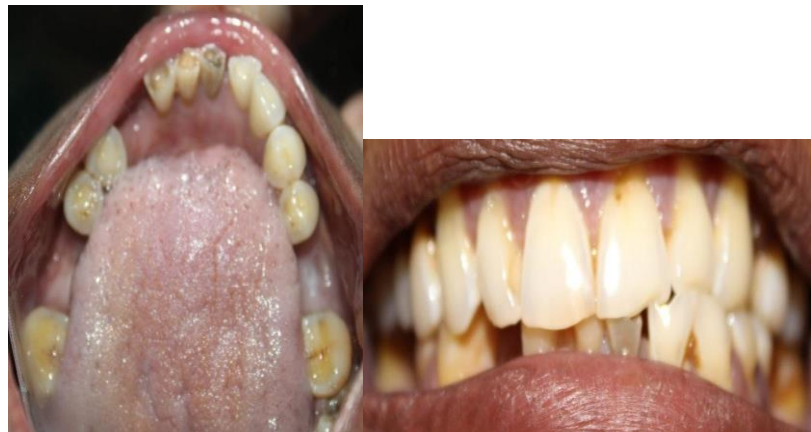

PREOPERATIVE INTRAORAL
ANALYSIS

DATE:4/2/26

NAME:P.NARASIMHARAO

AGE/SEX: 55/M

OPNO:2189601

TREATMENT:FULL MOUTH REHABILITATION



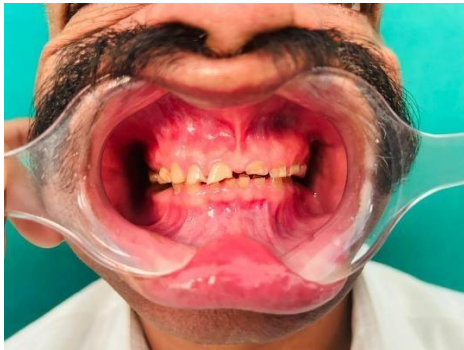

PREOPERATIVE VIEW OF ORAL CAVITY



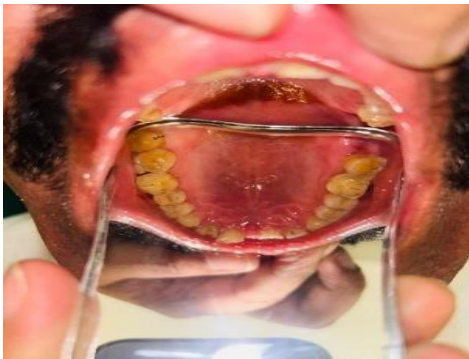

PREOPERATIVE VIEW OF MAXILLARY ARCH



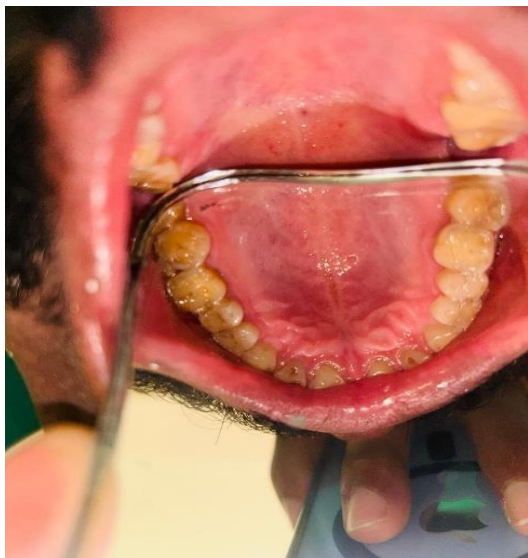

INTRAORAL ANYLISIS OF MAXILLARY ARCH

DATE:5/2/26

PATIENT NAME: Ramadevi

AGE/SEX:54yrs/female

OP NO: 2113484

TREATMENT:Neutralzone



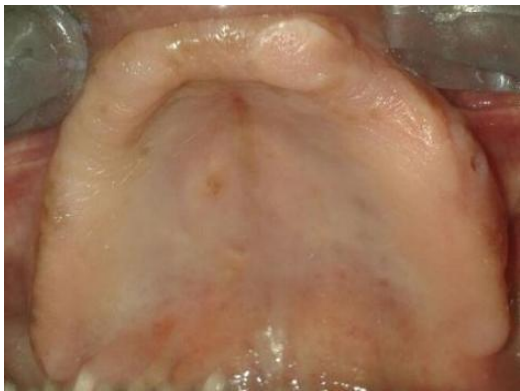

MAXILLARY RIDGE



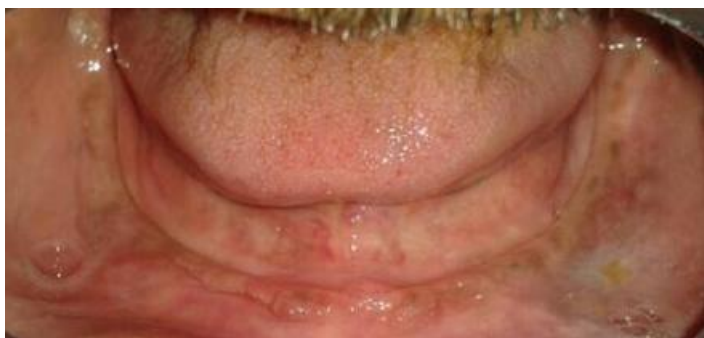

MANDIBULAR RIDGE



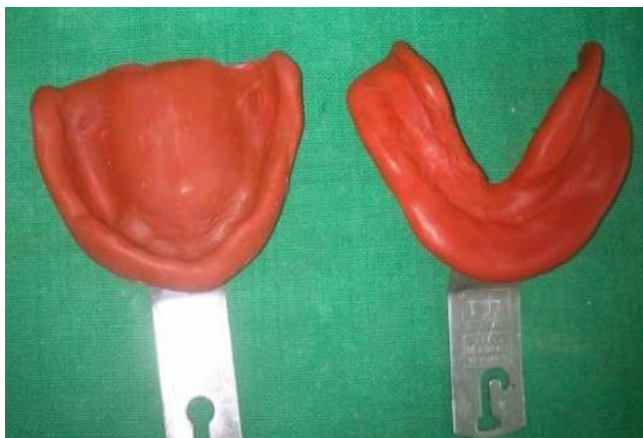

PRELIMINARY IMPRESSIONS

DATE:10/2/26

PATIENTNAME-SATHAIAH

AGE/SEX-66/M

OPNO-2025884

TREATMENTDONE – COMPLETE DENTURE FABRICATION IRT MAXILLARY AND MANDIBULAR ARCHES IN NEUTRAL ZONE TECHNIQUE



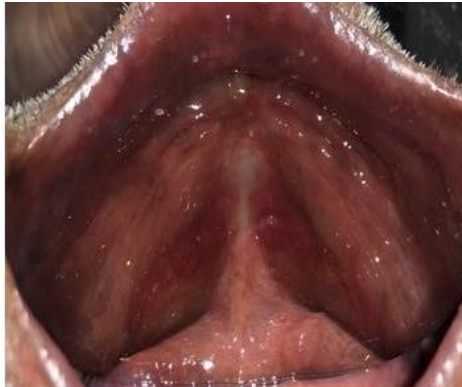

PREOPERATIVE VIEW OF MANDIBLE



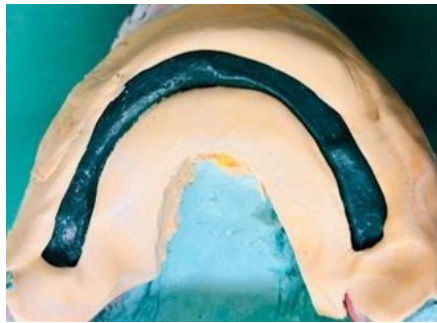

OCCLUSAL INDEXING RIM



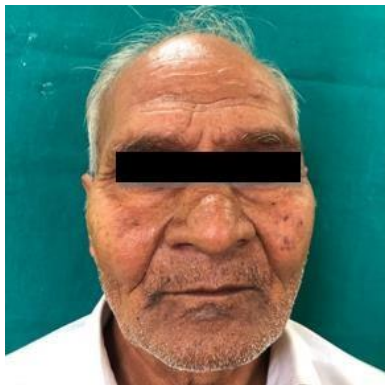

POST OPERATIVE VIEW AFTER FINAL INSERTION

DATE:13/2/26

NAME:USHARANI

OPNO:21207080

AGE/SEX: 56/F

TREATMENT :COMPLETE DENTURE



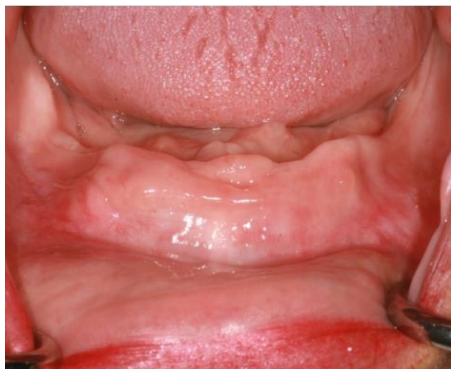

PREOPERATIVE VIEW OF MANDIBLE



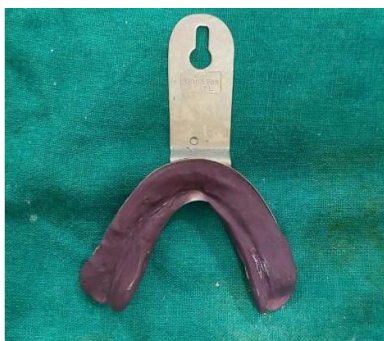

PRELIMINARY IMPRESSIONS



ARTICULATION OF RECORDED RIMS



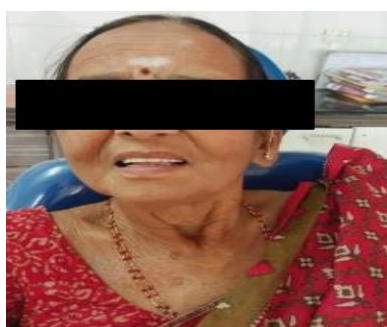

POSTOPERATIVE VIEW OF PATIENT

DATE: 14/2/26

AGE/SEX:45/F

NAME: ANANTHALAXMI

OP NO. : 2134564

TREATMENTPLAN:CEMENT RETAINED IMPLANT PROSTHESIS I.R.T 36,37,46,47



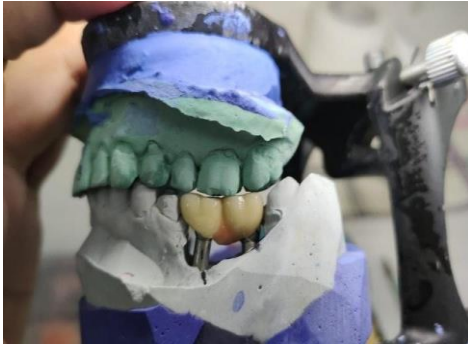

**Plaster index of an implant-supported prosthesis
I.R.T 36,37**





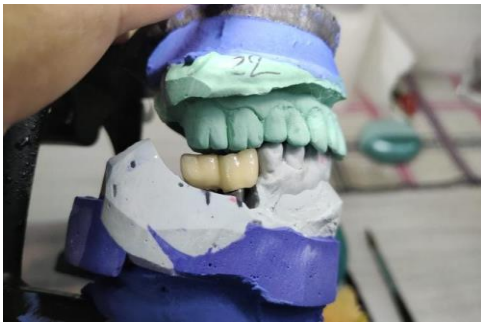

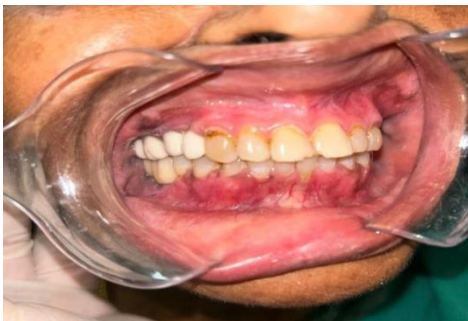

IMPLANTS I.R.T 46,47



**Plaster index of an implant-supported
prosthesis I.R.T 46,47**

POSTOPERATIVE VIEW OF PATIENT

DATE:25/2/26

PATIENTNAME: SUGUNAMA

AGE/SEX: 55/F

OP NO: 2192301

TREATMENT DONE: COMPLETE DENTURE REHABILITATION IN NEUTRAL ZONE TECHNIQUE



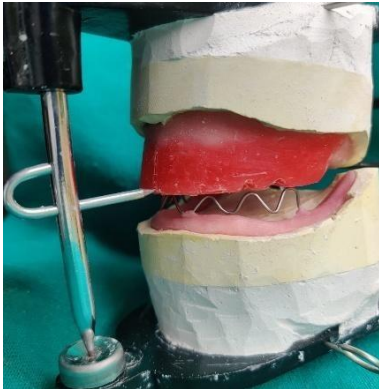

WIRE REINFORCEMENT
ADAPTED ON THE MASTER
CAST



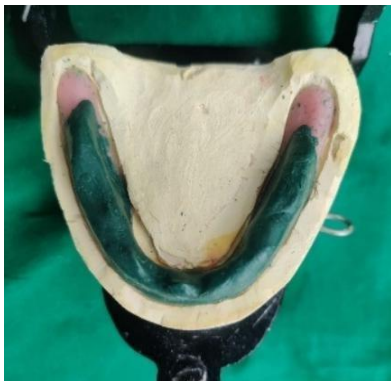

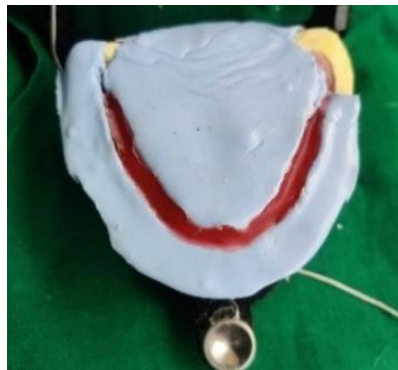

OCCLUSAL INDEXING RIMS



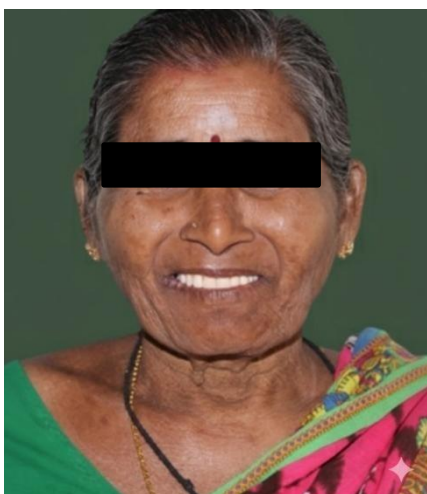

POST OPERATIVE VIEW OF THE
PATIENT

DATE:28/2/26

PATIENT NAME: A. MURALI

AGE/SEX: 60/M

OPNO:2183675

TREATMENT DONE: DEFINITIVE OBTURATOR WITH CPD



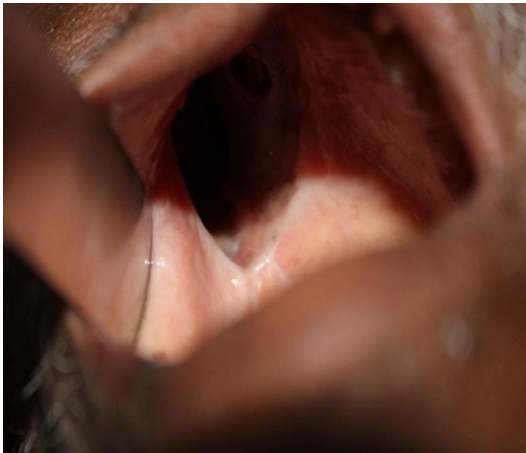

PRE OPERATIVE VIEW OF THE
PATIENT



BITE REGISTRATION

DATE: 28/2/26

PATIENTNAME:B.RAJU

AGE/SEX: 35/M

OPNO:2183700

TREATMENT DONE: SMILE DESIGNING



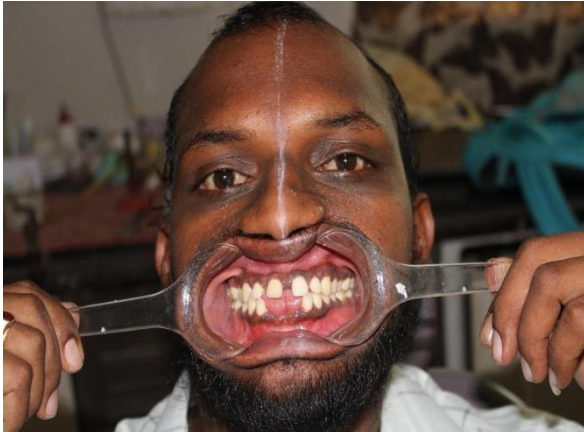

PRE OPERATIVE VIEW OF THE
PATIENT



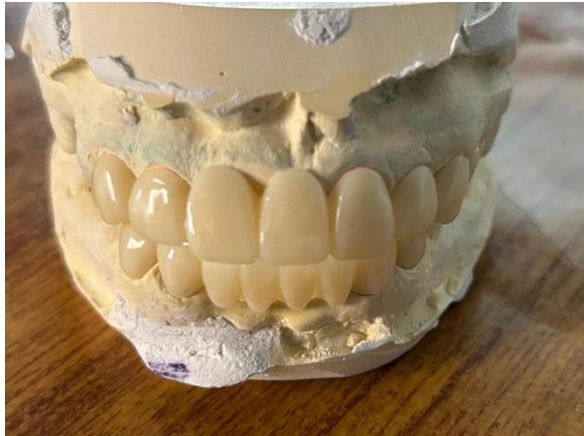

ZIRCONIA CROWNS IRT 13-23 AND
33-43

MARCH, 2026

Date:2/3/26

PATIENTNAME:B. RAMBABU

AGE/ SEX: 40/M

OPNO:2184112

TREATMENT DONE: FULL MOUTH REHABILITATION



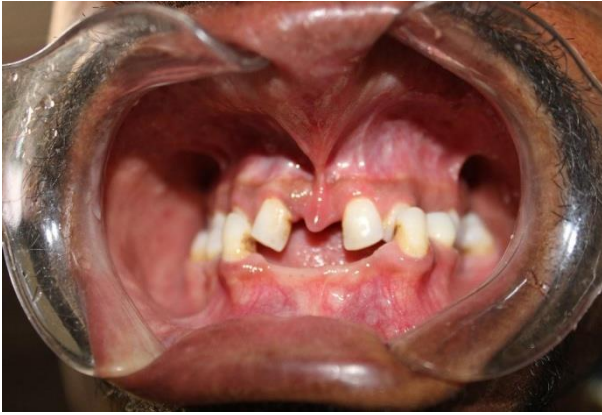

PRE OPERATIVE VIEW OF THE
PATIENT



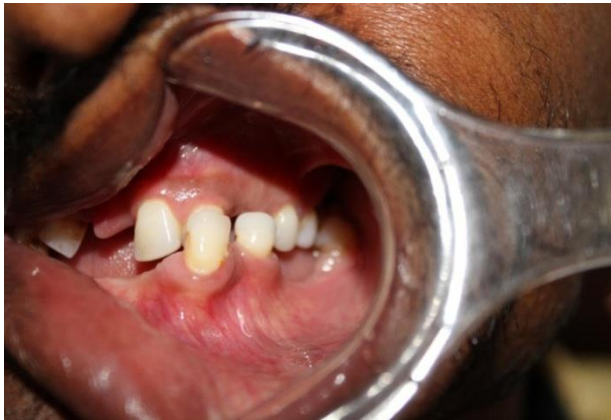

PRE OPERATIVE LEFT SIDE VIEW
OF THE PATIENT

DATE:4/3/26

PATIENTNAME: VENKATESHWARLU

AGE/SEX:53/M

OPNO:219230

TREATMENT: FULL MOUTH REHABILITATION



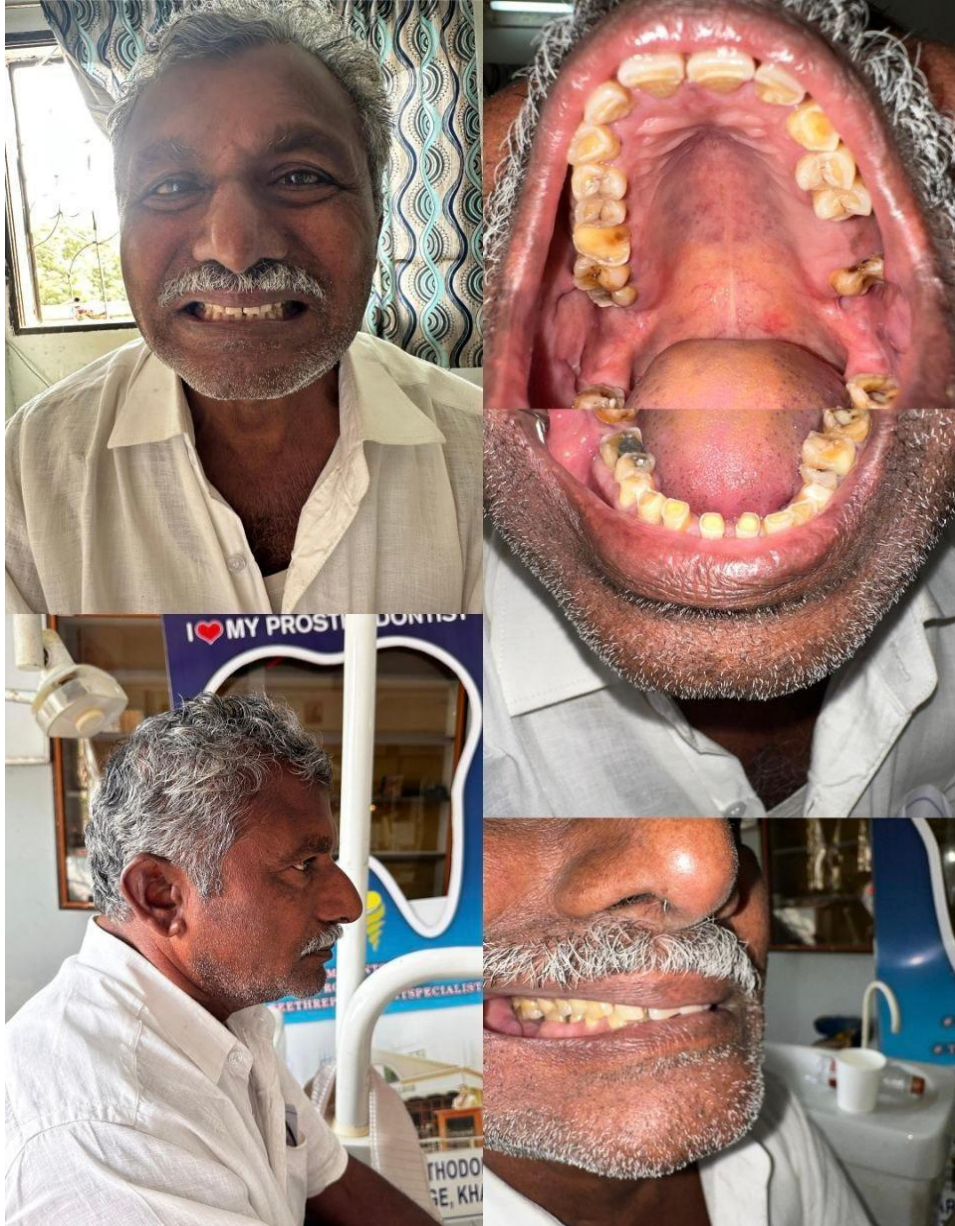

PREOPERATIVE VIEW OF
PATIENT

DATE:17/3/26

PATIENTNAME: SK.Begum

OPNO: 2164871

AGE/ SEX:40 Years/ F

TREATMENT:CAST PARTIAL DENTURE



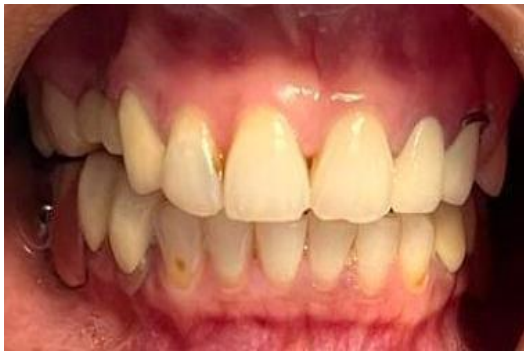

INTRAORAL VIEW OF PATIENT



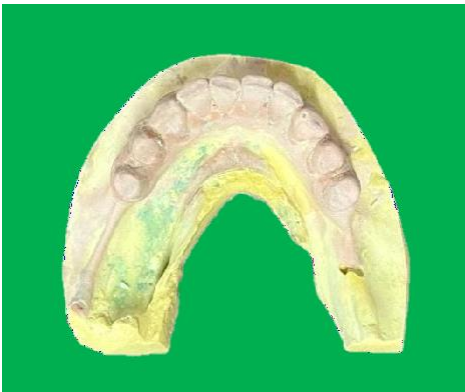

STONE MODEL SHOWING EDENTULOUS SPACES



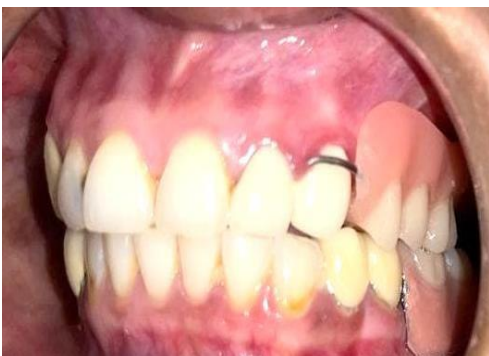

POSTOPERATIVE VIEW

APRIL

DATE:12/4/26

Name:V.Sai

AGE/SEX: 31/M

OPno. : 2561278

Treatmentplan:Veneers i.r.t11,12,13,21,22,23



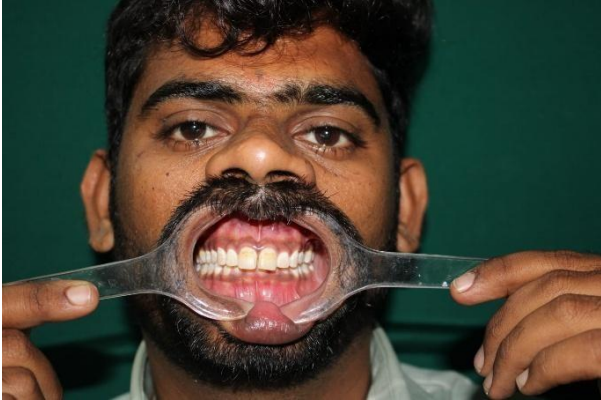

PREOPERATIVE VIEW OF PATIENT



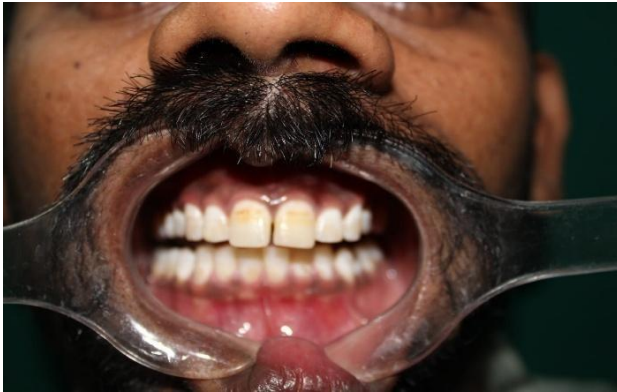

PREOPERATIVE VIEW OF PATIENT



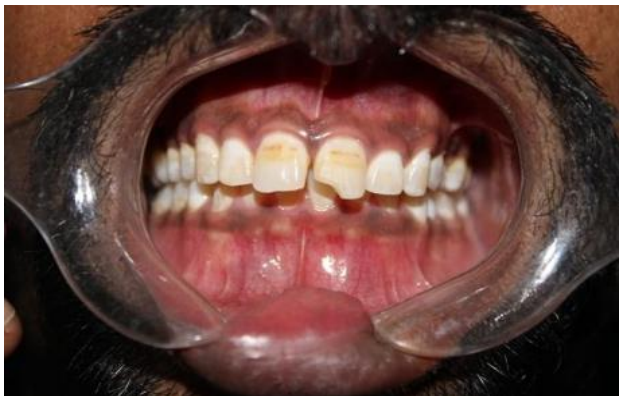

PREOPERATIVE VIEW OF ORAL CAVITY

DATE:16/4/26

PATIENTNAME-P.SUGUNAMMA

AGE/SEX-50/F

OPNO-2115300

TREATMENT DONE- OBTURATOR IRT MAXILLA



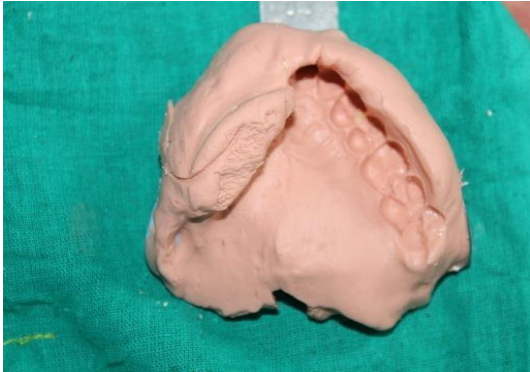

PRELIMINARY IMPRESSIONS



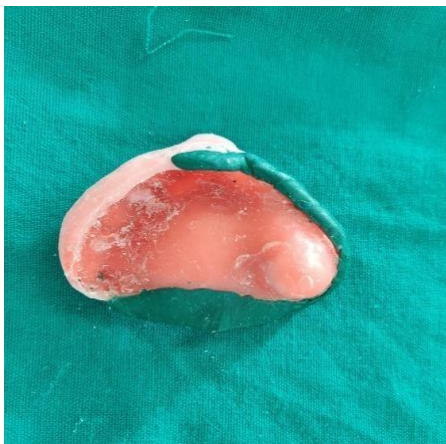

BORDER MOULDING

FINAL INSERTION OF THE OBTURATOR



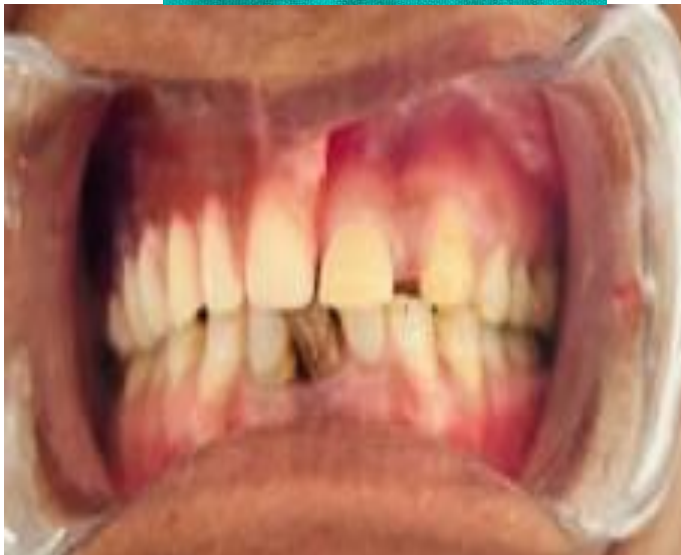

DATE:17/4/26

NAME: NASEEMA

Op No :2171105

AGE/SEX: 65/F

TREATMENT: OBTURATOR



**SECONDARY IMPRESSION OF
MAXILLA**



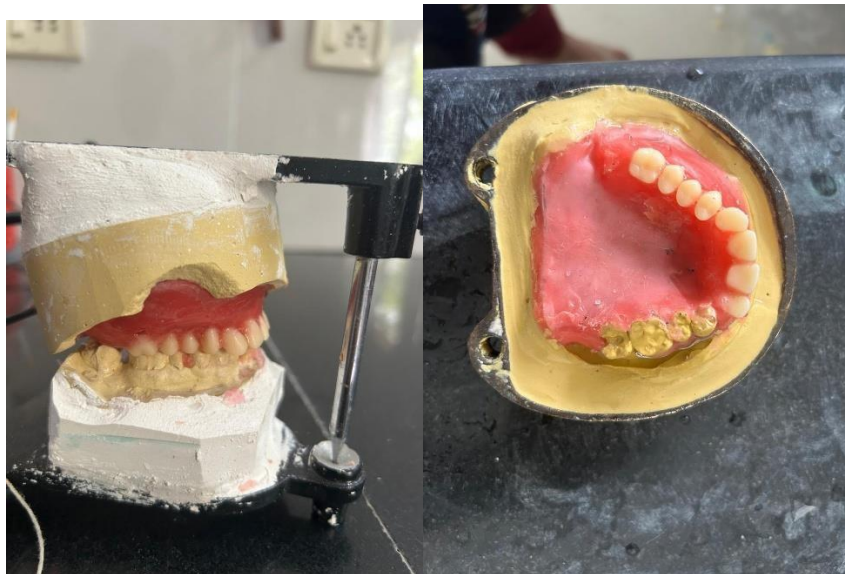

MOUNTING AND WAXUP

DATE:23/4/26

NAME: M. Krishna

OPNO:

AGE/SEX :35/M

TREATMENT: IMPLANT PLACEMENT I.R.T 36



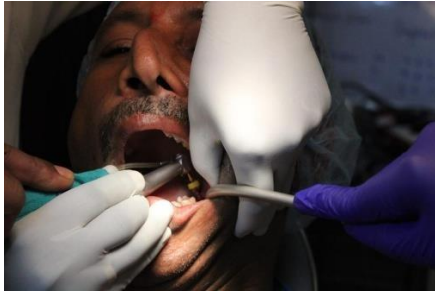

DRILL OF IMPLANT I.R.T 36



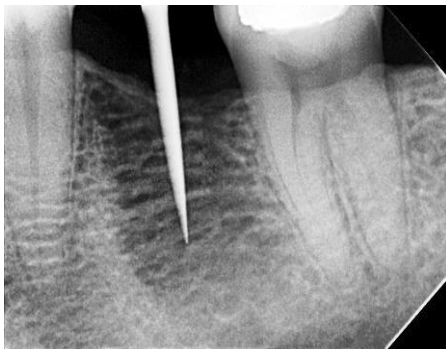

CHECKING THE PILOT DRILL



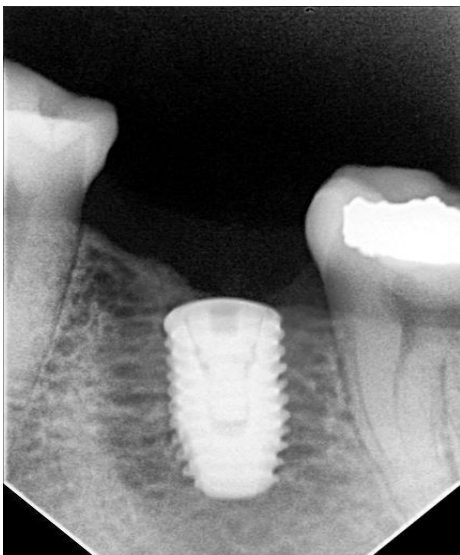

IMPLANT PLACED I.R.T 36

DATE:26/4/26

PATIENTNAME: NAGALAXMI

AGE/SEX:52Y/F

OP NO: 2198765

TREATMENT:CPD WITH ATTACHMENTS



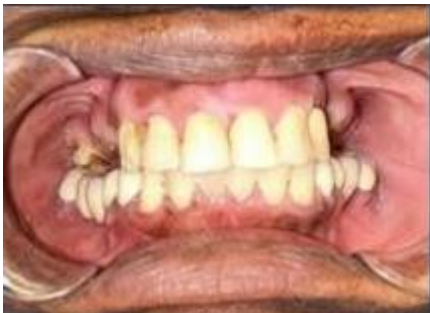

PRE OPERATIVE VIEW OF THE
PATIENT



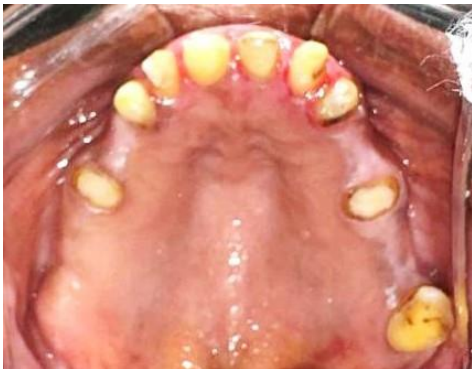

TEETH PREPARATION FOR
CROWS IRT 15,25



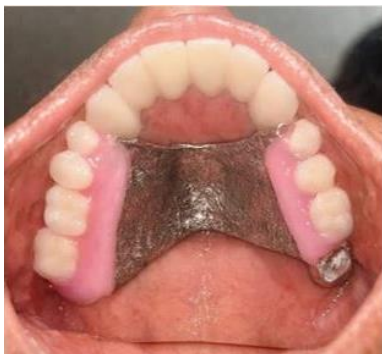

FINAL INSERTION OF CPD

DATE:29/4/26

PATIENTNAME:Satyanarayana

OPNO: 2182690

AGE/ SEX:68 Years/ MALE

TREATMENT: Balanced occlusion



TRACING FOR BALANCED OCCLUSION



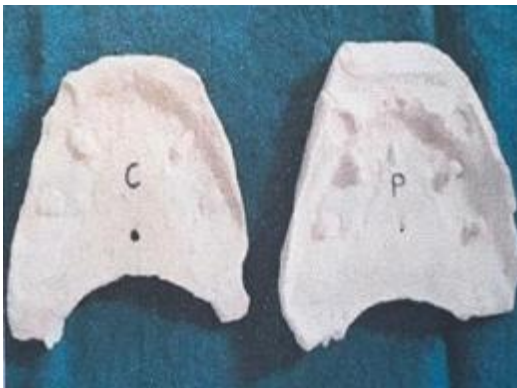

IMPRESSION PLASTER CASTS

DATE: 29/4/26

AGE/SEX:56/M

NAME:K.VENKAT

OPNO. : 2183330

TREATMENTPLAN: MAXILLARY OBTURATOR I.R.T15,14,13,12,11,21,22,23,24,25,26,27.



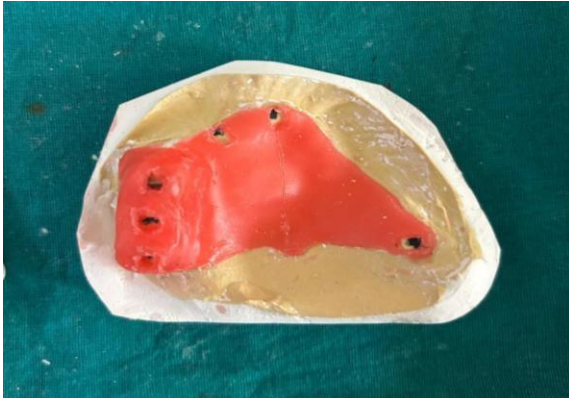

SPACER FOR MAXILLARY OBTURATOR



SECONDARY IMPRESSION



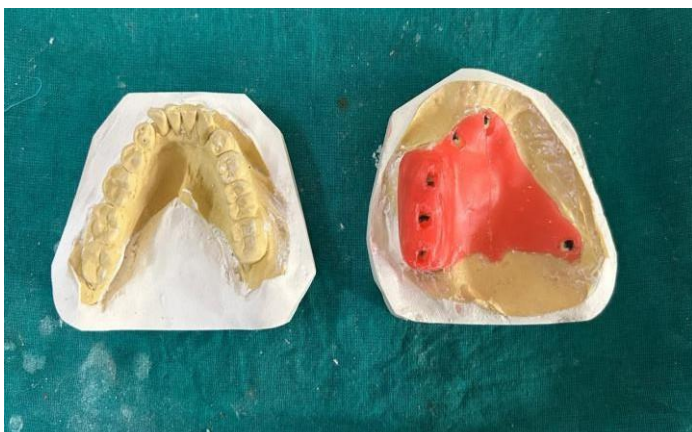

OPPOSING MANDIBULAR CAST

MAY, 2026

AGE/SEX:30/M

DATE:25/5/26

PATIENT NAME: K.Vidyasagar

OP No: 2178117

Implant i.r.t., 47

PILOT DRILL FOR IMPLANT PLACEMENT I.R.T 47



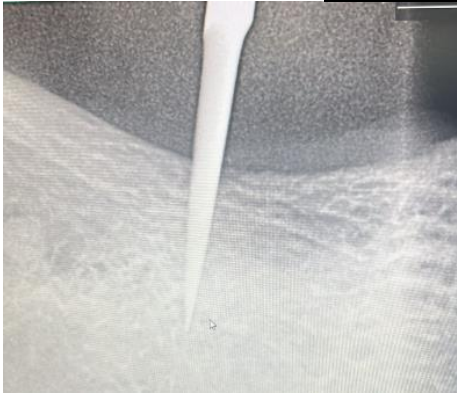

IMPLANT FIXTURE PLACEMENT I.R.T 47



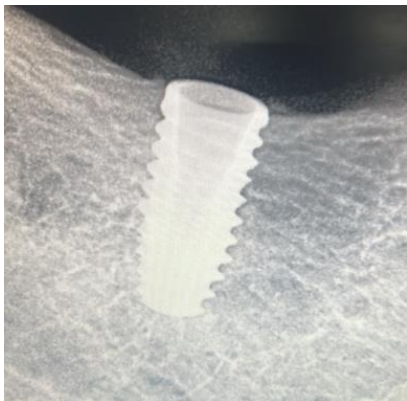

JUNE, 2026

DATE:5/6/26

AGE/SEX:42/F

PATIENT NAME: T.Padmavathi

OP No: 2205848

Implant i.r.t., 36, 37

PILOT DRILL FOR IMPLANT PLACEMENT I.R.T 37



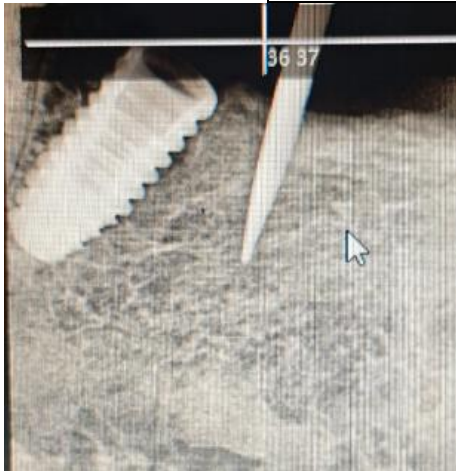

IMPLANT PLACEMENT I.R.T 36,37



DATE:9/6/26

PATIENT NAME: P.Laxmi

AGE/SEX:33/F

OP No: 2197566

TREATMENT PLAN:Implant i.r.t., 37

COVERSCREW PLACEMENT I.R.T 37



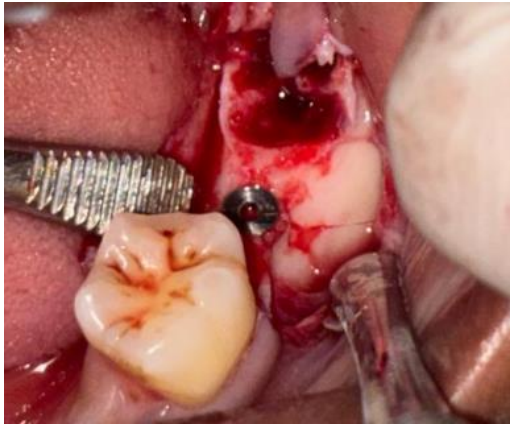

RADIOGRAPHIC VIEW OF IMPLANT PLACEMENT I.R.T 37



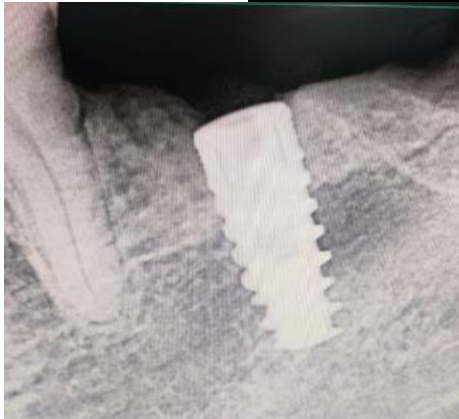

DATE:17/6/26
PATIENT NAME: Ch.Laxmi
OP No: 2208819
Implants i.r.t., 45, 47

AGE/SEX:38/F

PILOT DRILL FOR IMPLANT PLACEMENT I.R.T 45,47



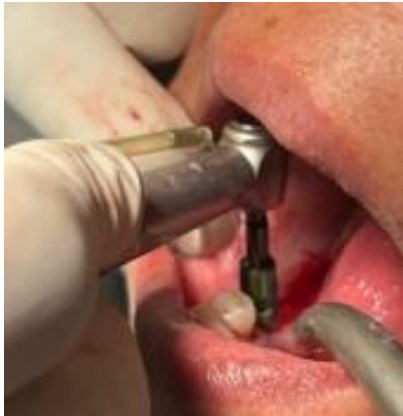

IMPLANT PLACEMENT I.R.T 45,47



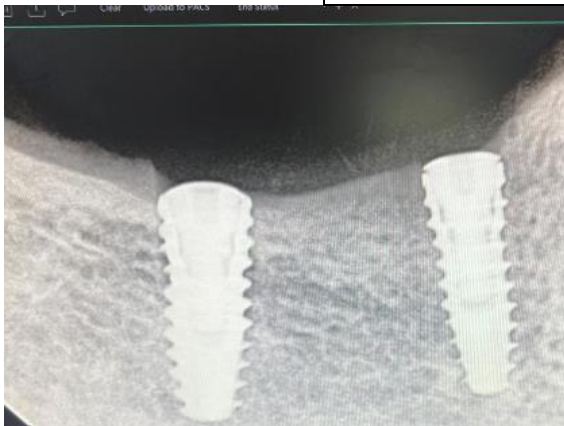

DATE:20/6/26

PATIENT NAME: M.Saraswathi

AGE/SEX:60/F

OP No: 2178914

Balanced occlusion

TRACER ATTACHMENT



TRACING

DATE:24/6/26
PATIENT NAME: Durgarani
OP No: 2211732
Flexible rpd i.r.t., 15,16,17

AGE/SEX:54/F

FINAL FLEXIBLE PROSTHESIS I.R.T 15,16,17



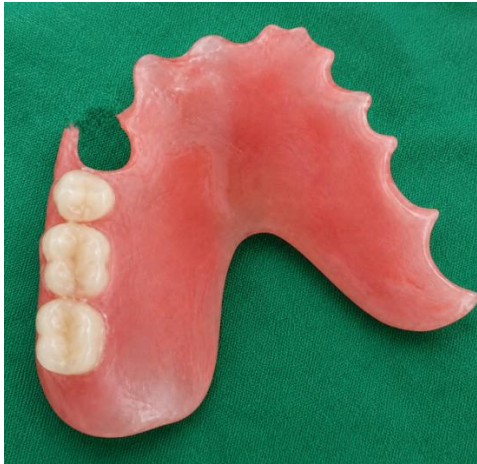

DATE:25/6/26

PATIENT NAME: R.Karunakar

OP No: 2210683

Implants i.r.t., 26, 27

AGE/SEX:47/M



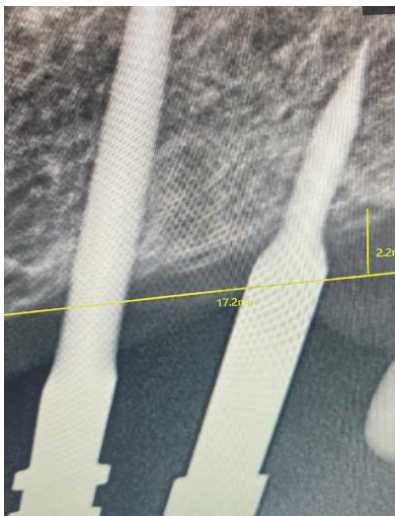

**PILOT DRILLS FOR IMPLANTS
PLACEMENT I.R.T 26,27**



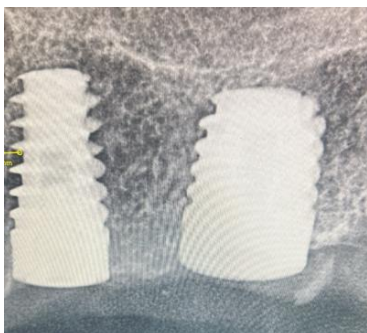

**IMPLANT PLACEMENT I.R.T
26,27**

DATE:30/6/26

PATIENT NAME: Mohan rao

OP No: 2278914

Balanced occlusion

AGE/SEX:63/M

CENTRIC AND PROTRUSIVE CHECK RECORDS



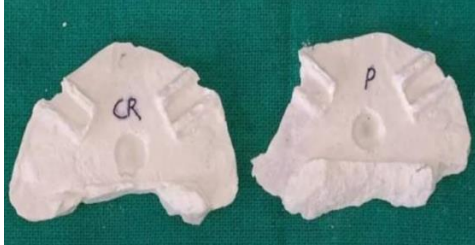

DENTURE INSERTION



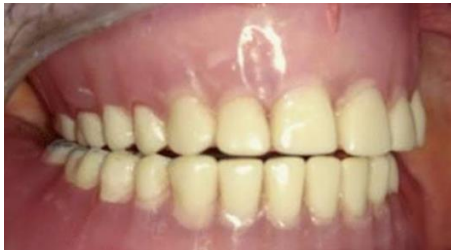

JULY, 2026

DATE:8/7/26

PATIENT NAME: P.Narasimharao

AGE/SEX:40/M

OP No: 2214819

Implants i.r.t., 36, 37

IMPLAMENT PLACEMENT I.R.T 36,37



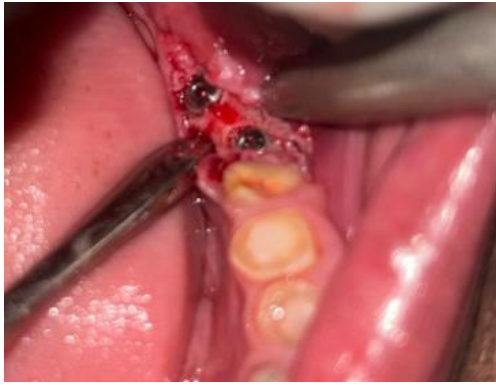

IMPLANT PLACEMENT I.R.T 36,37



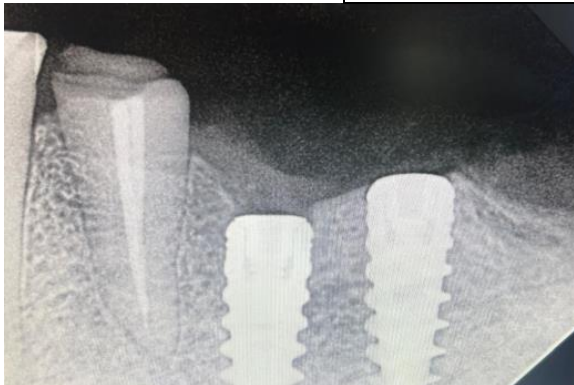

DATE:9/7/26

PATIENT NAME: D.Ram babu

OP No: 2214819

BALANCED OCCLUSION

AGE/SEX:

TRACING



TEETH ARRANGEMENT DONE



DATE:10/7/26

PATIENT NAME: T.Srilatha

AGE/SEX:70/F

OP No: 2161404

Implants i.r.t, 13, 16, 23, 26, 33, 34, 43, 44, 46

**RADIOGRAPHIC VIEW OF IMPLANTS PLACEMENT I.R.T
13,16,23,26,33,34,43,44,46**



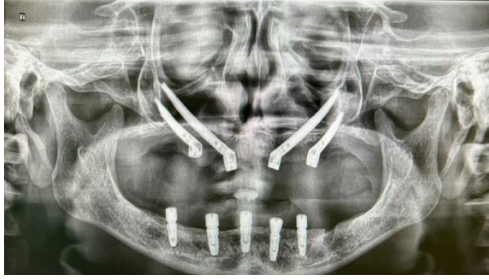

GINGIVAL FORMER PLACEMENT I.R.T 33,34,43,44,46



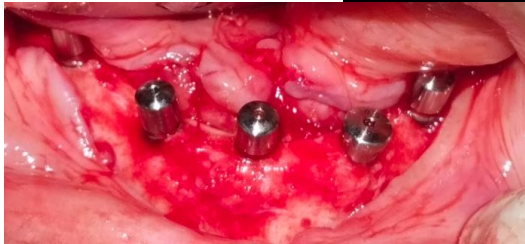

DATE:11/7/26

PATIENT NAME: A.Ramadevi

AGE/SEX:70/F

OP No: 2222471

Balanced occlusion



TRACING

DATE:13/7/26

PATIENT NAME: Ranga reddy
OP No: 2221429
Implant i.r.t., 46

AGE/SEX:38/M

IMPLANT PLACEMENT I.R.T 46



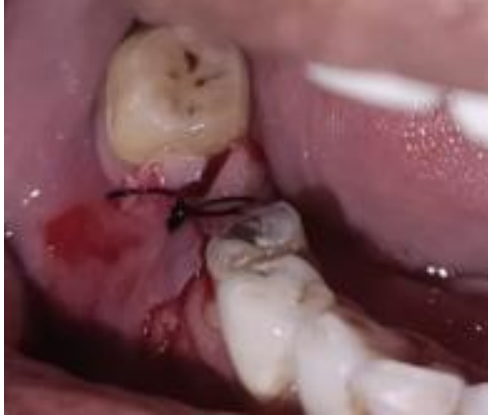

IMPLANT PLACEMENT I.R.T 46



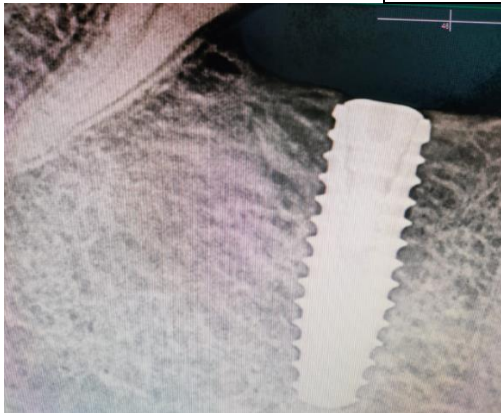

DATE:15/7/26

PATIENT NAME: Narsamma

AGE/SEX:66/F

OP No: 2158387

Balanced occlusion



CHECK RECORDS



TRACING

DATE:16/7/26
PATIENT NAME: V.Laksmi
OP No: 2187565
Implant i.r.t., 17

AGE/SEX:45/F



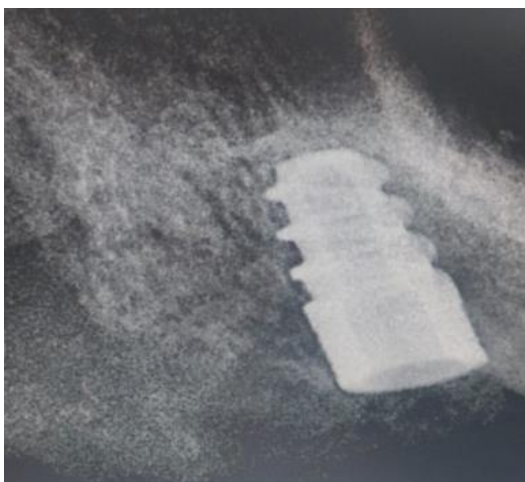

IMPLANT PLACEMENT I.R.T 17

DATE:17/7/26

PATIENT NAME: A.Kumari

AGE/SEX:35/F

OP No: 2285076

TMJ Splint



BITE RECORD TAKEN



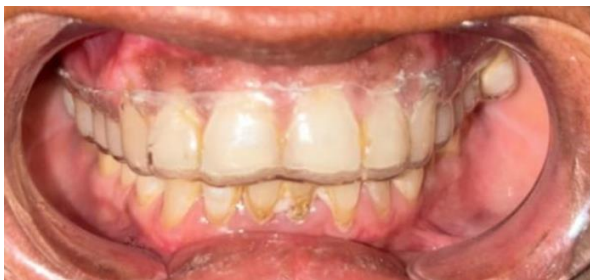

SPLINT FABRICATION

DATE:18/7/26

PATIENT NAME: V.Bharathi

AGE/SEX:48/F

OP No: 2212568

Cusil denture



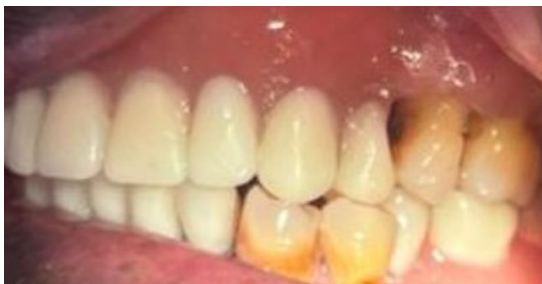

DENTURE INSERTION CHECKING



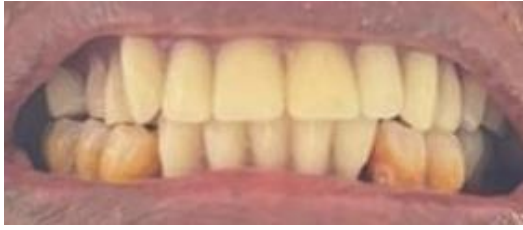

FINAL INSERTION

DATE:21/7/26

PATIENT NAME: Shashi reddy

AGE/SEX :70/F

OP No: 2192301

Balanced occlusion



TRACING DONE



CHECK RECORDS

DATE:22/7/26

PATIENT NAME: T.Satyam

OP No: 2212510

Balanced occlusion

AGE/SEX:65/M



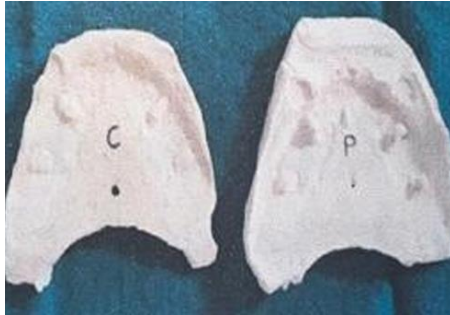

CHECK RECORDS



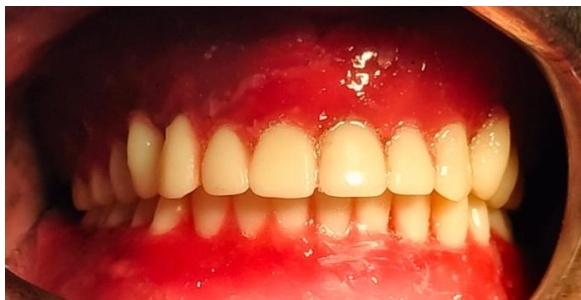

INSERTION DONE

DATE:23/7/26

PATIENT NAME: Narasimha rao

OP No: 2197585

Balanced occlusion

AGE/SEX:70/M



TRACING



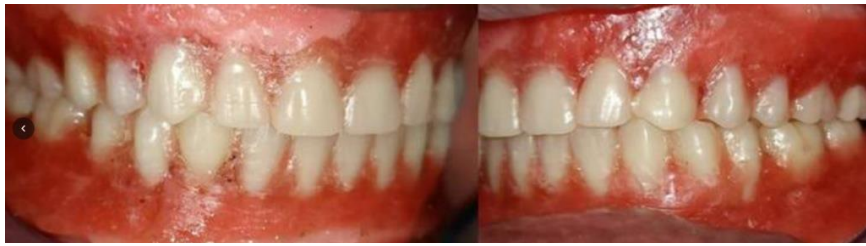

INSERTION

DATE:24/7/26

PATIENT NAME: P.Ramachandru

AGE/SEX:35/M

OP No: 2291463

Implant i.r.t., 14,16



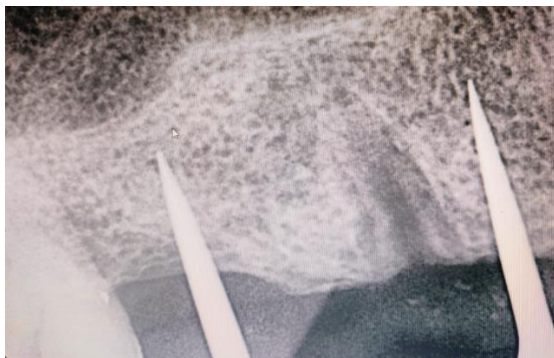

PILOT DRIT I.R.T 14,16



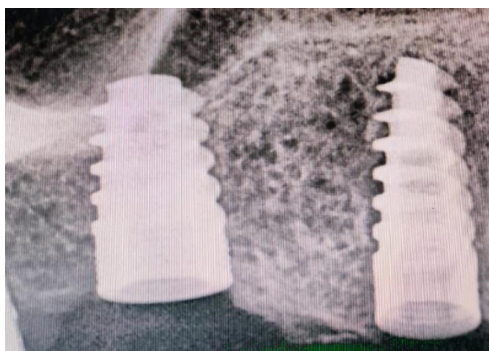

IMPLANT PLACEMENT I.R.T 14,16

DATE:27/7/26

PATIENT NAME: M.Suresh

OP No: 2165851

Immediate implant i.r.t., 32, 42

AGE/SEX:26/M



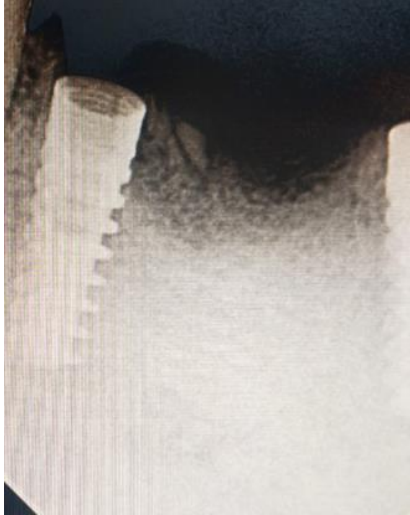

IMPLANT PLACEMENT I.R.T 42



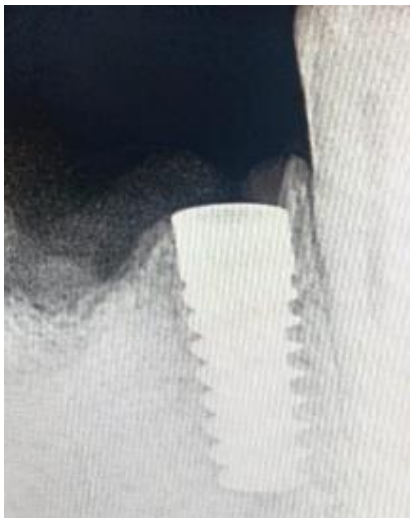

IMPLANT PLACEMENT I.R.T 42